

UNITED STATES OF AMERICA



FOUNDED 1836

WASHINGTON, D.C.

B19574

ANATOME TOPOGRAPHICA

SECTIONIBUS PER CORPUS HUMANUM CONGELATUM

TRIPLICI DIRECTIONE DUCTIS ILLUSTRATA.

AUCTORE

NICOLAO PIROGOFF,

PROFESSORE P. O. ACADEMIAE CAESAREAE MEDICO-CHIRURGICAE PETROPOLITANAE.

PARS III.

FASCICULI: 2. — 2 A. — 2 B.

CAVUM THORACIS.

Surgeon Genl's Office
LIBRARY.
Washington D.C.

PETROPOLI.

1852.

ANATOME TOROGRAPHICA

SECTIO IVUS PER CORPUS HUMANUM CONGELATUM

Mon. Med.

Q5

fP671a

1859

pars 2

Atlas

Съ разрѣшенія Конференціи Императорской Санктъ-Петербургской Медико-Хирургической Академіи сочиненіе Г-на Академика Пирогова, подъ заглавіемъ:
Anatome torographica, печатать дозволяется, съ тѣмъ, чтобы по отпечатаніи представлено было въ Конференцію узаконенное число экземпляровъ этого сочиненія.
С.-Петербургъ, Апрѣля 19 дня 1852 года.

Ученый Секретарь, Дѣйствительный Статскій Совѣтникъ и Кавалеръ *Петръ Дубовицкій*.

ВЪ СЕБѢ

ВЪ СЕБѢ

ВЪ СЕБѢ

ВЪ СЕБѢ

ВЪ СЕБѢ

ВЪ ТИПОГРАФІИ ЯКОВА ТРЕА.

1852

MLM

Fig. 1.



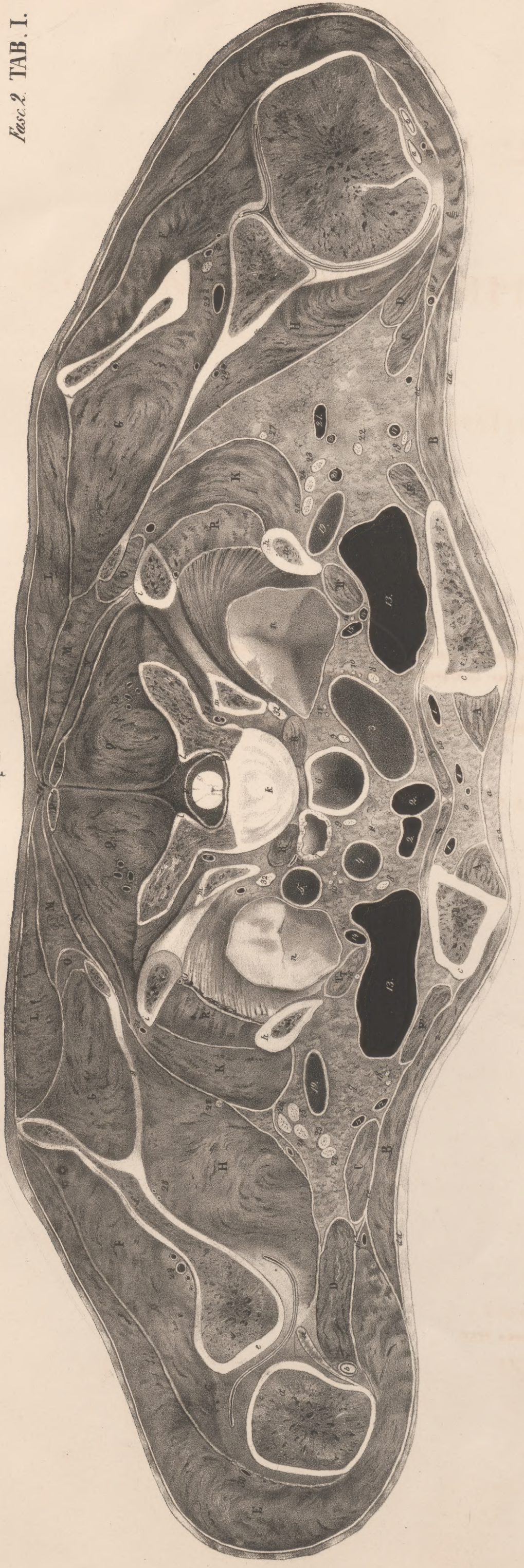

Fig. 2.



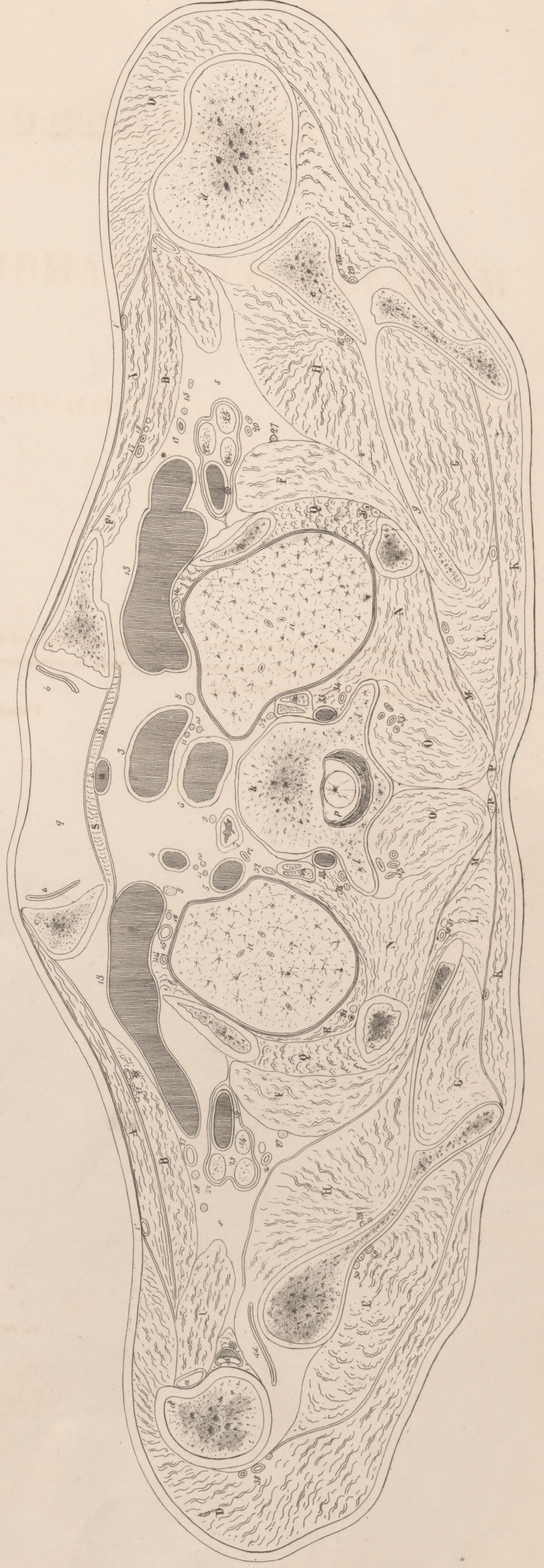

Meyer ad nat. del.

Imp. per Paul. Noll.

6. Hare in lap. del.

Fig. 1.



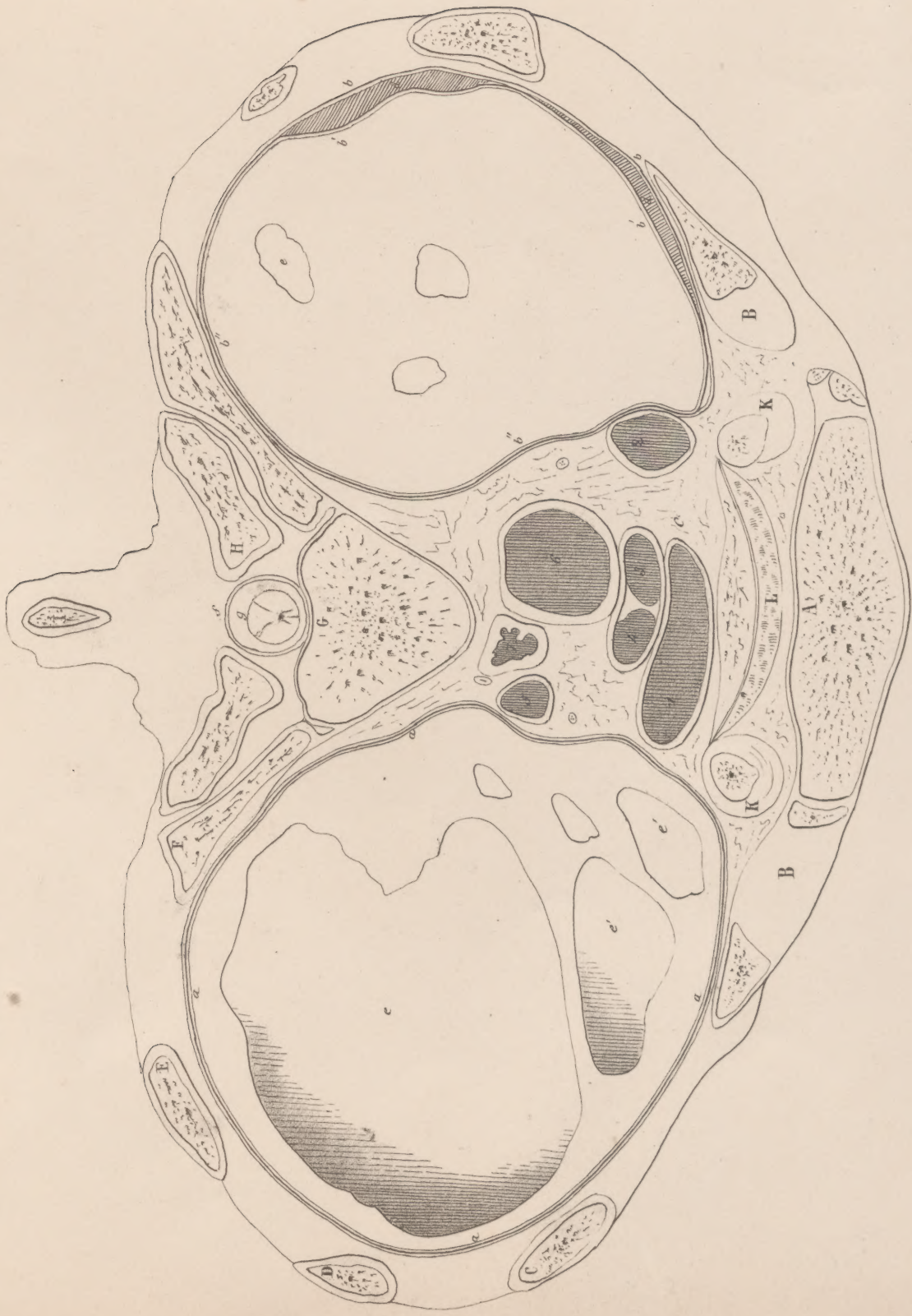

Fig. 3.



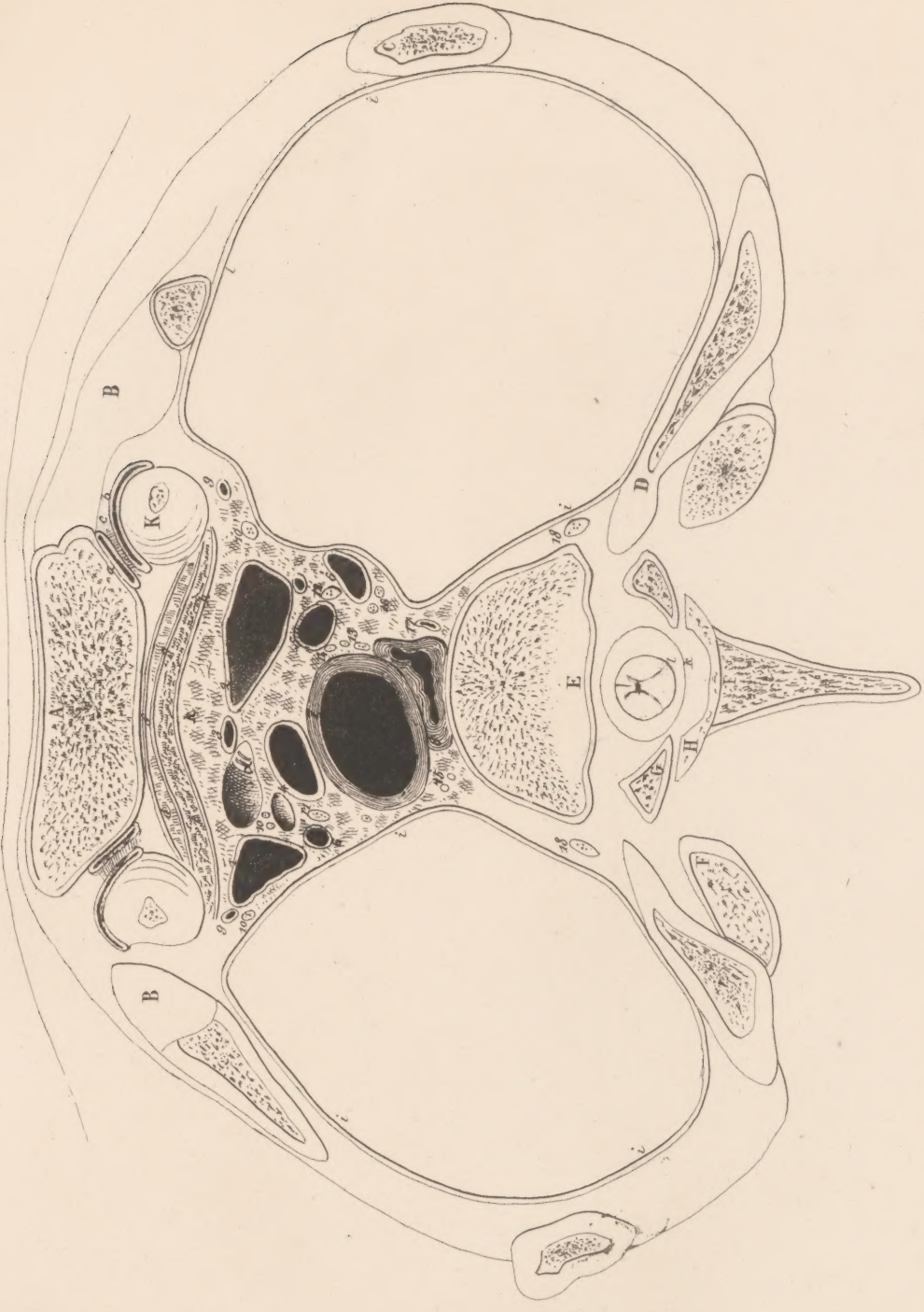

Fig. 2.



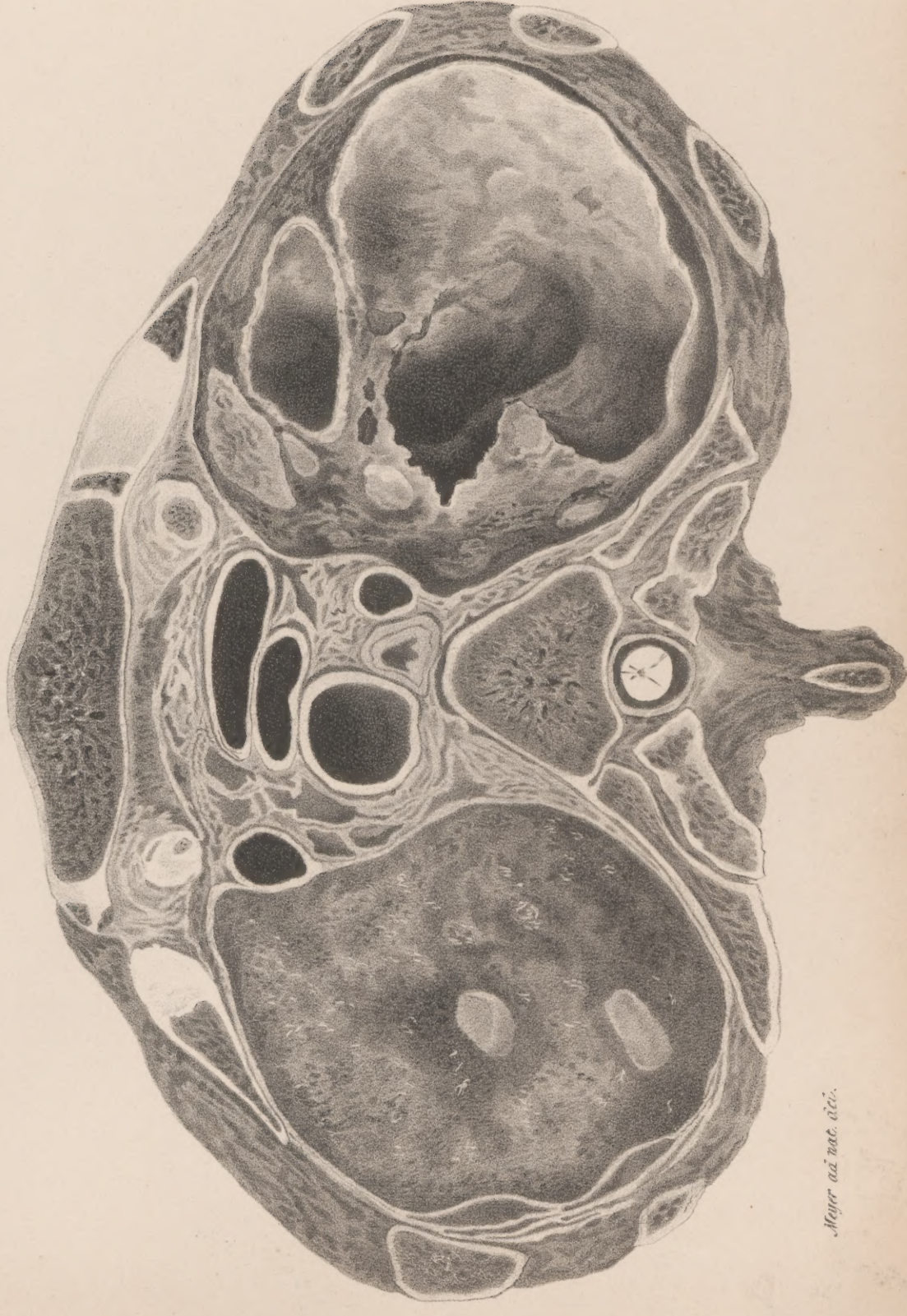

Fig. 4.



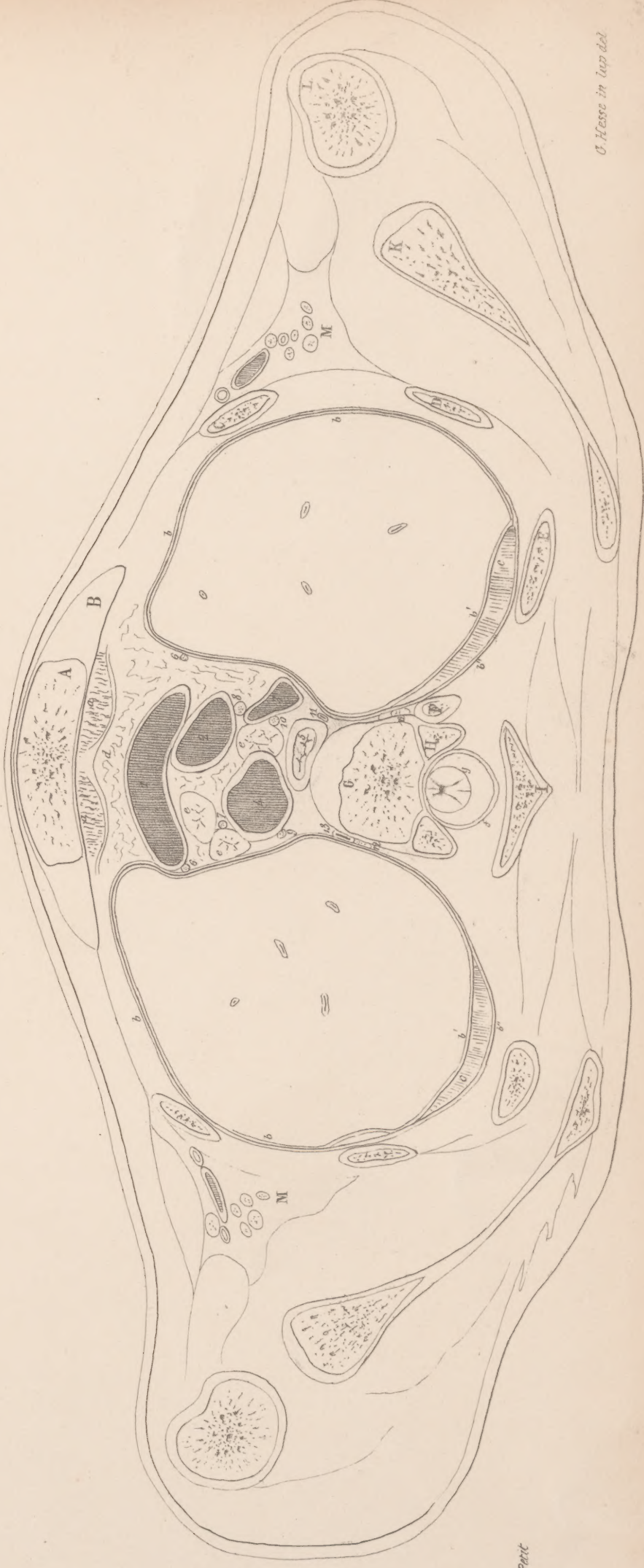

Imp. Pavi. Pavi

Major ad nat. aia.

G. Koc. in lap. del.

Fig. 1.

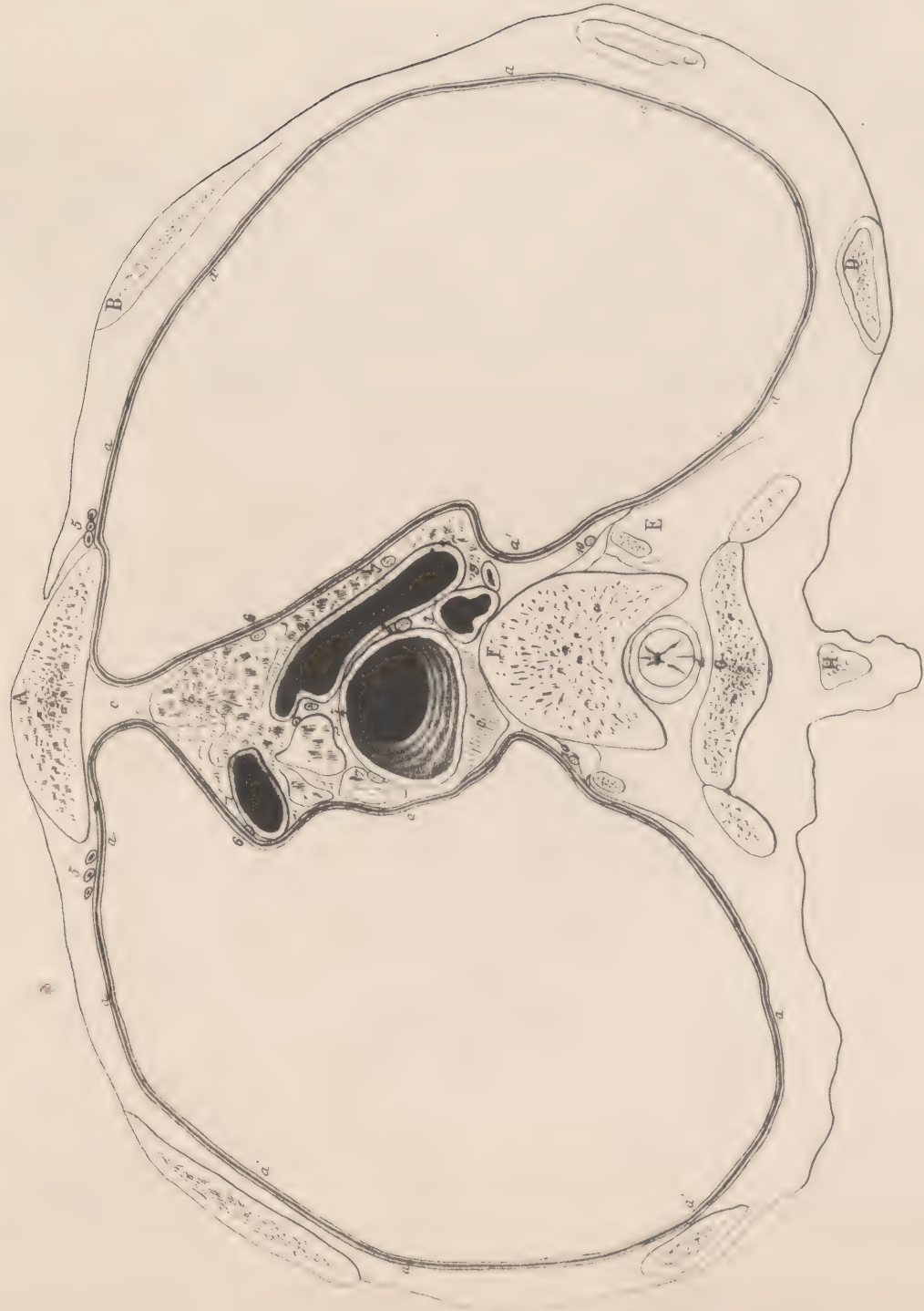

Fig. 3.



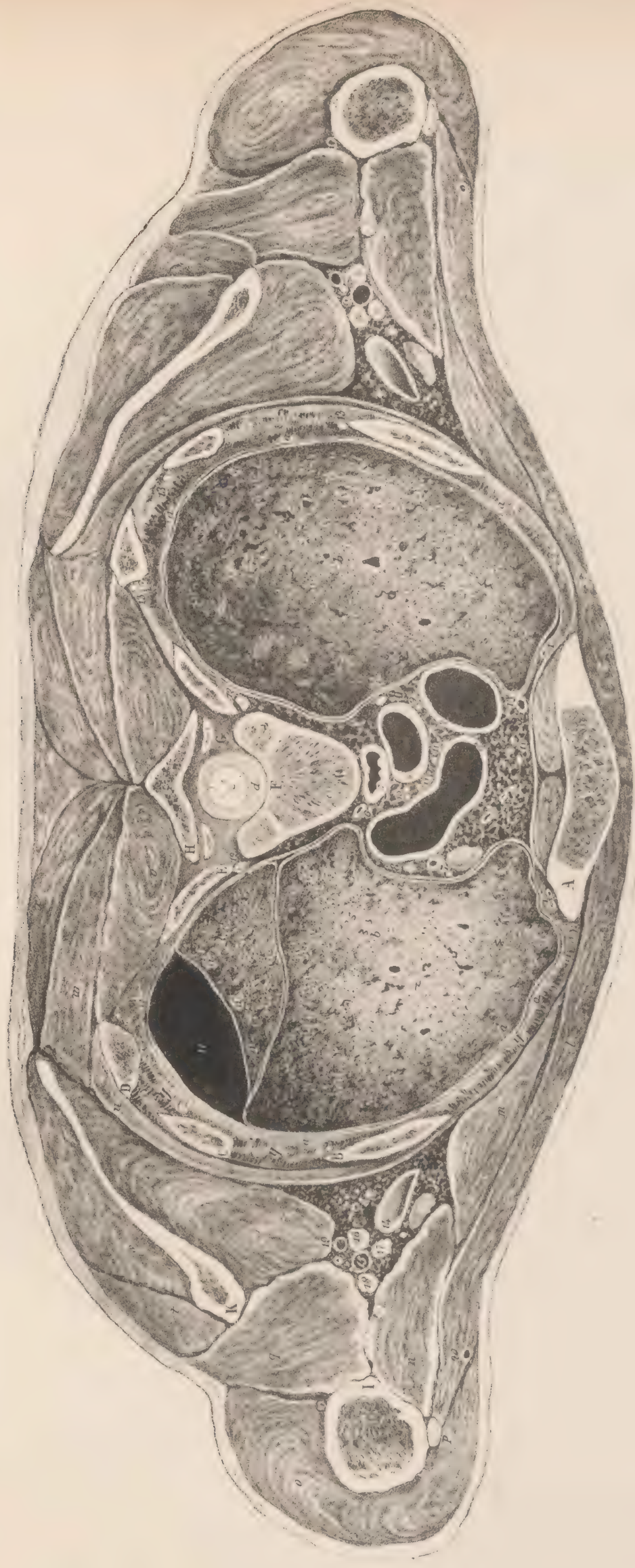

Page 2. TAB. 3.

Fig. 2.



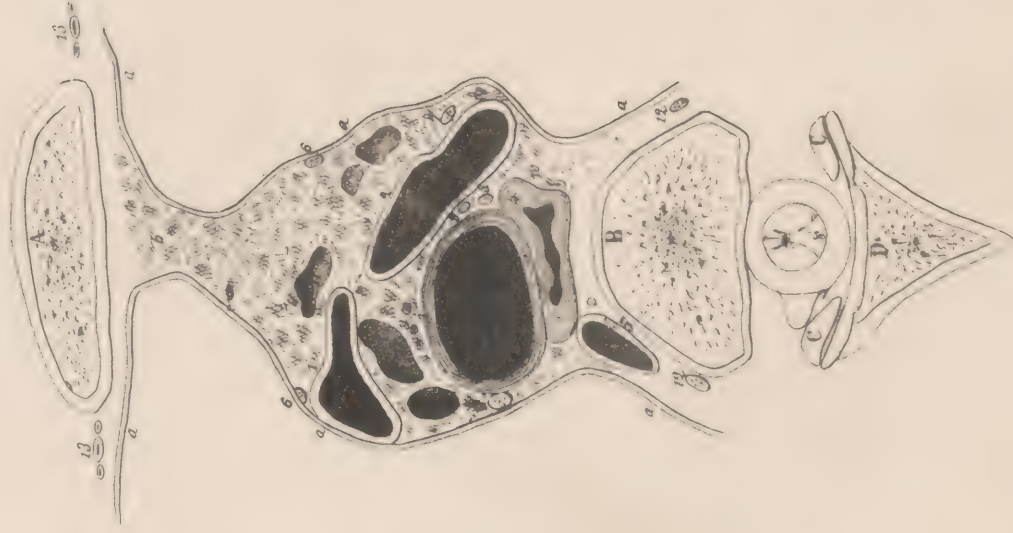

Fig. 4.



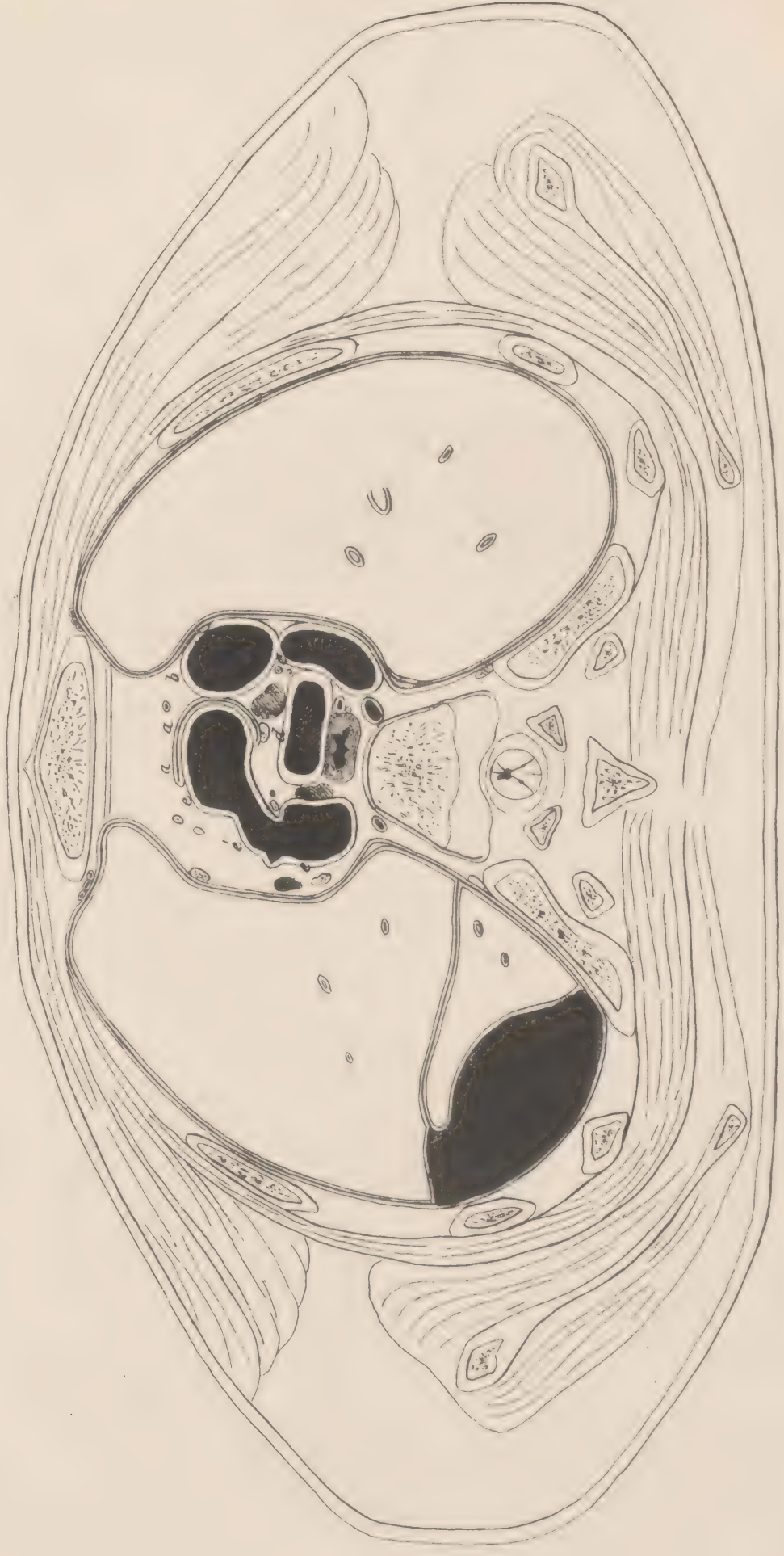

Fig. 4.

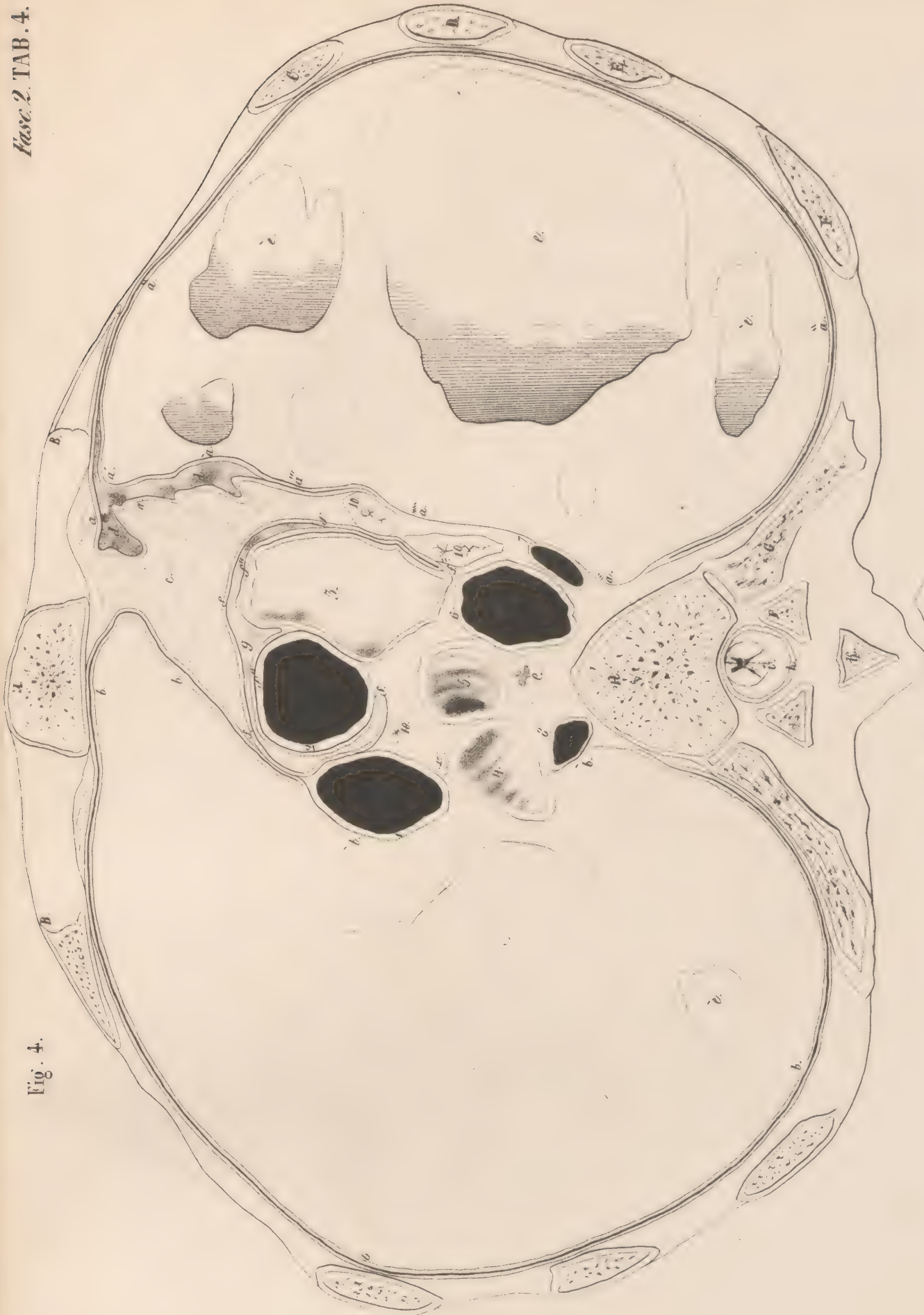

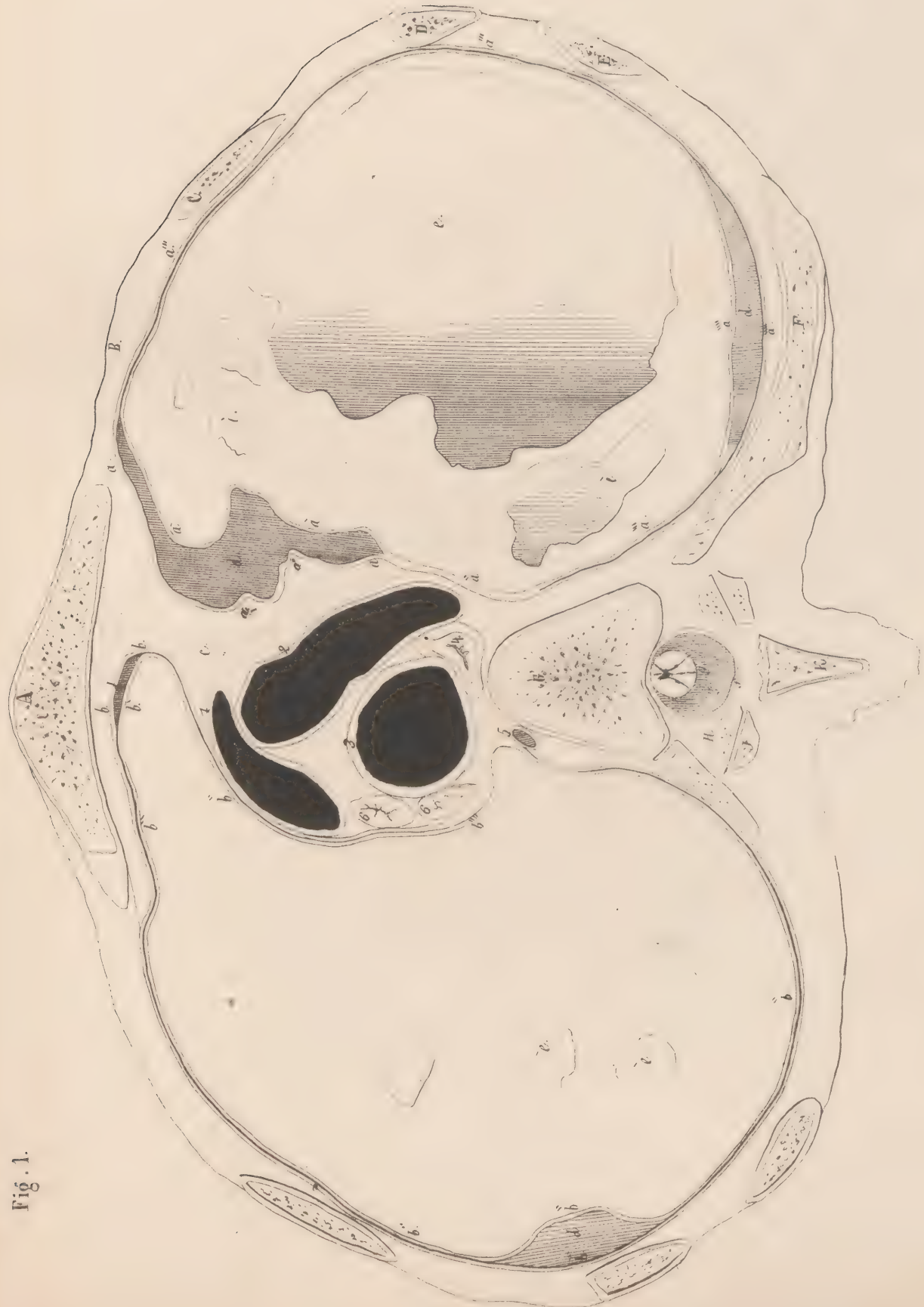

Fig. 1.

Fig. 5.



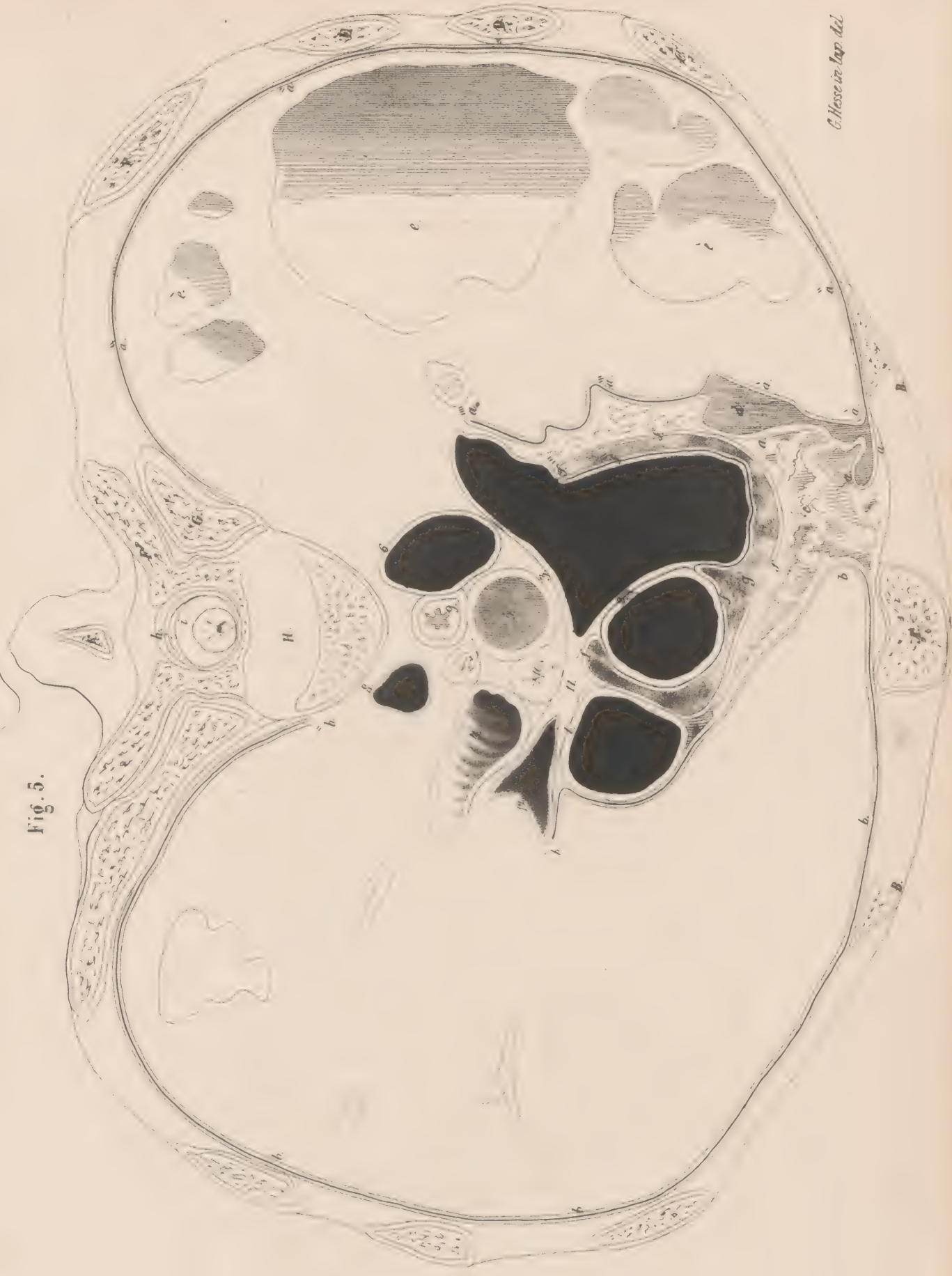

C. Hesse in lap. del.

Fig. 5.



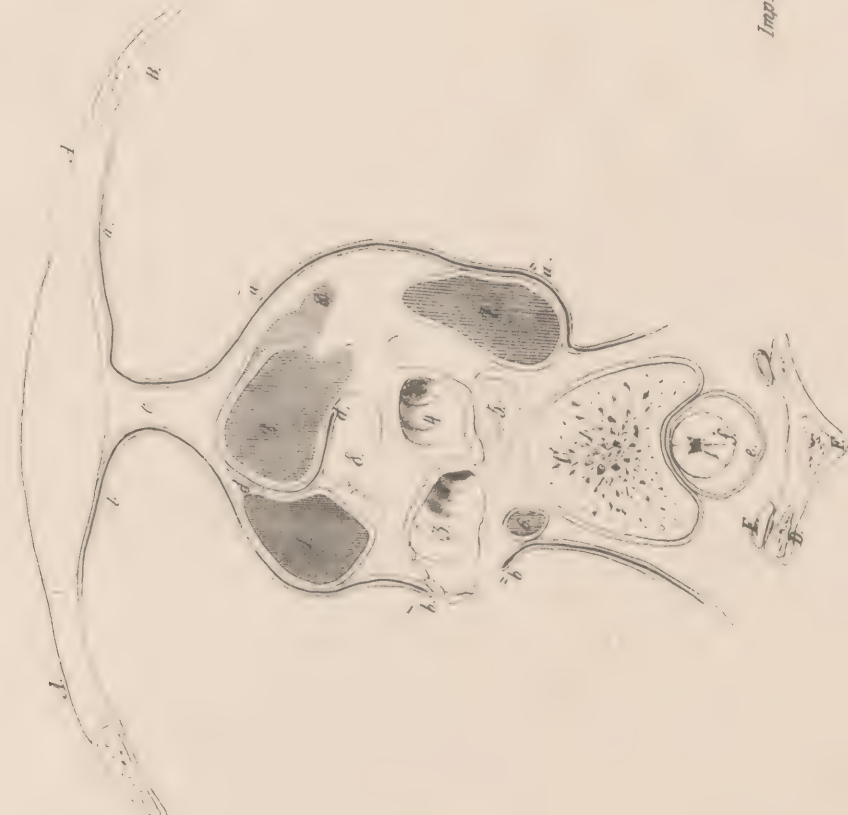

Imp. Paul. Pez.

Fig. 2.



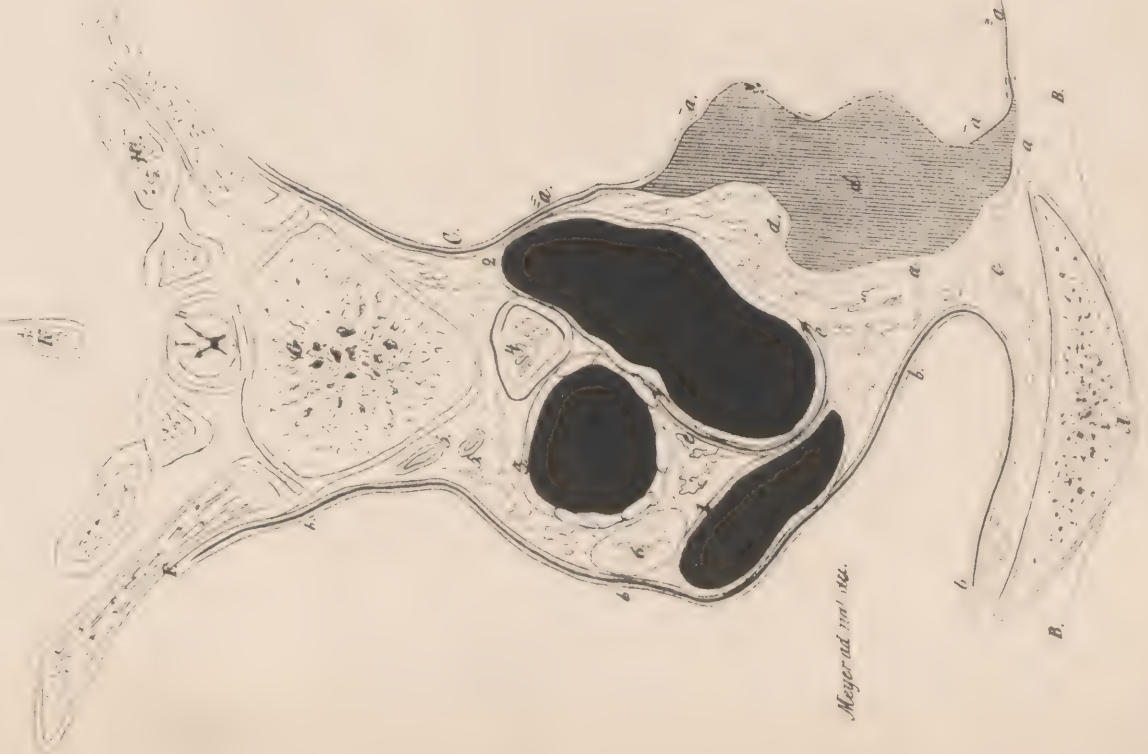

Meyer and von Ste.

Fig. 1.



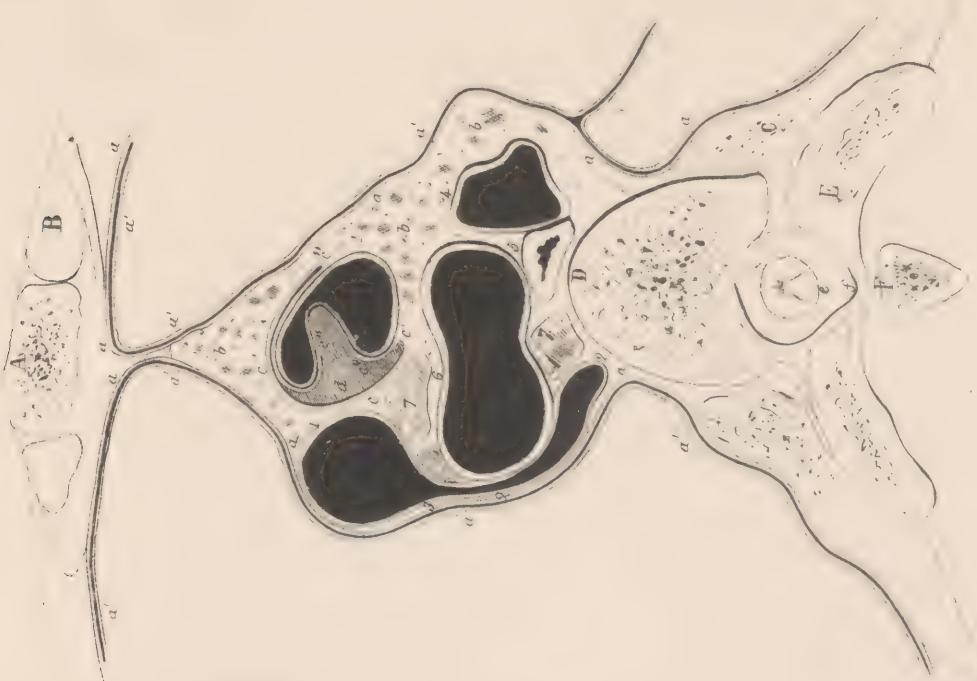

Fig. 2.

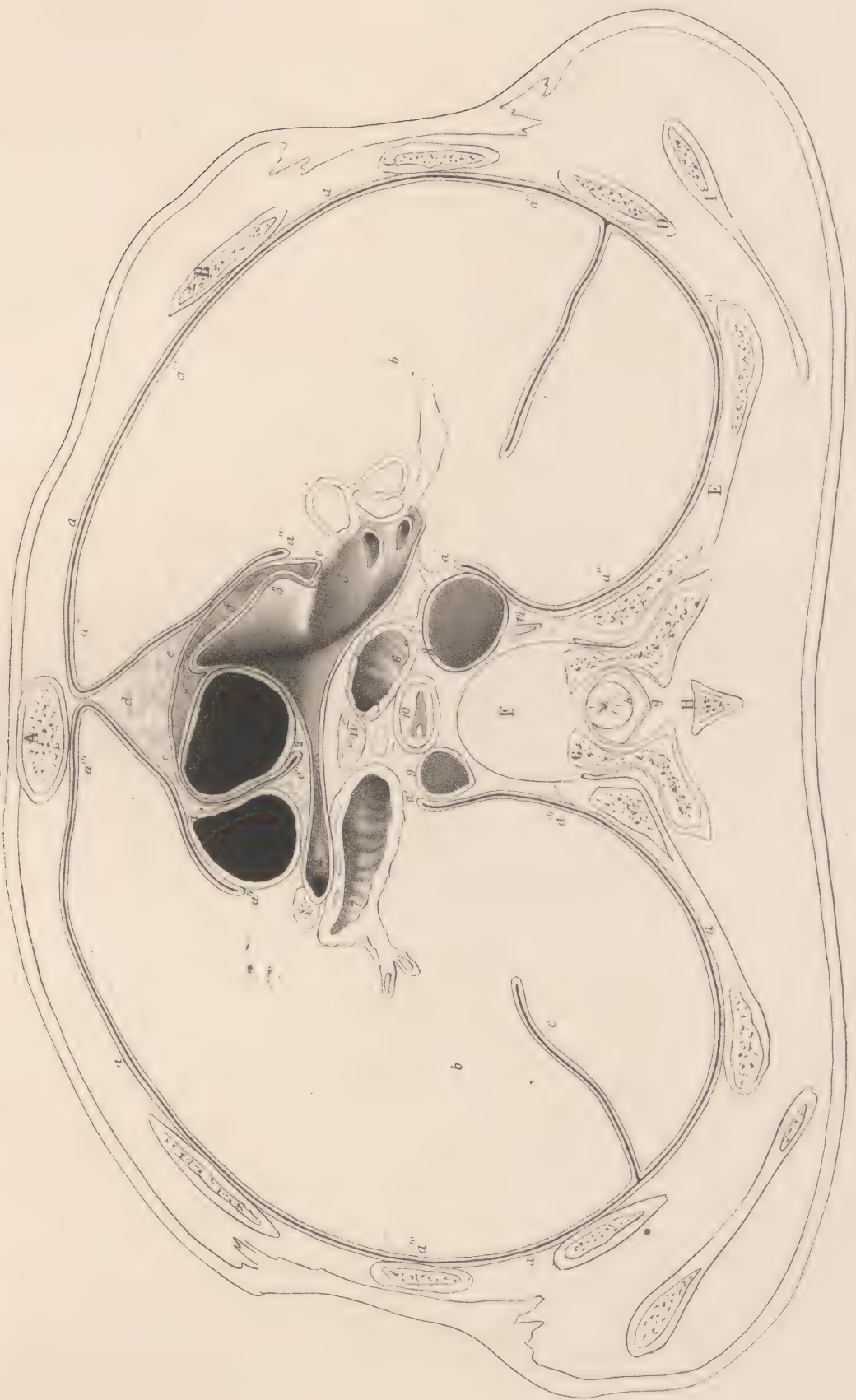

Fig. 4.

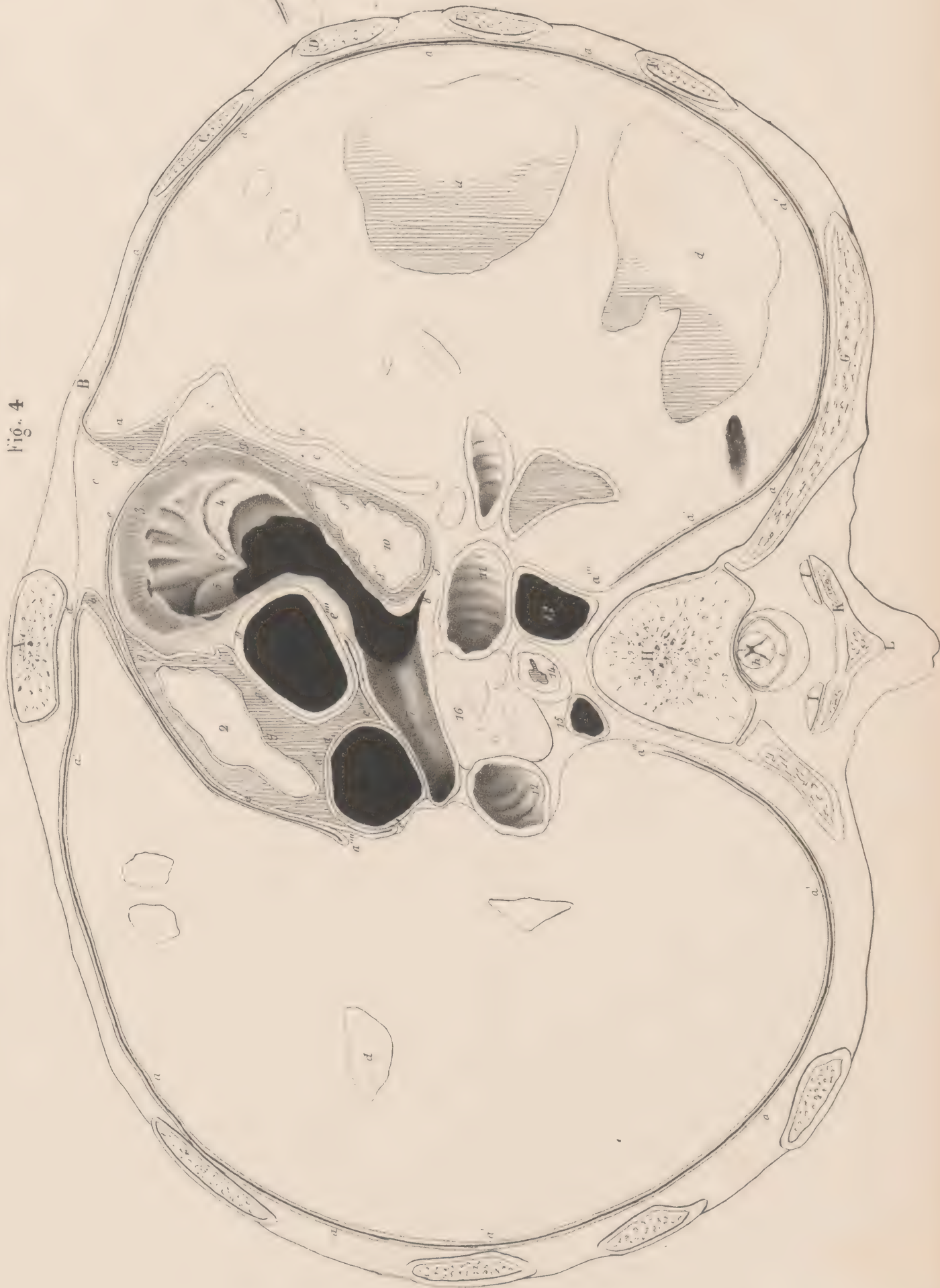

Fig. 3.



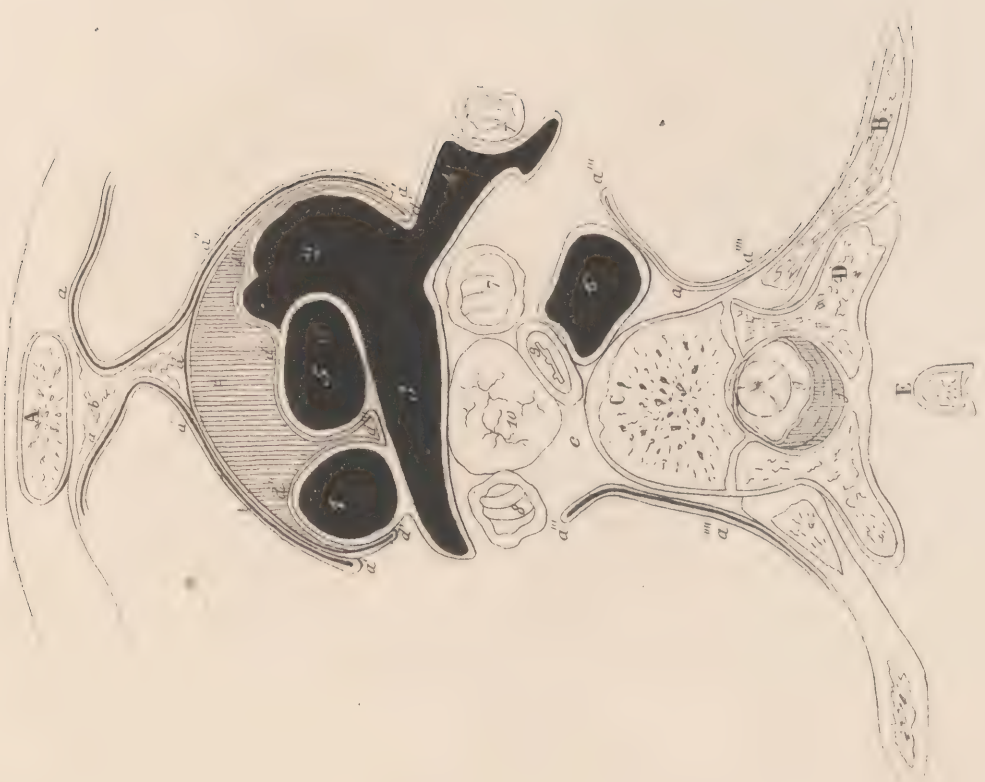

Fig. 5.



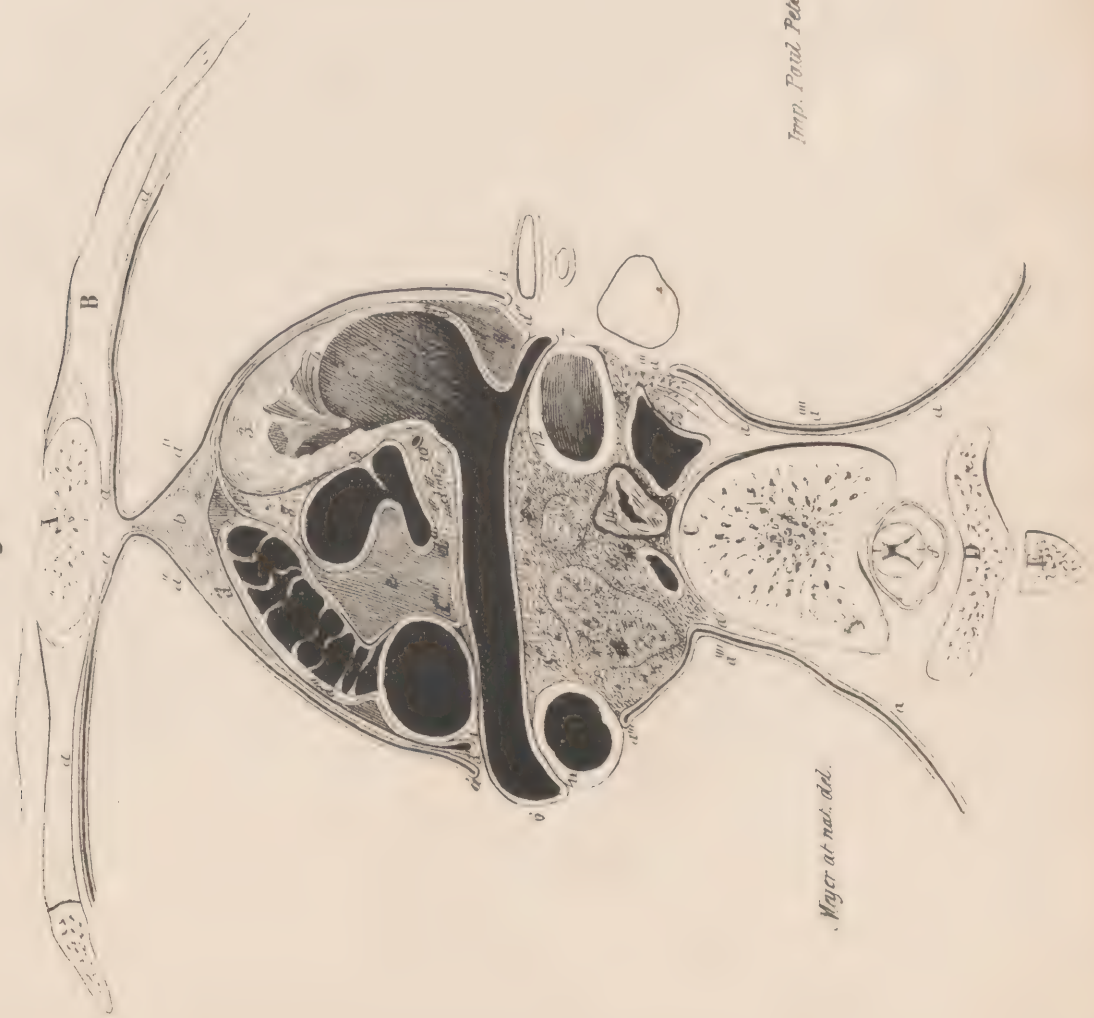

Mayer at nat. del.

Imp. Paul. Petit.

A. Hesse in Lapa del.

Fig. 1.

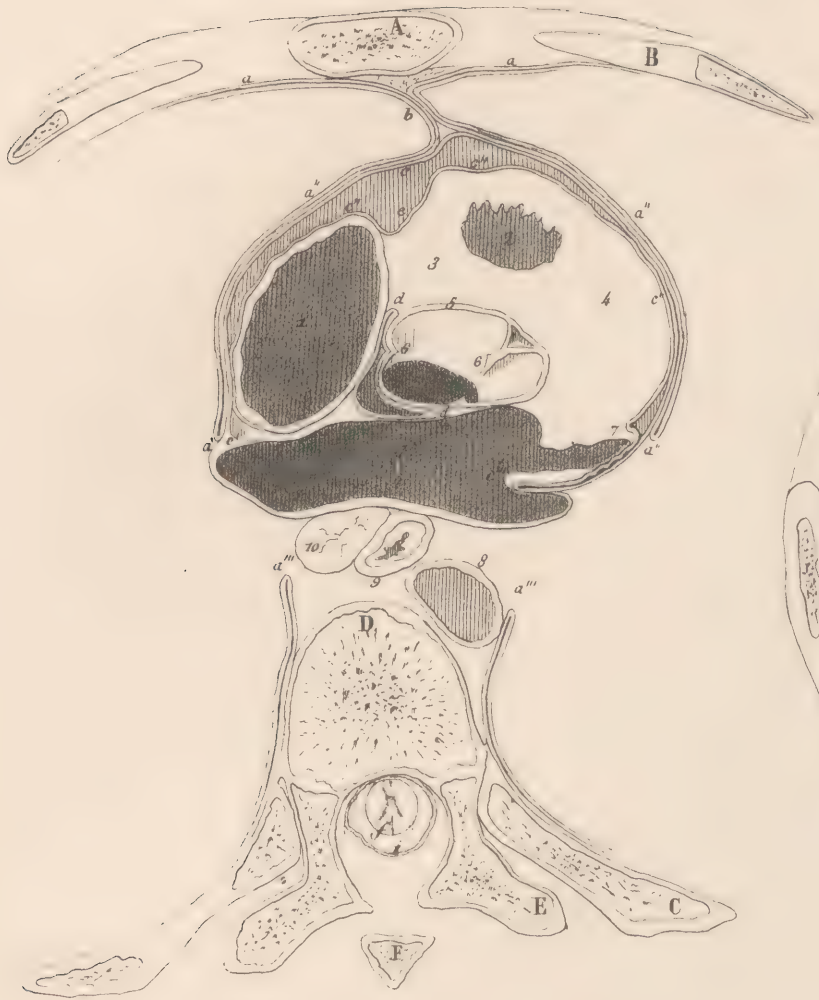

Fig. 2.



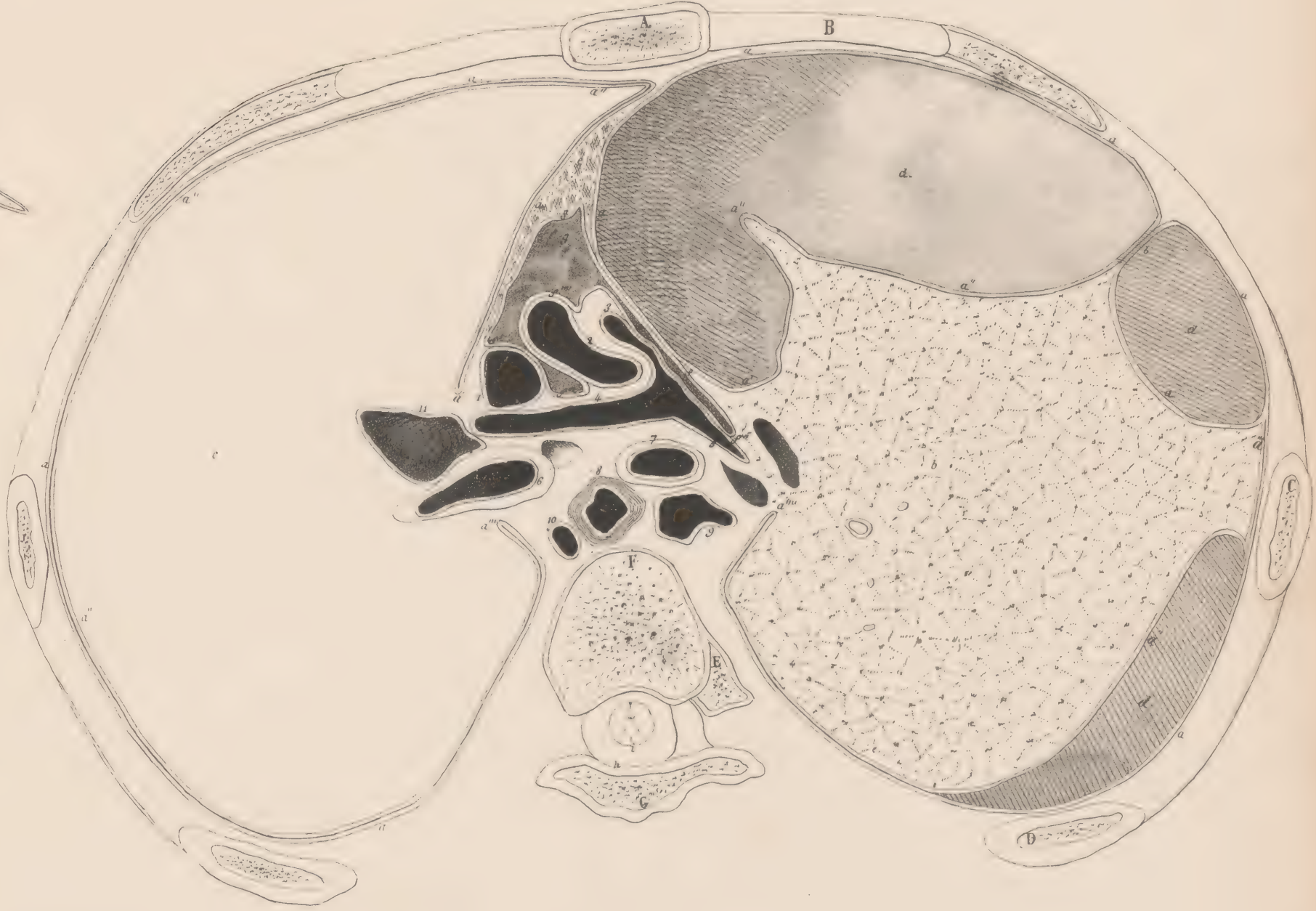

Fig. 3.



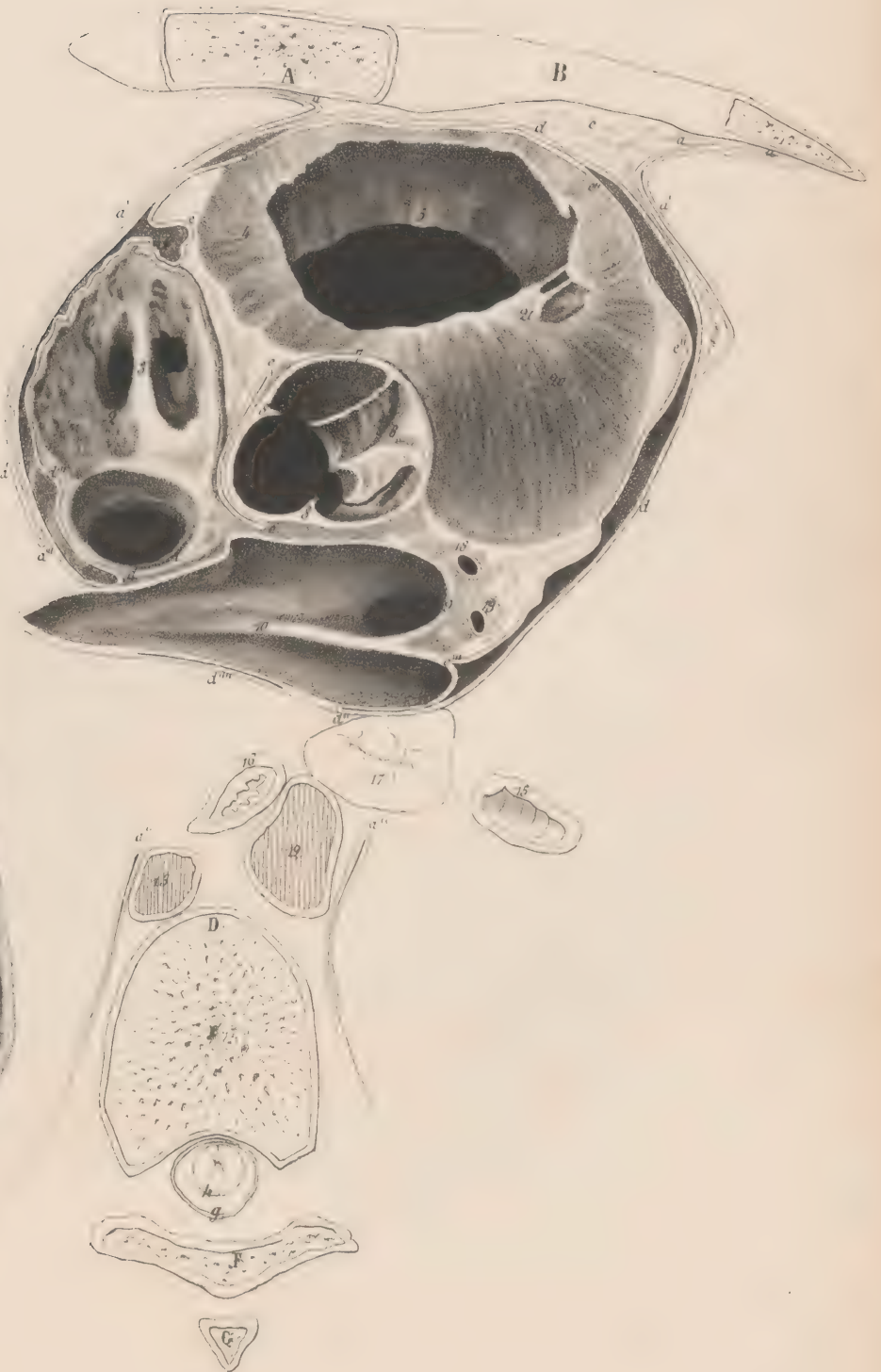

Fig. 4.





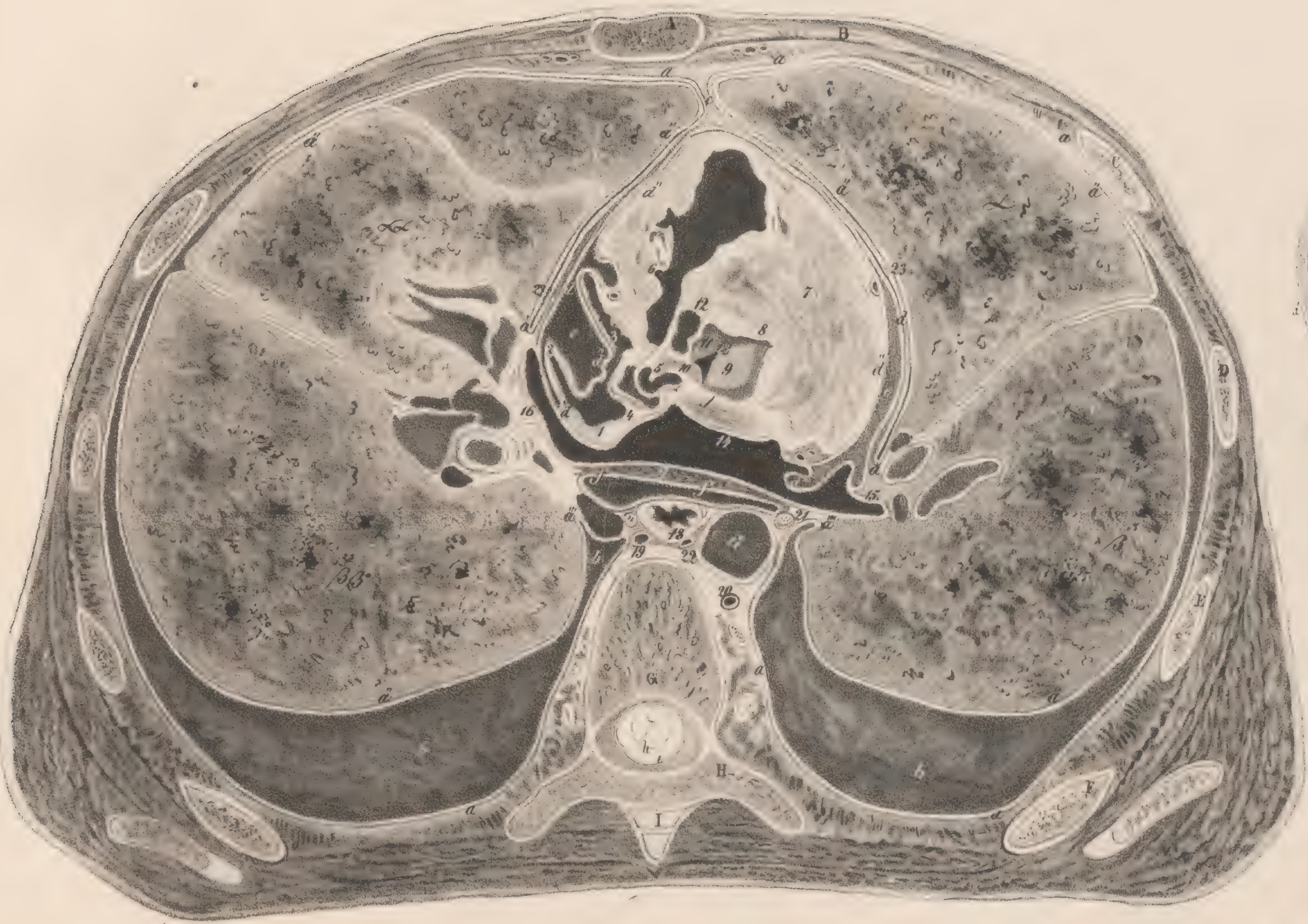

Fig. 2.



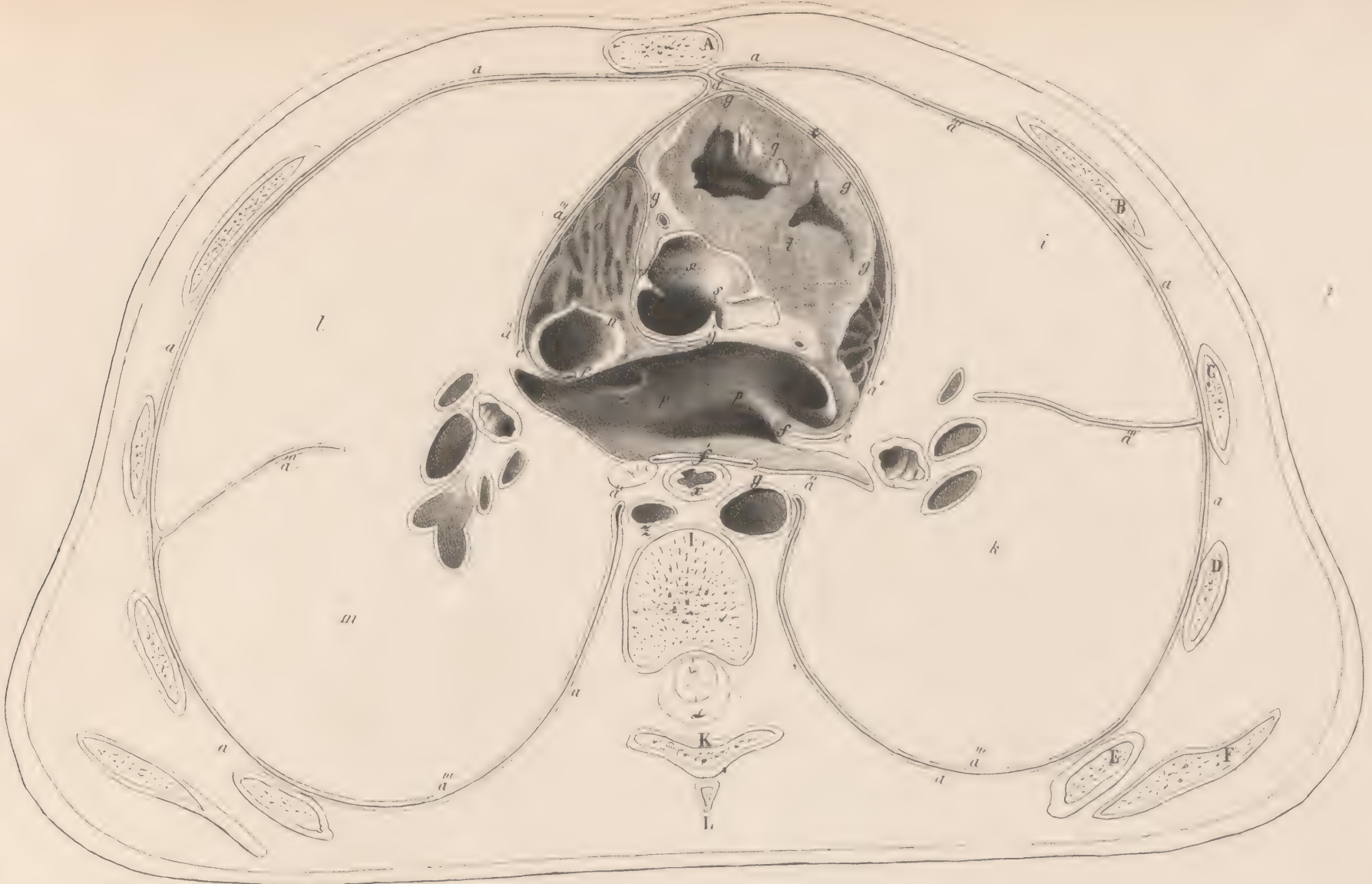

Fig. 5.



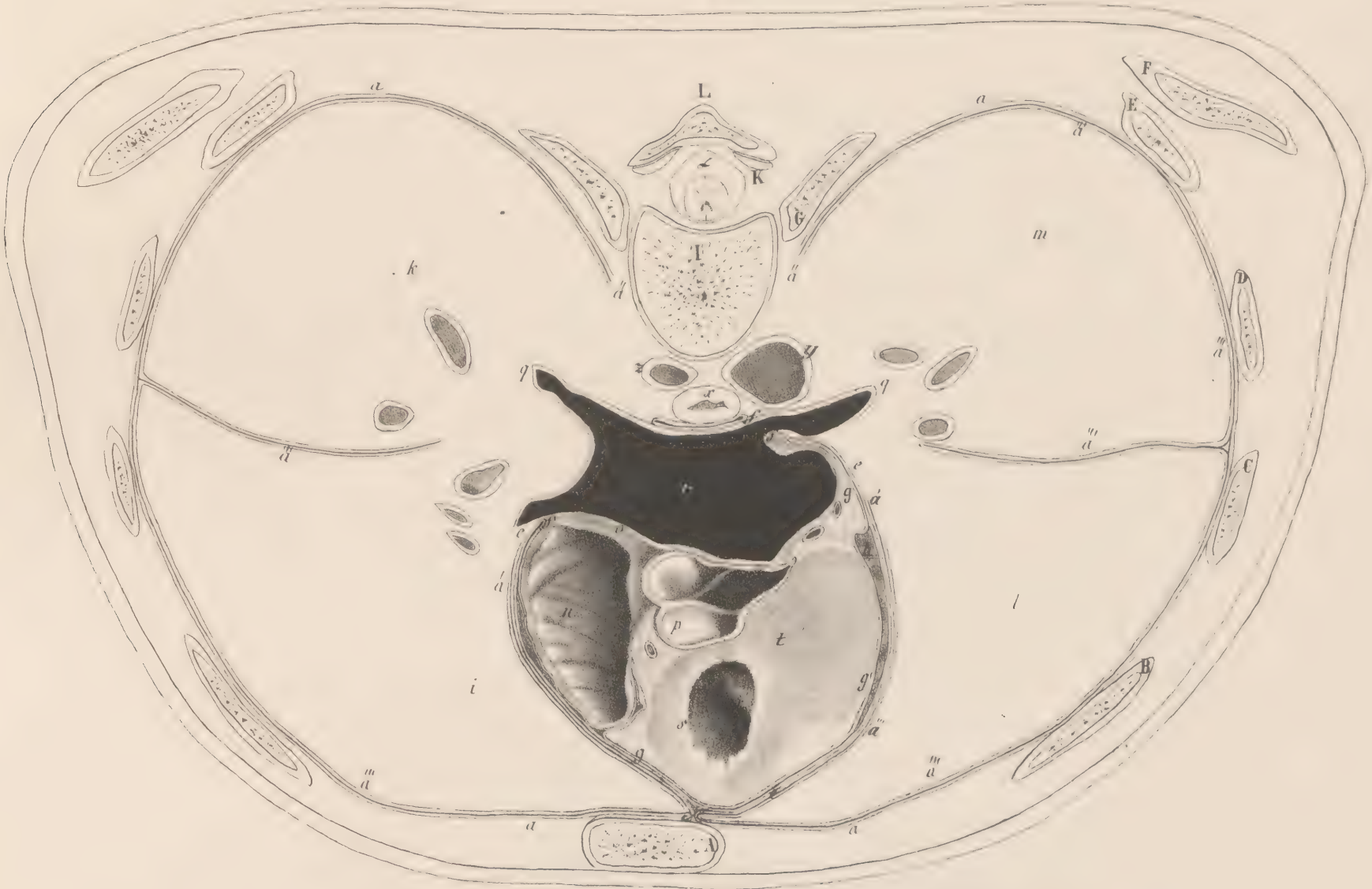

Fig. 1.



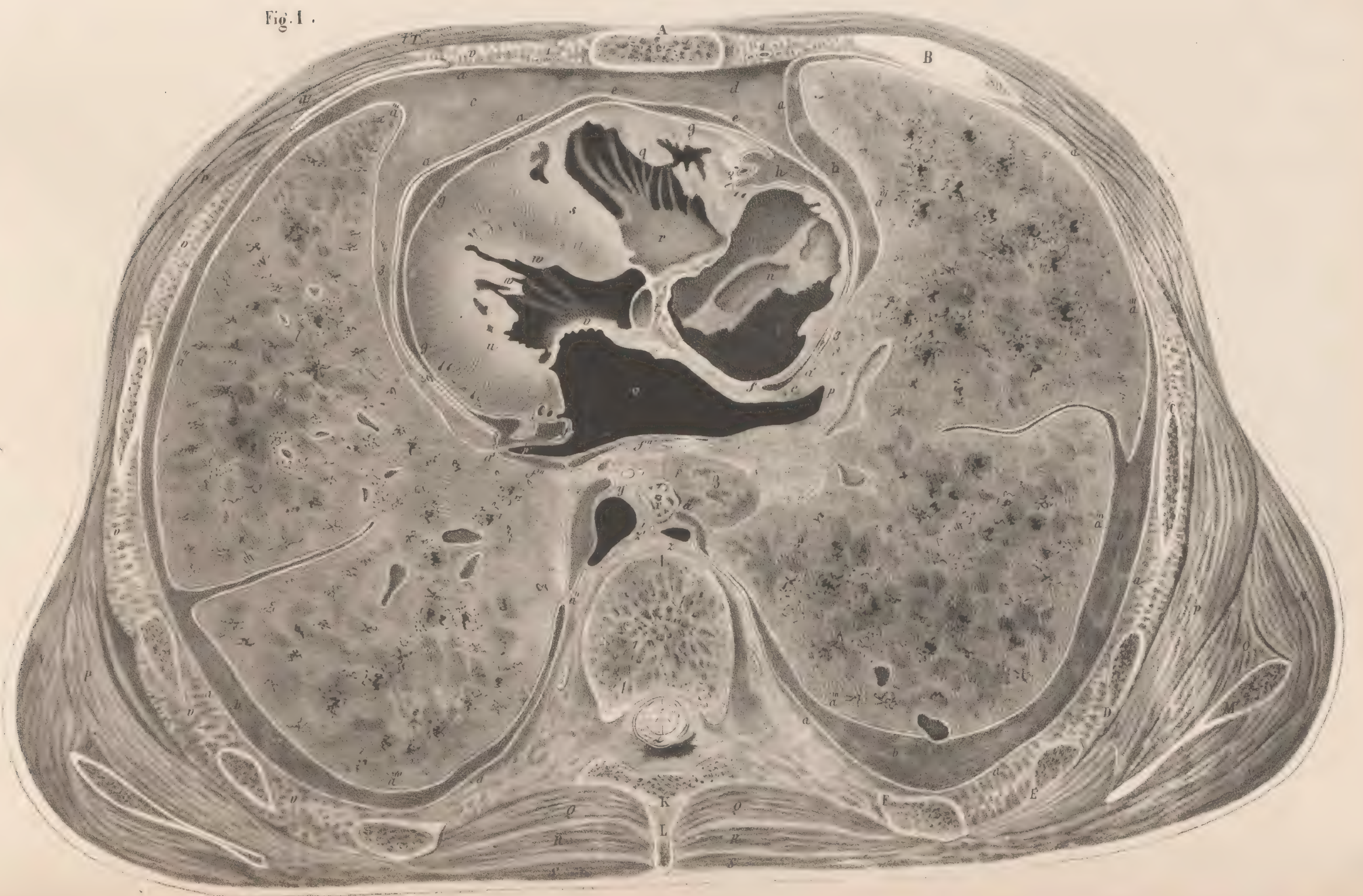

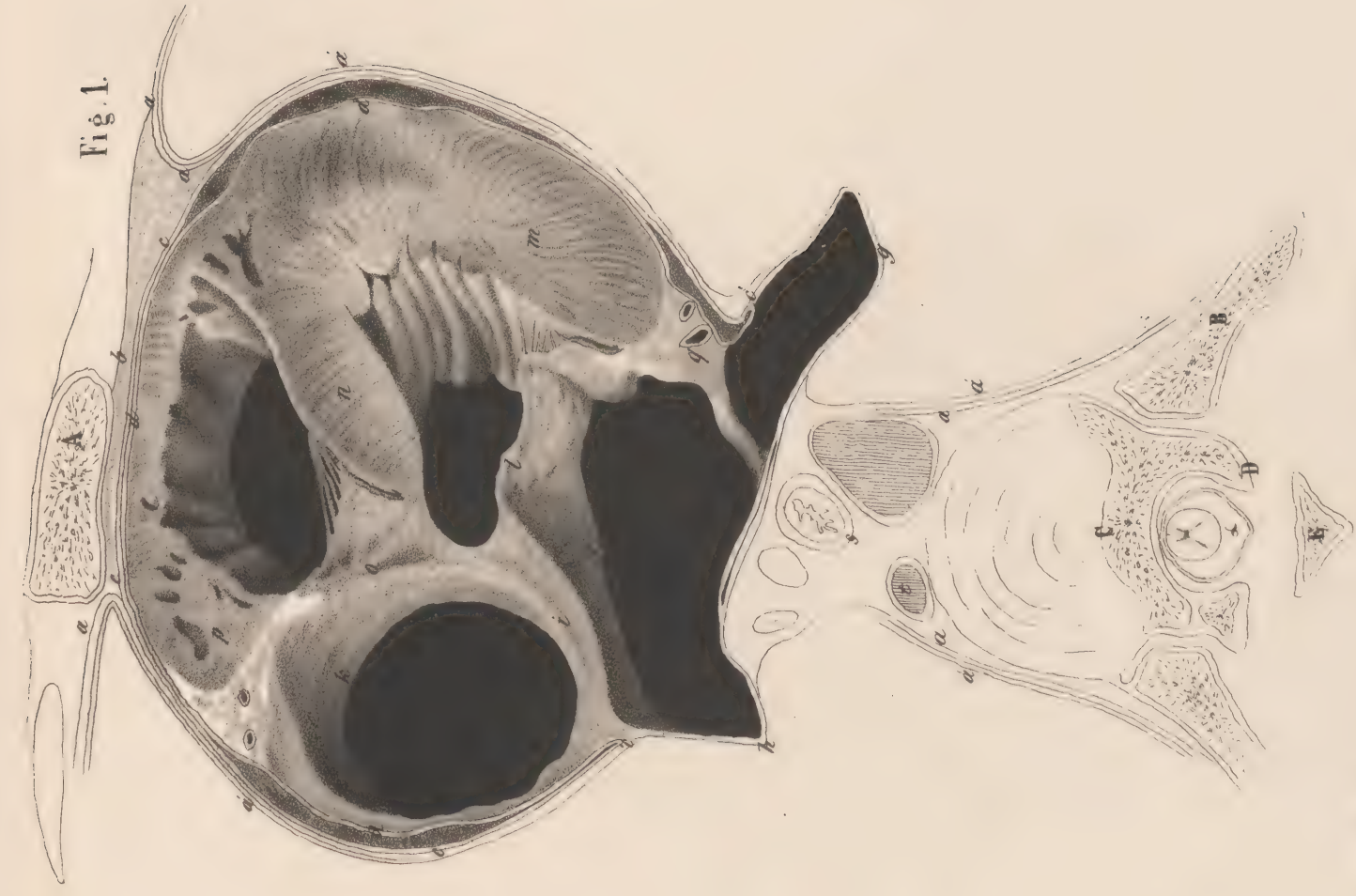

Fig. 1.



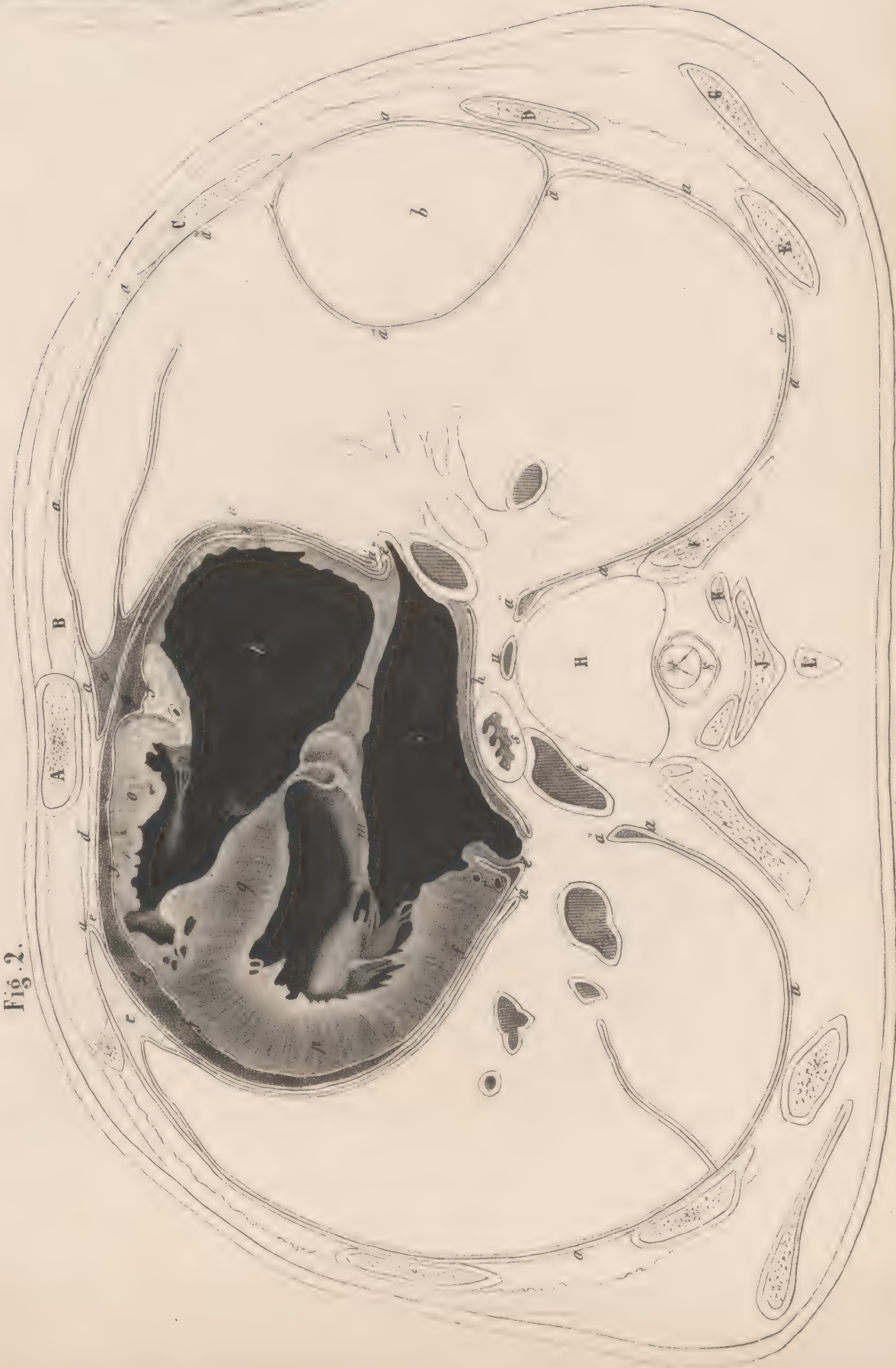

Fig. 2.

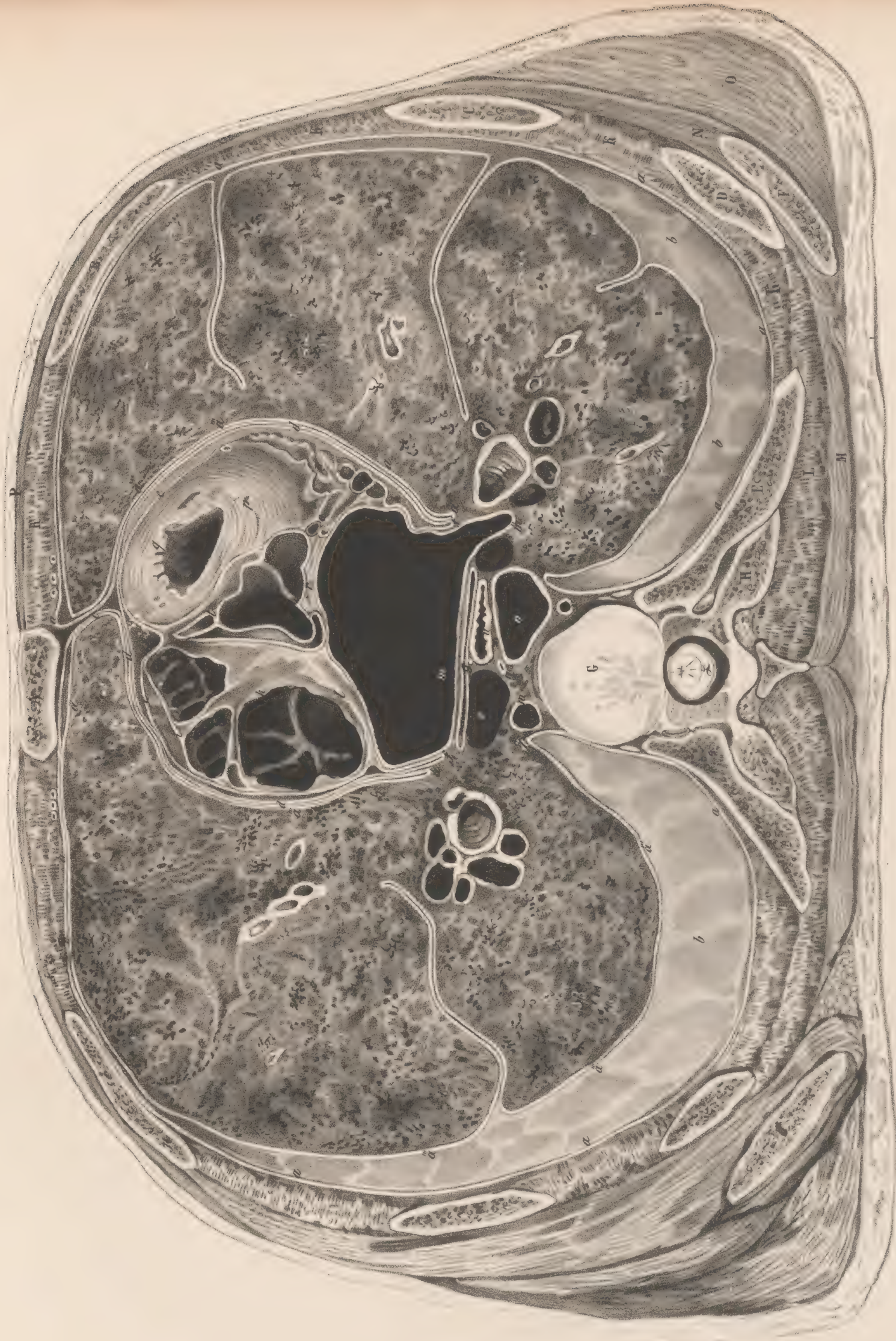

Fig. 3.

Fig. 1.



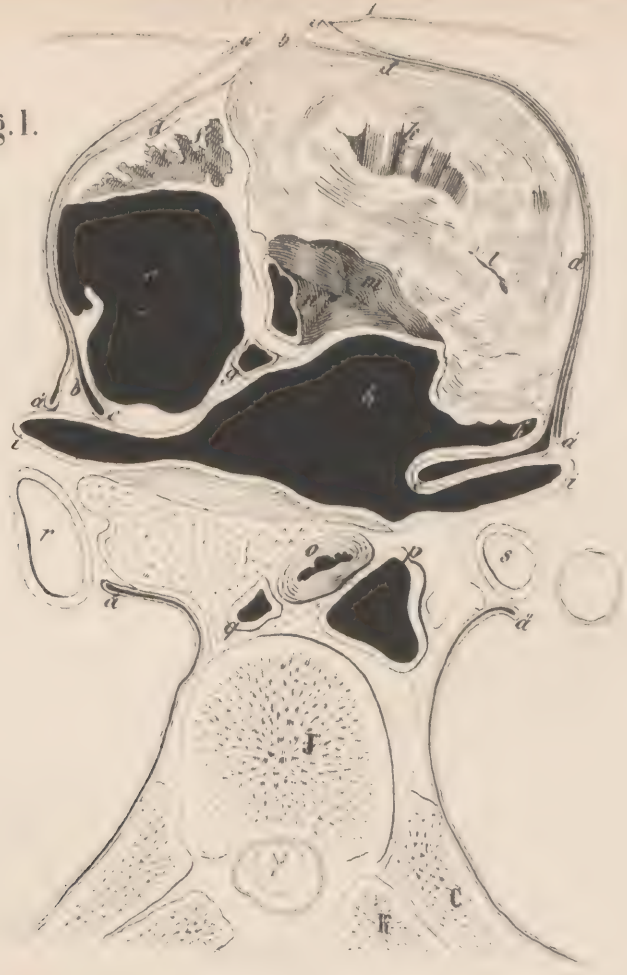

Fig. 2.



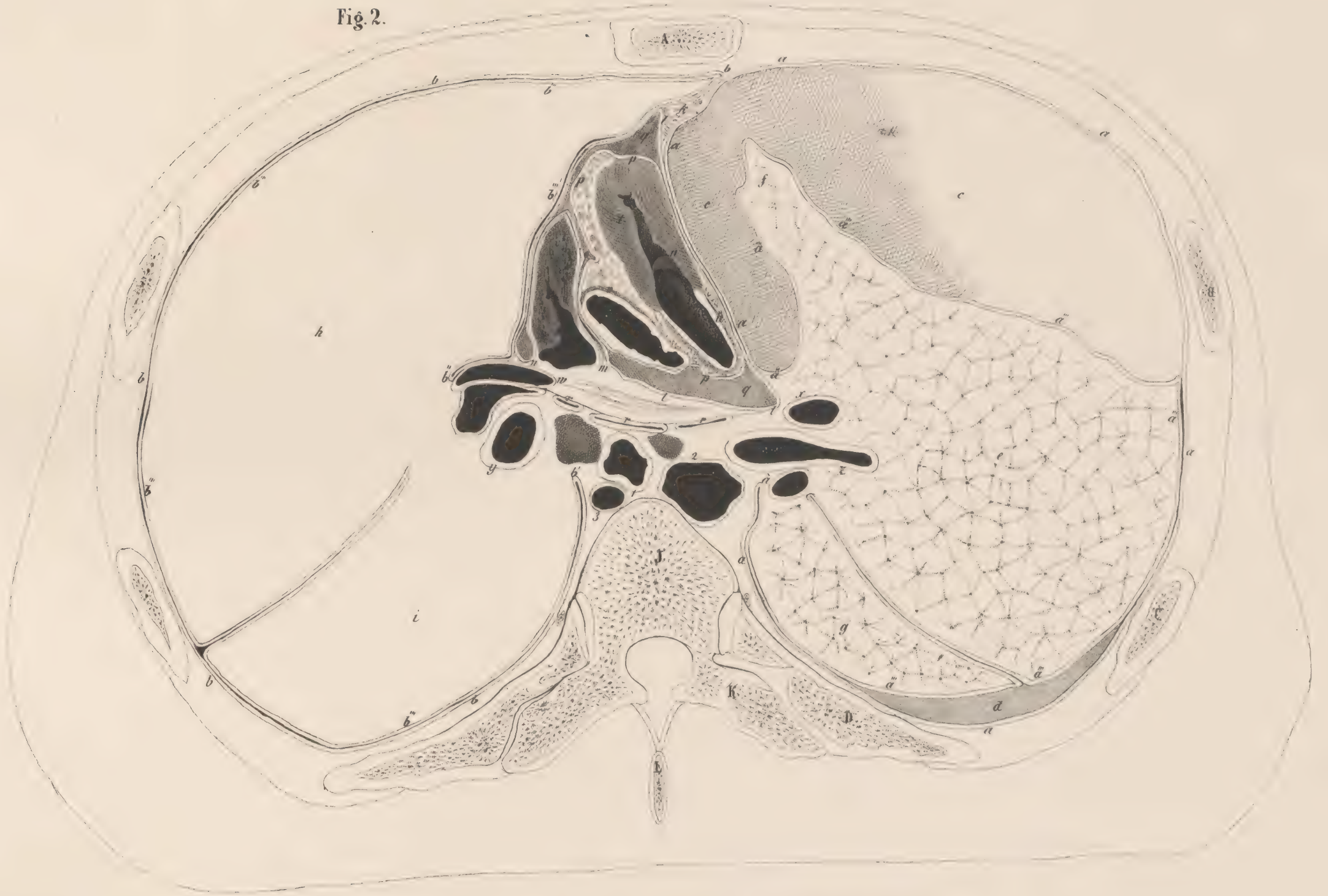

Fig. 3.



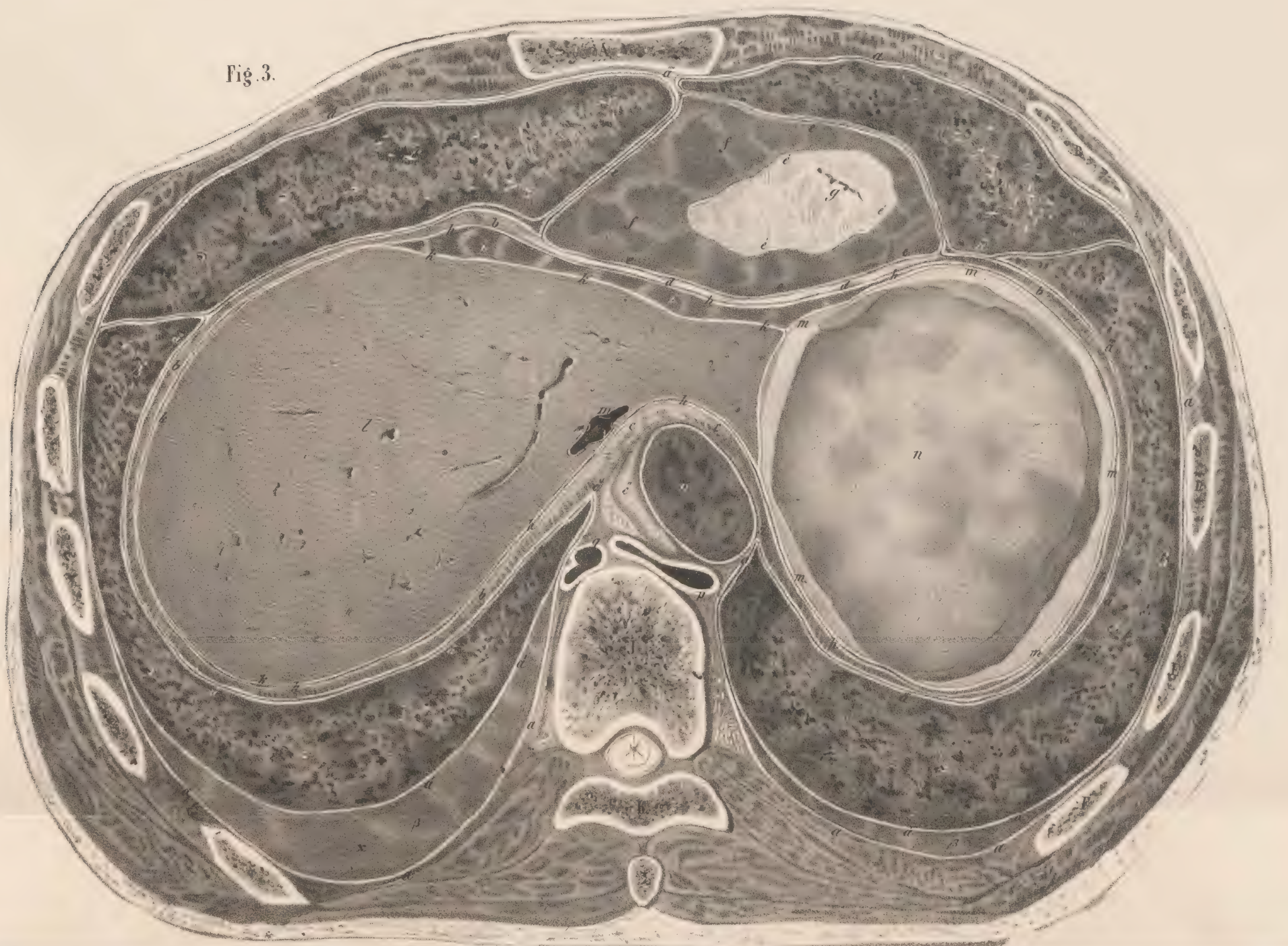

Fig. 1.



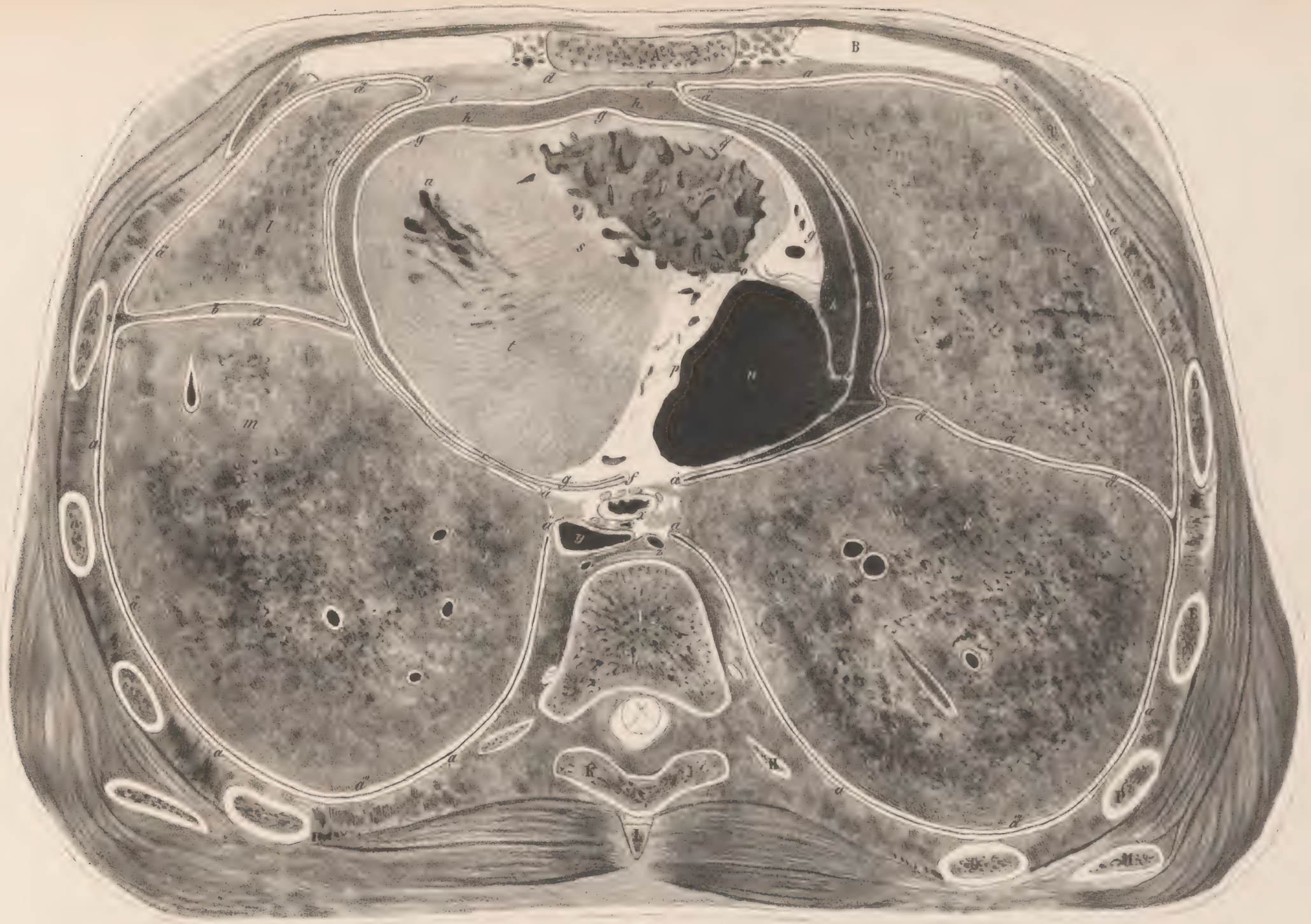

Fig. 2.



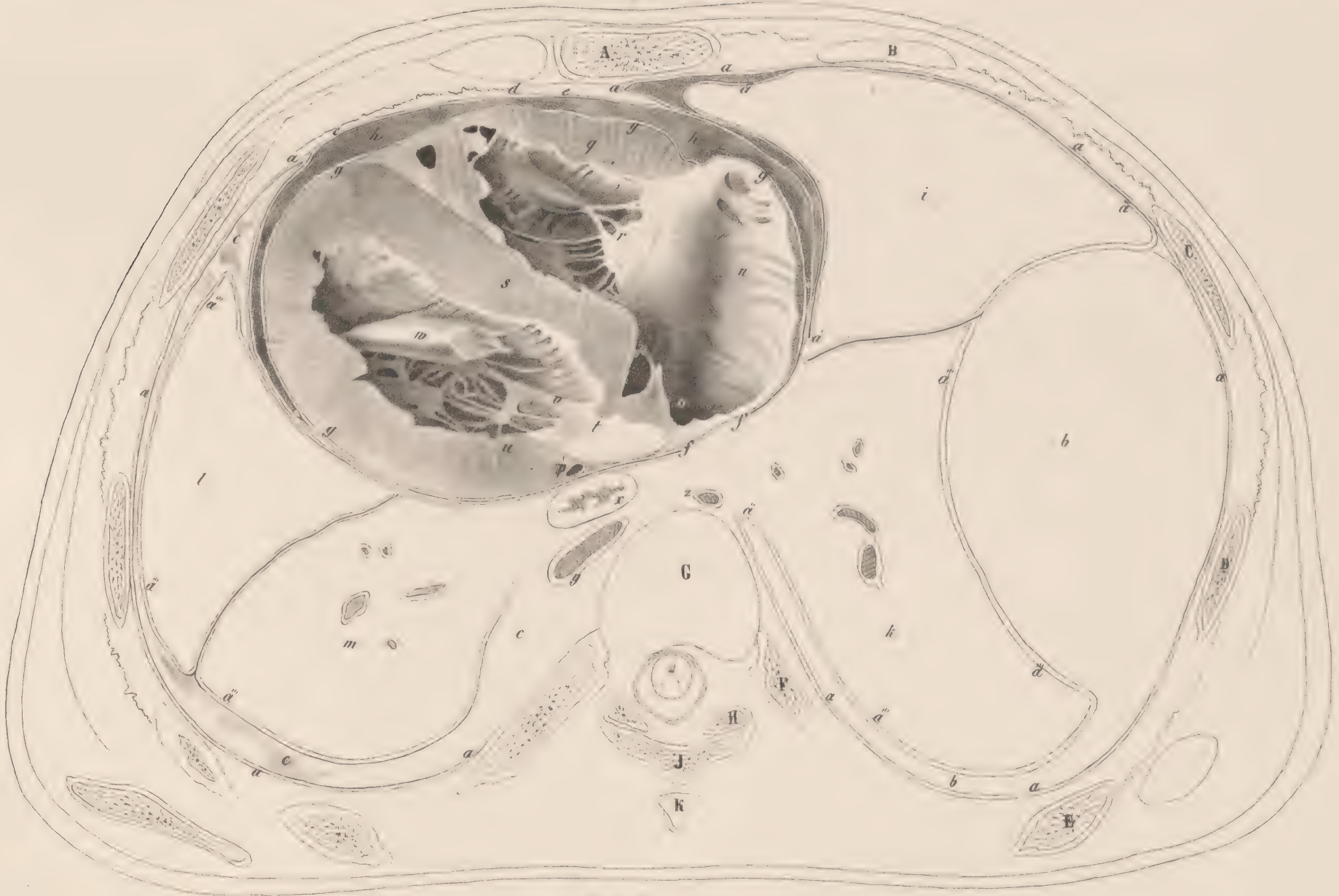

Fig. 3.

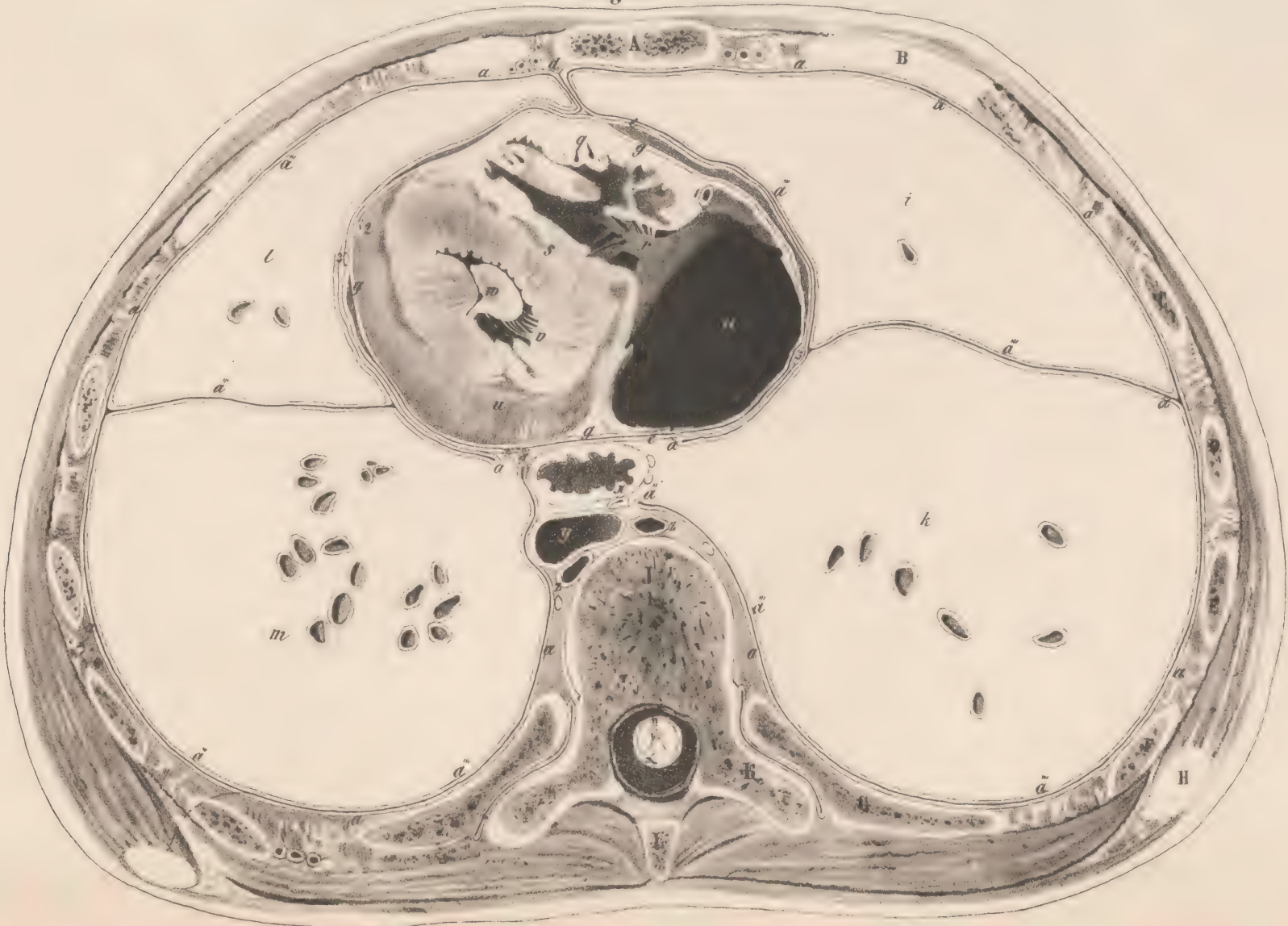

Fig. 2

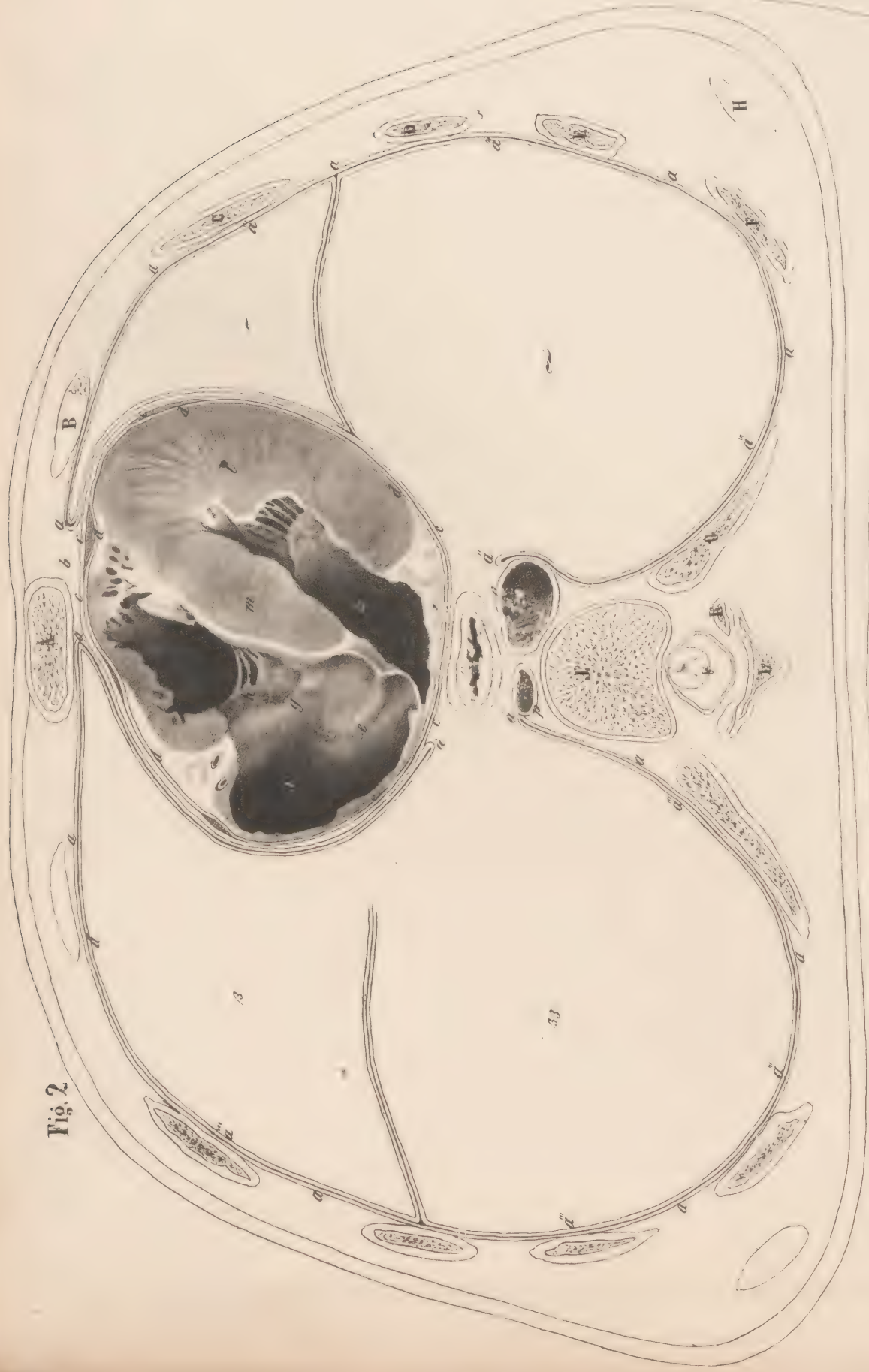

Fig. 1.



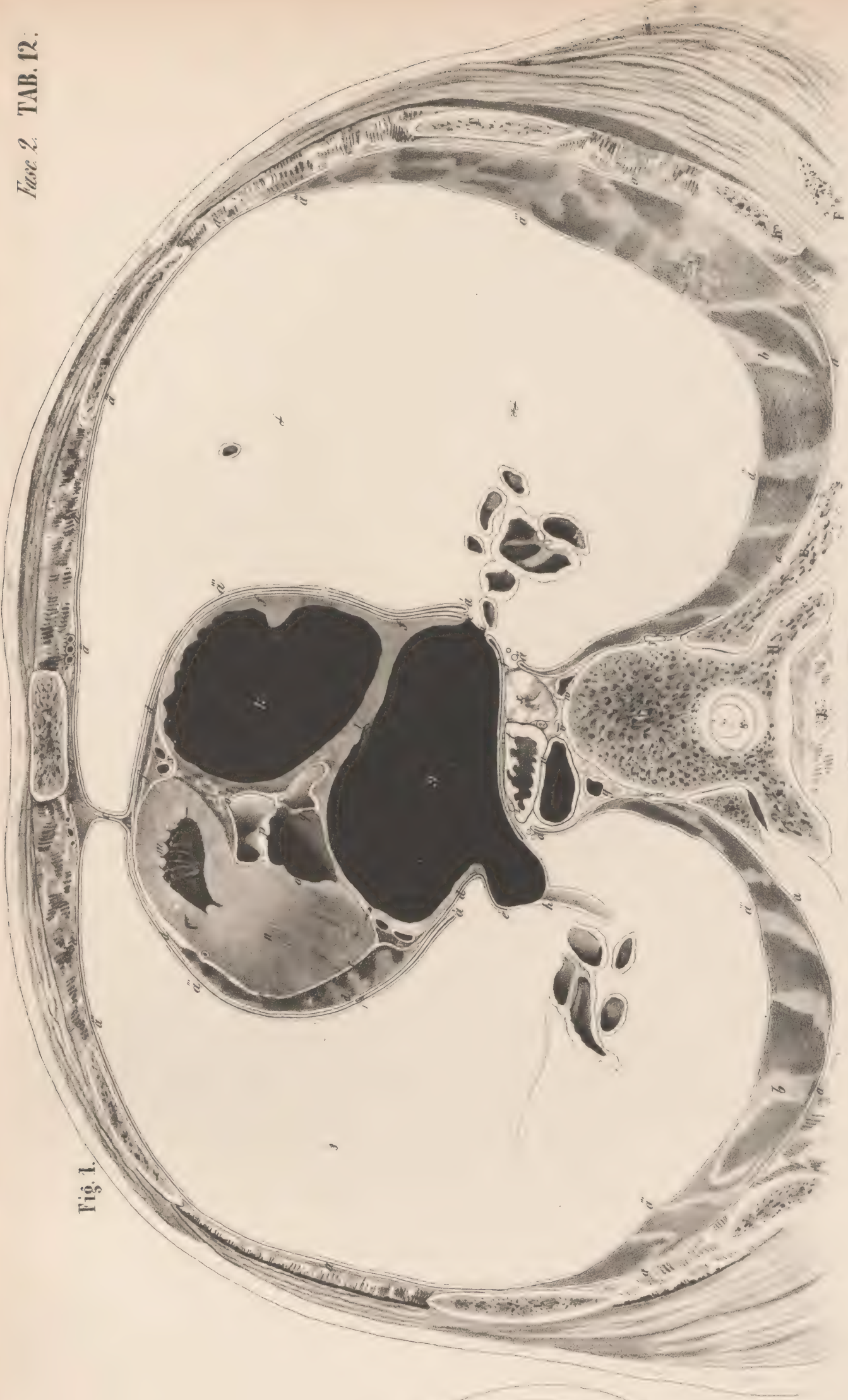

Fig. 3.

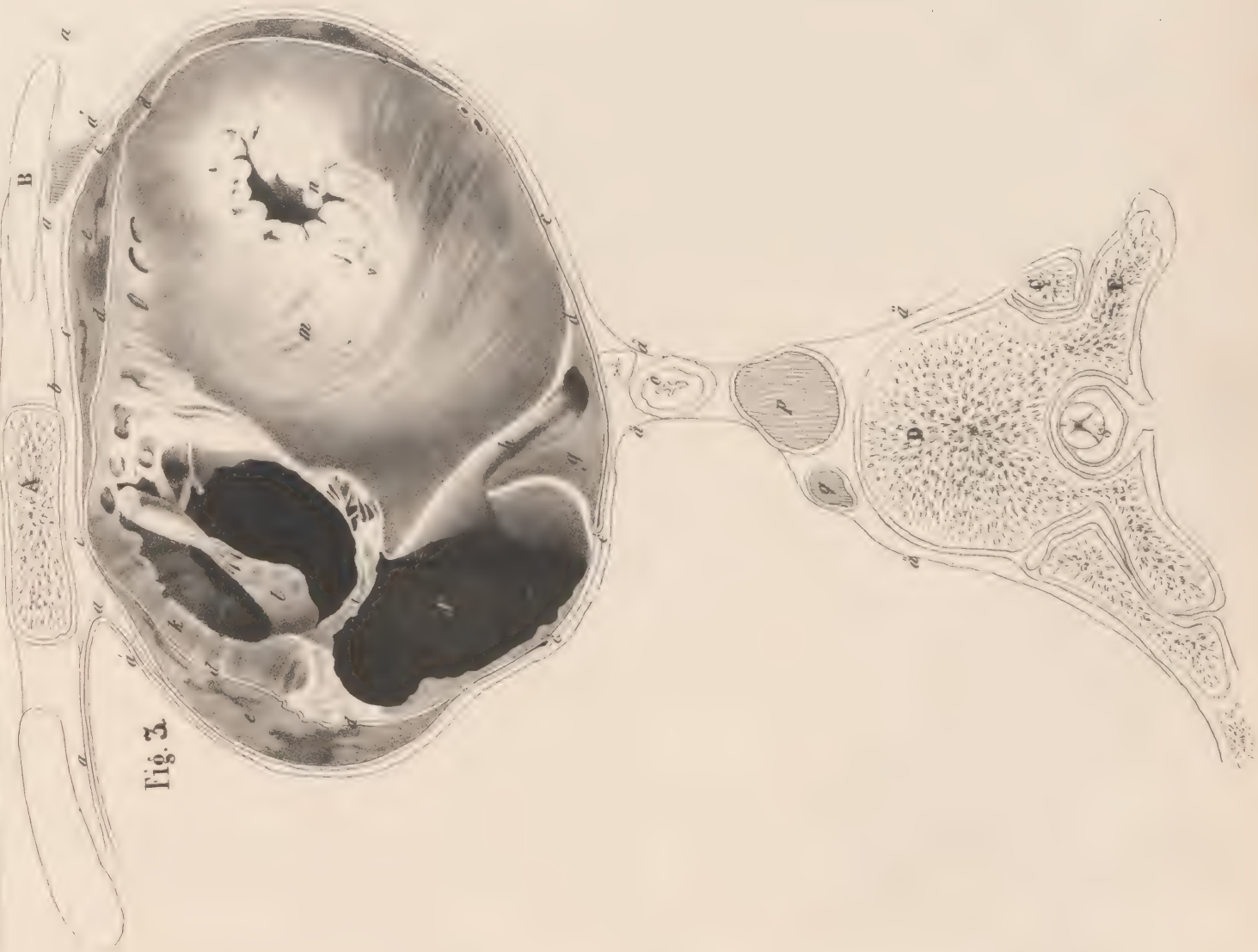

Fig. 4.

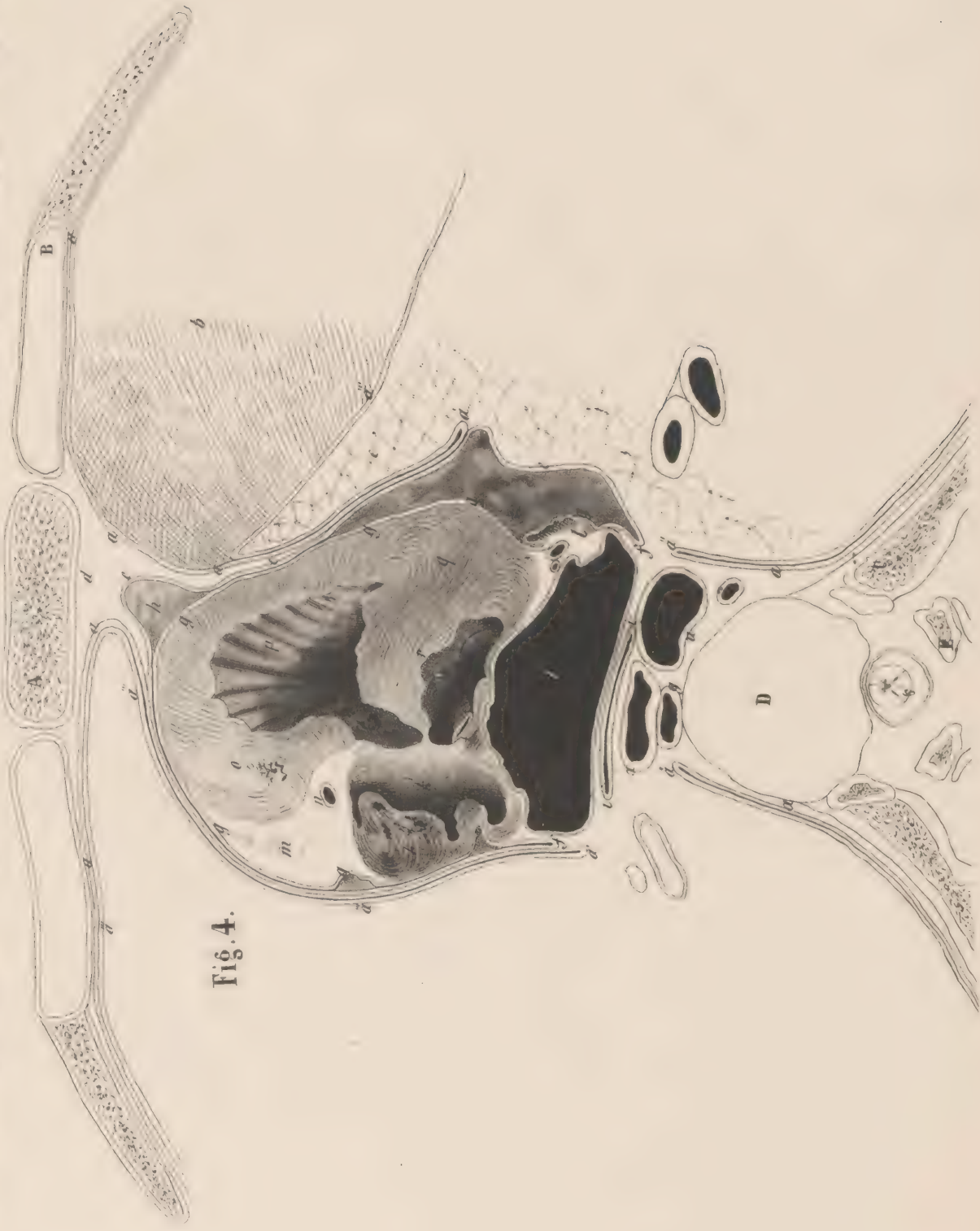

Fig. 1.

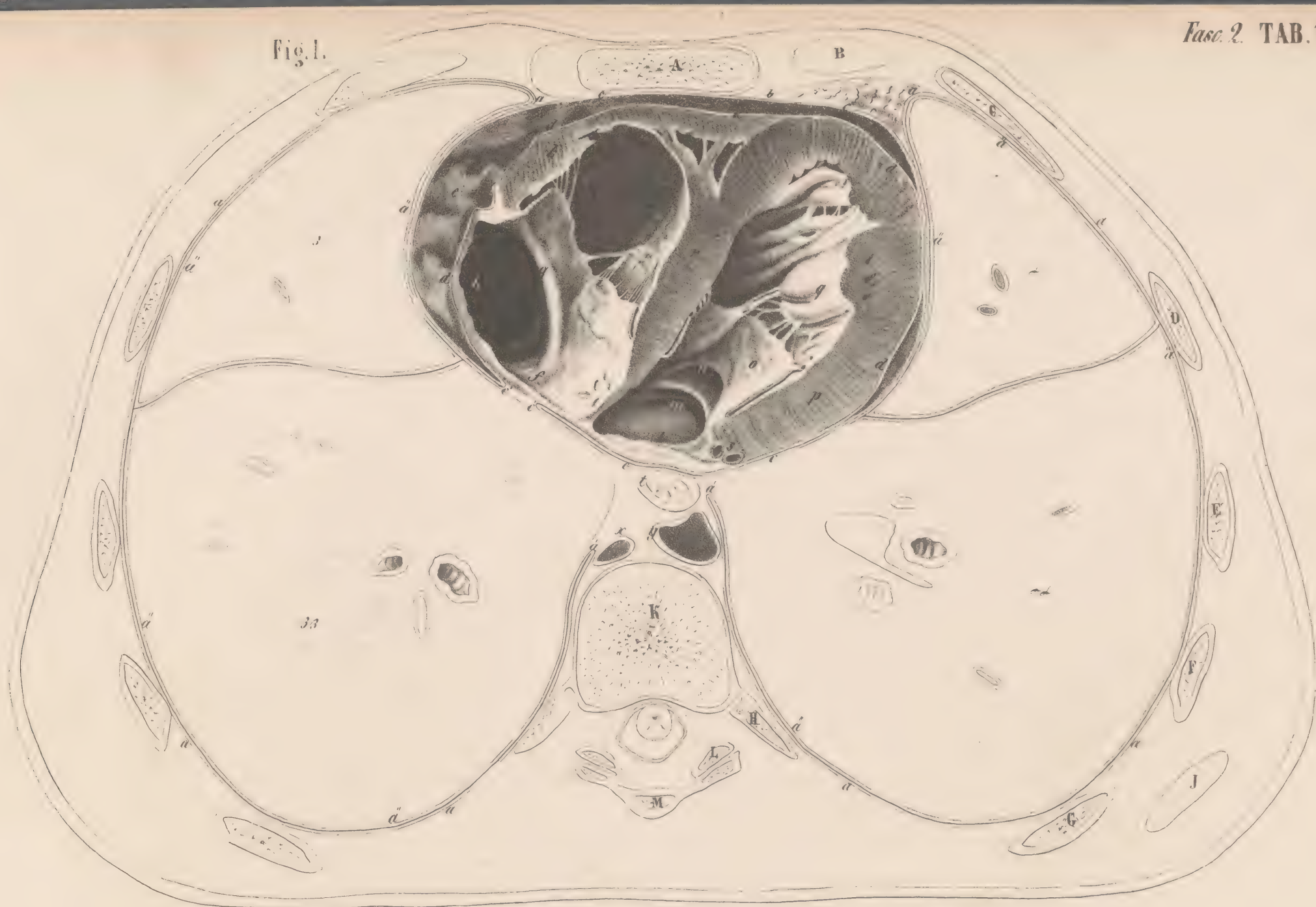

Fig. 2.

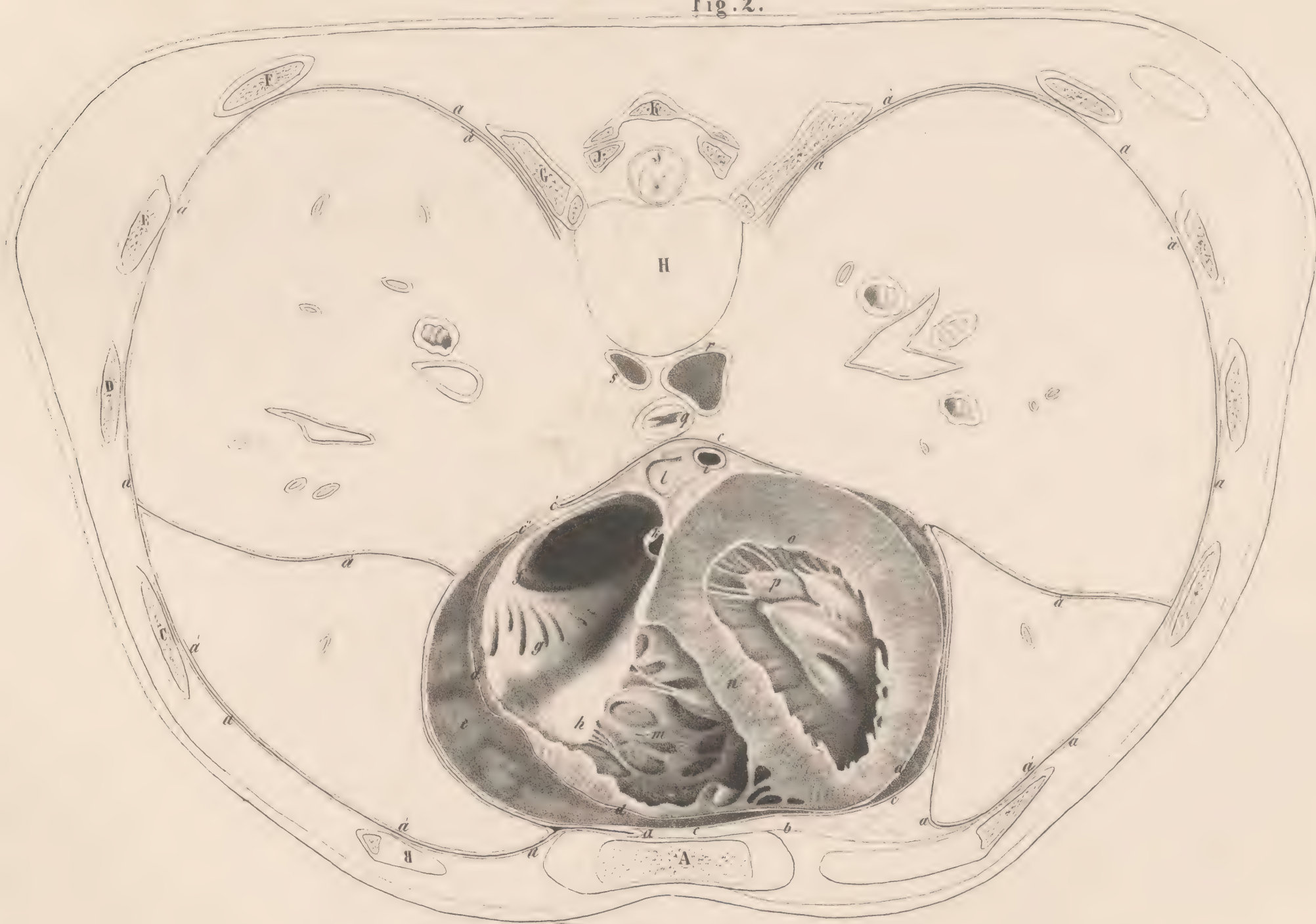

Fig. 3.

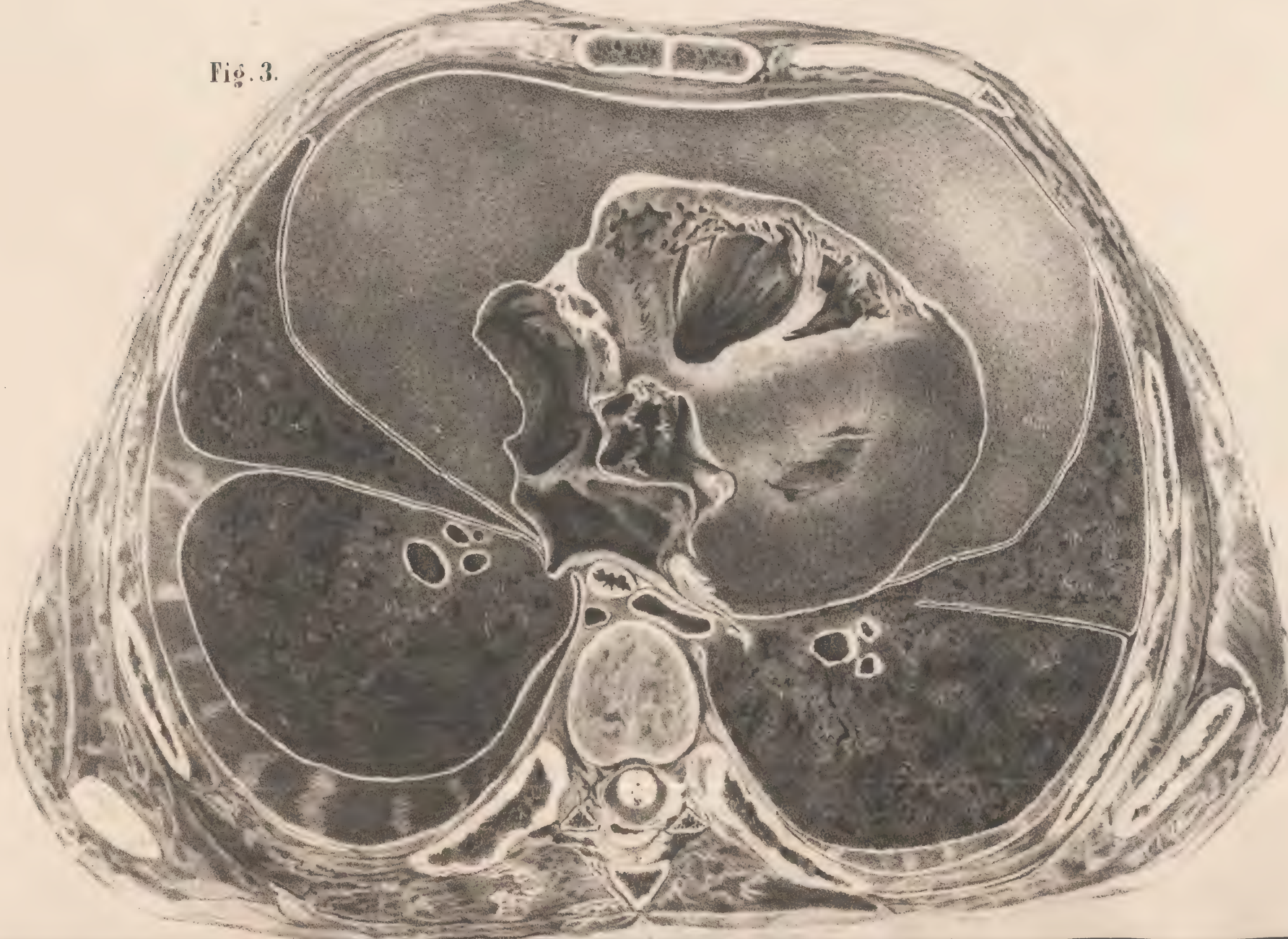

Fig. 1.

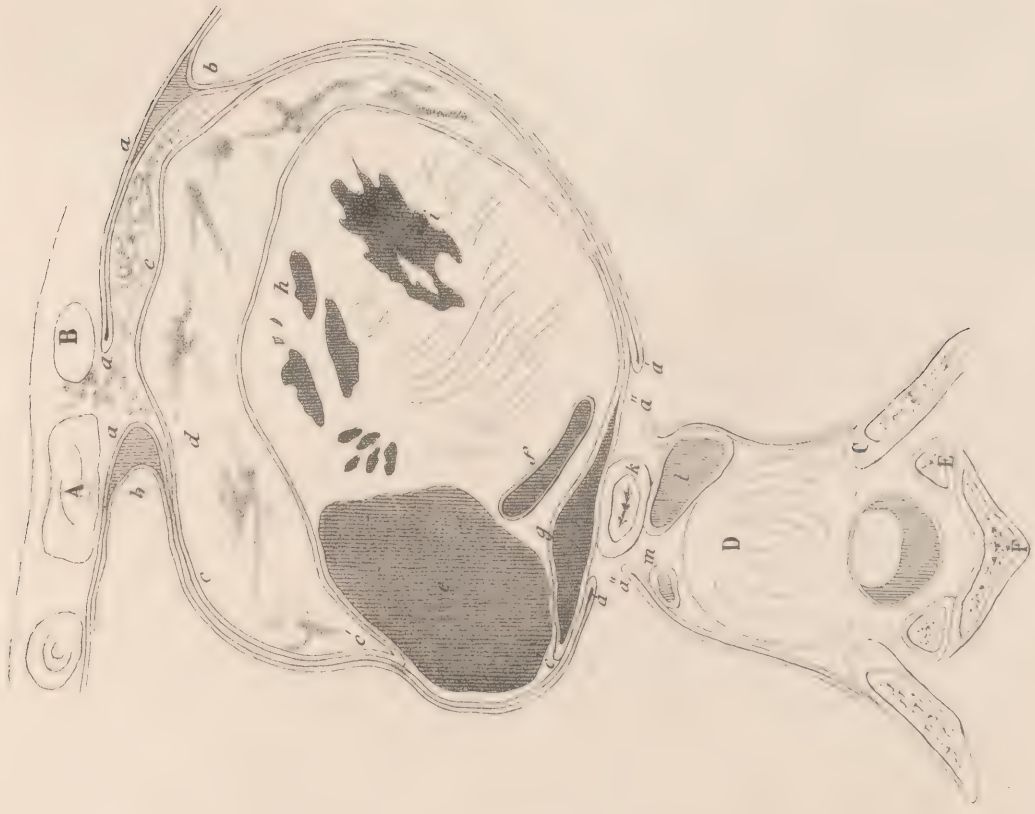

Fig. 5.

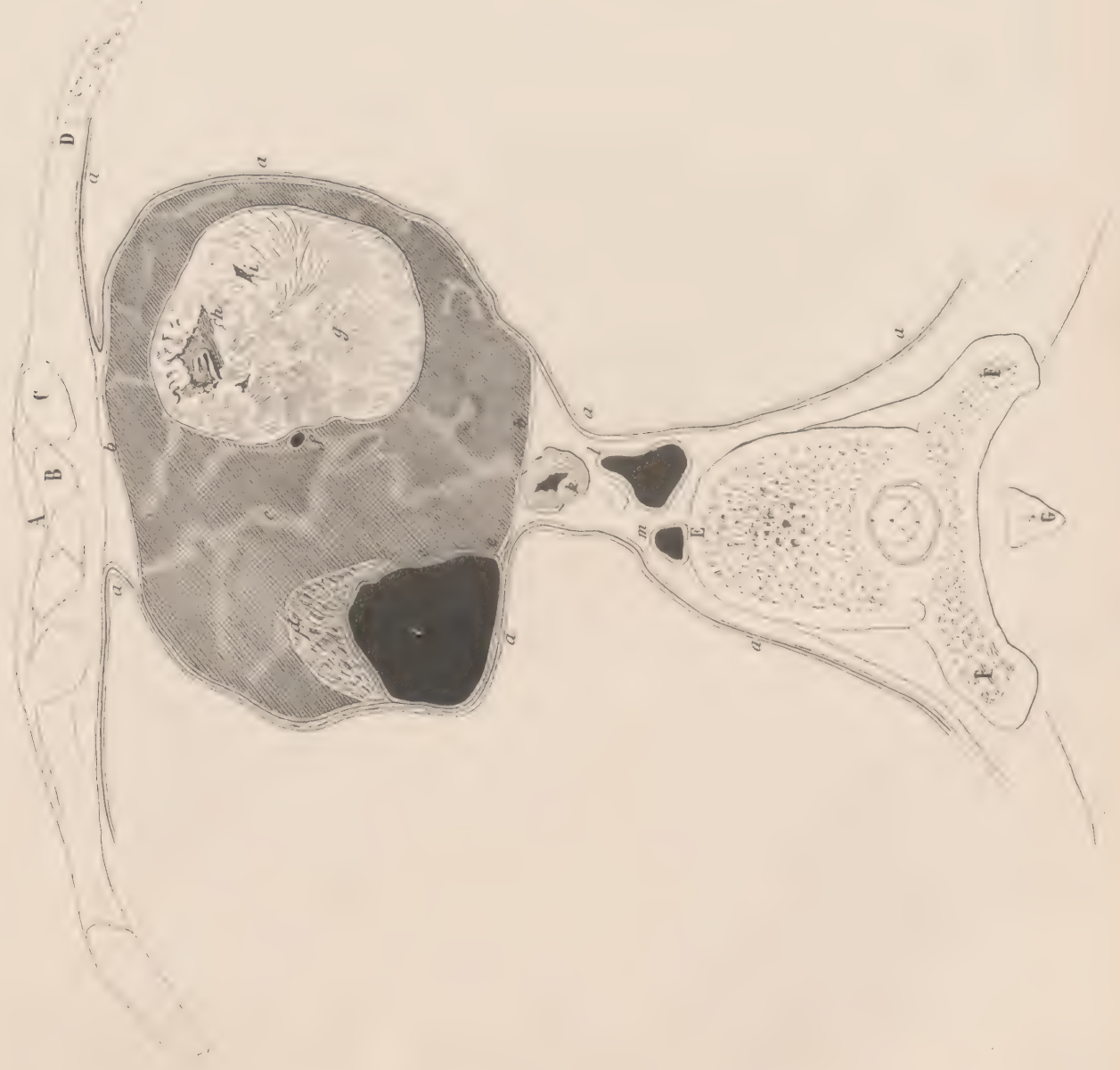

Fig. 4.



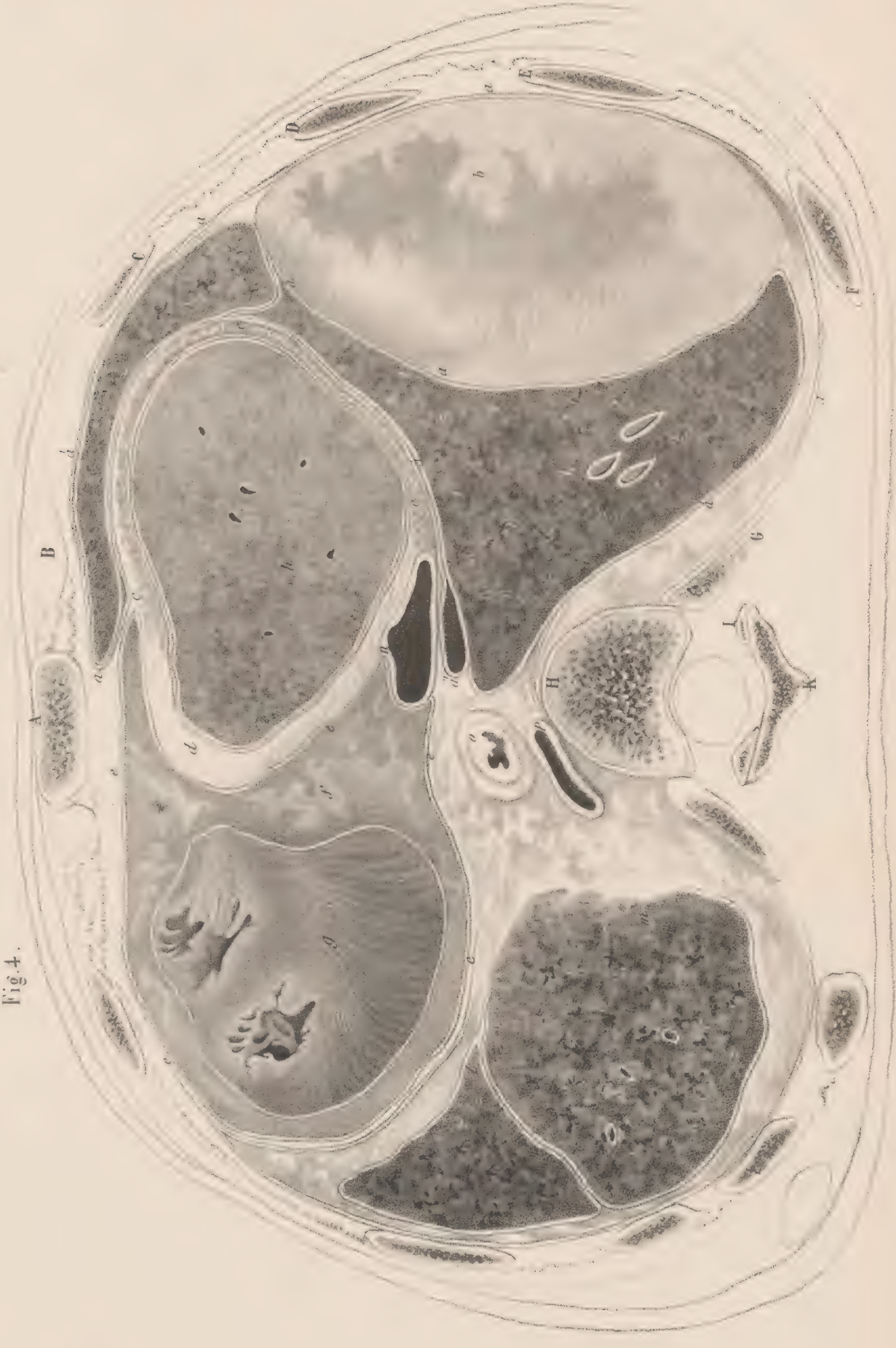

Fig. 1.

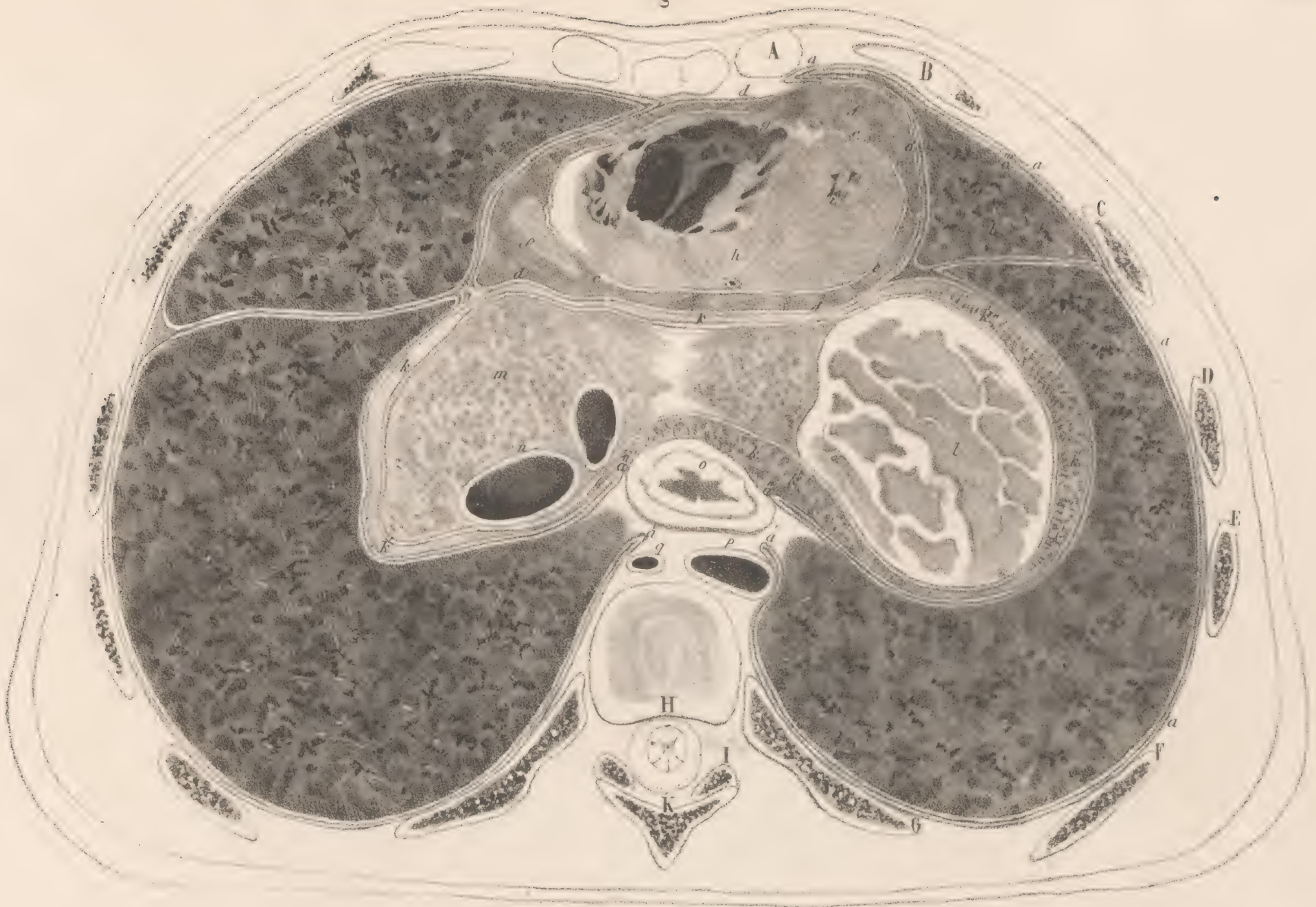

Fig. 2.

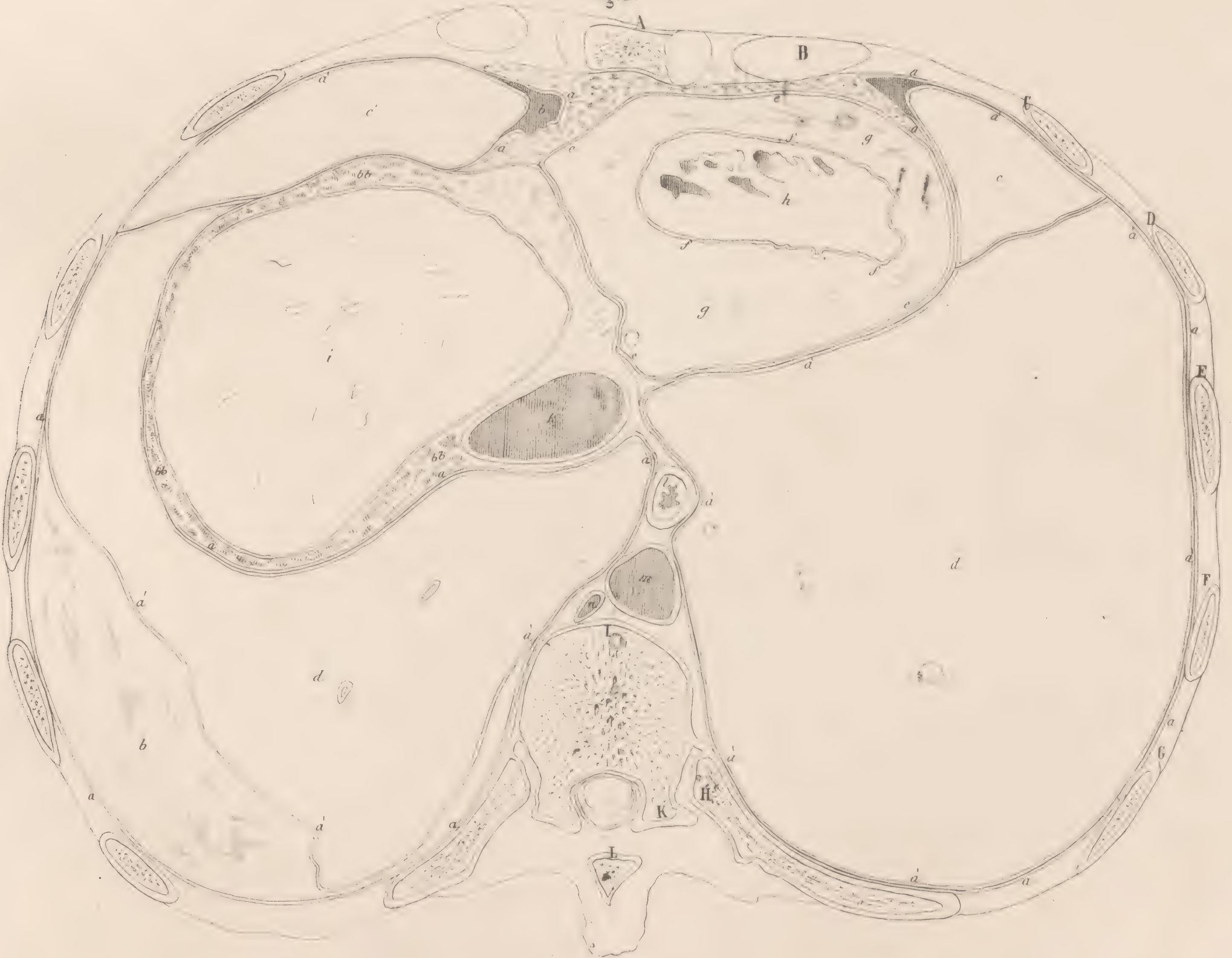

Fig. 3.



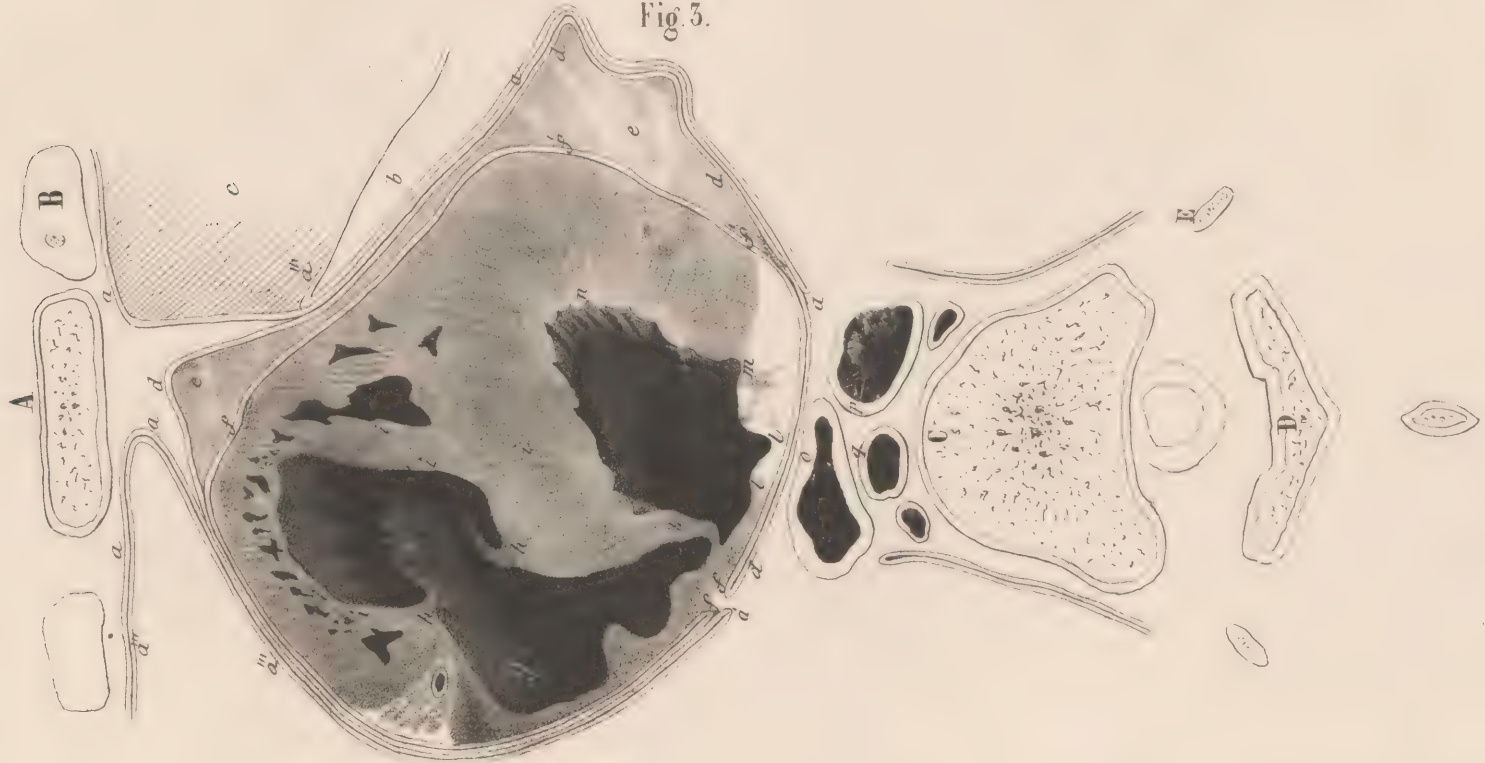

Fig. 1.



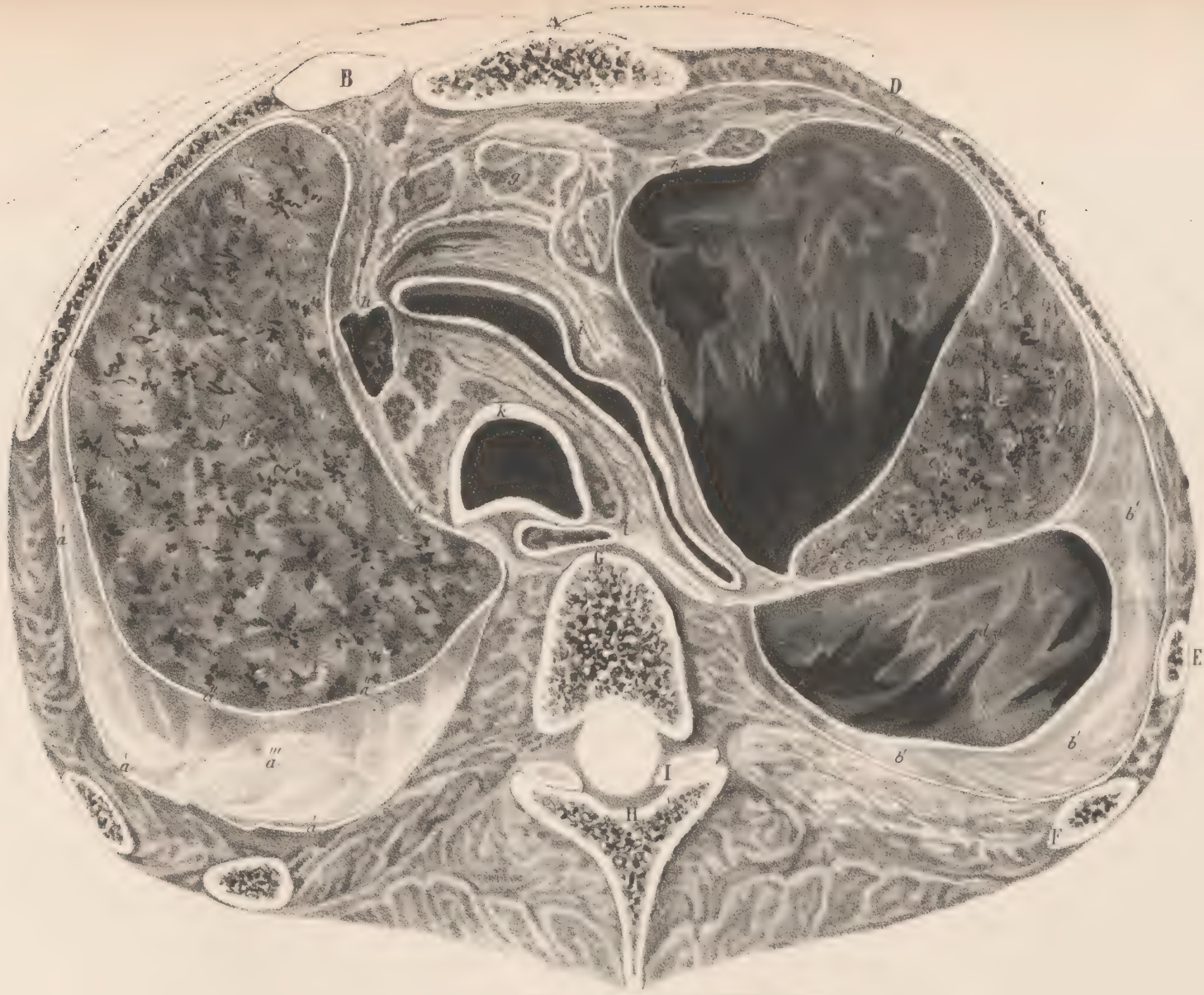

Fig. 2.



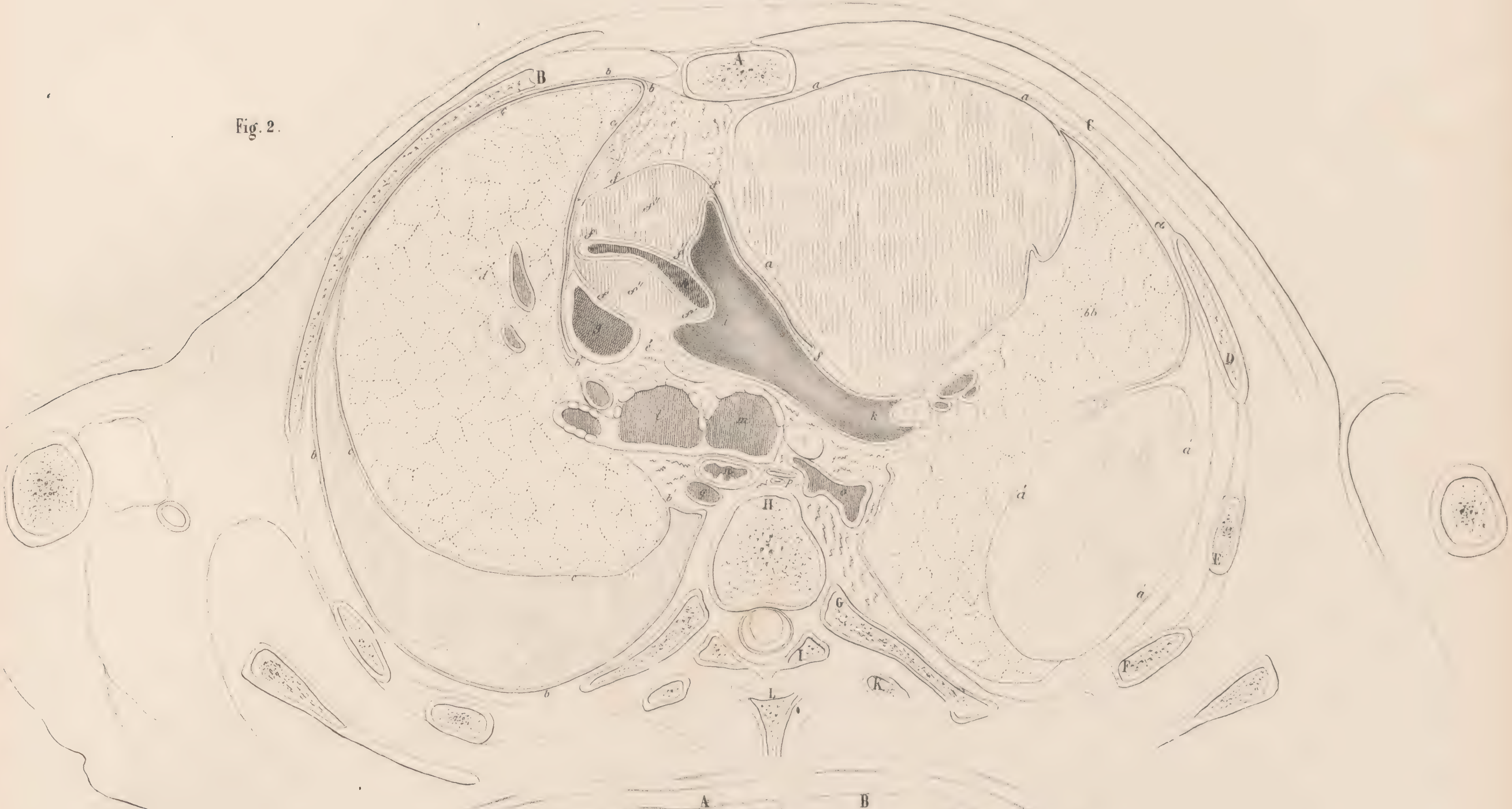

Fig. 3.





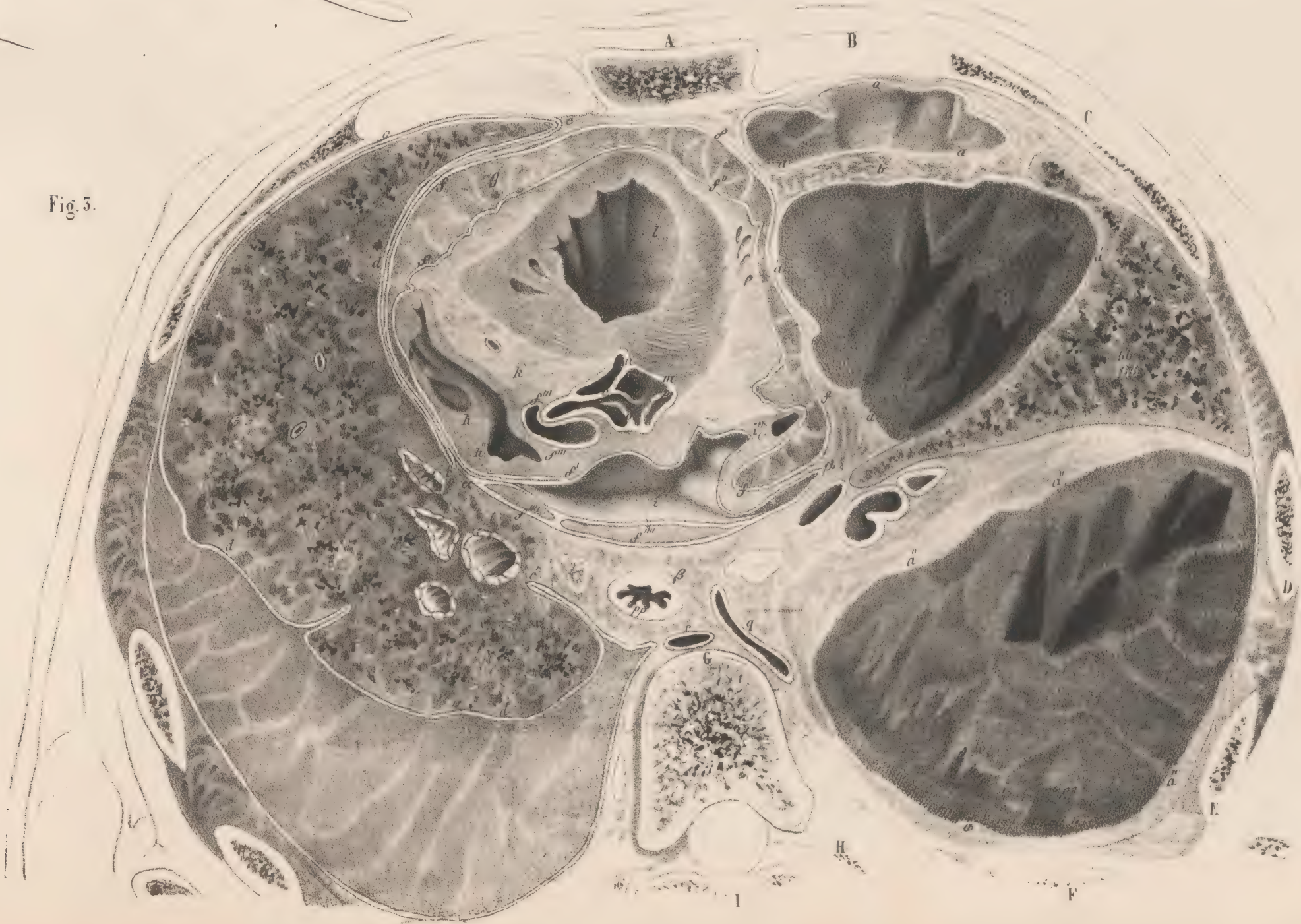

Fig. 1.



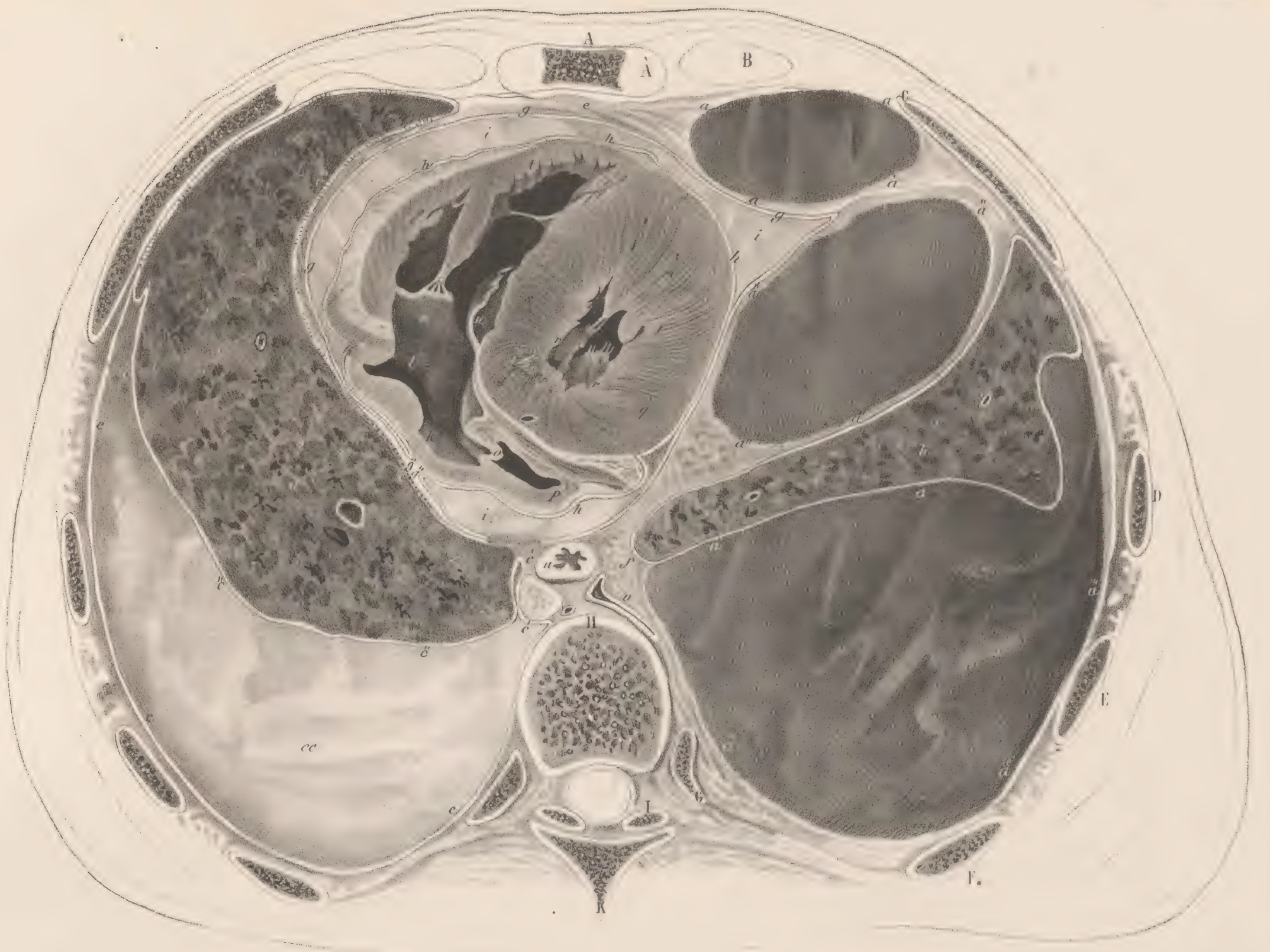

Fig. 2.

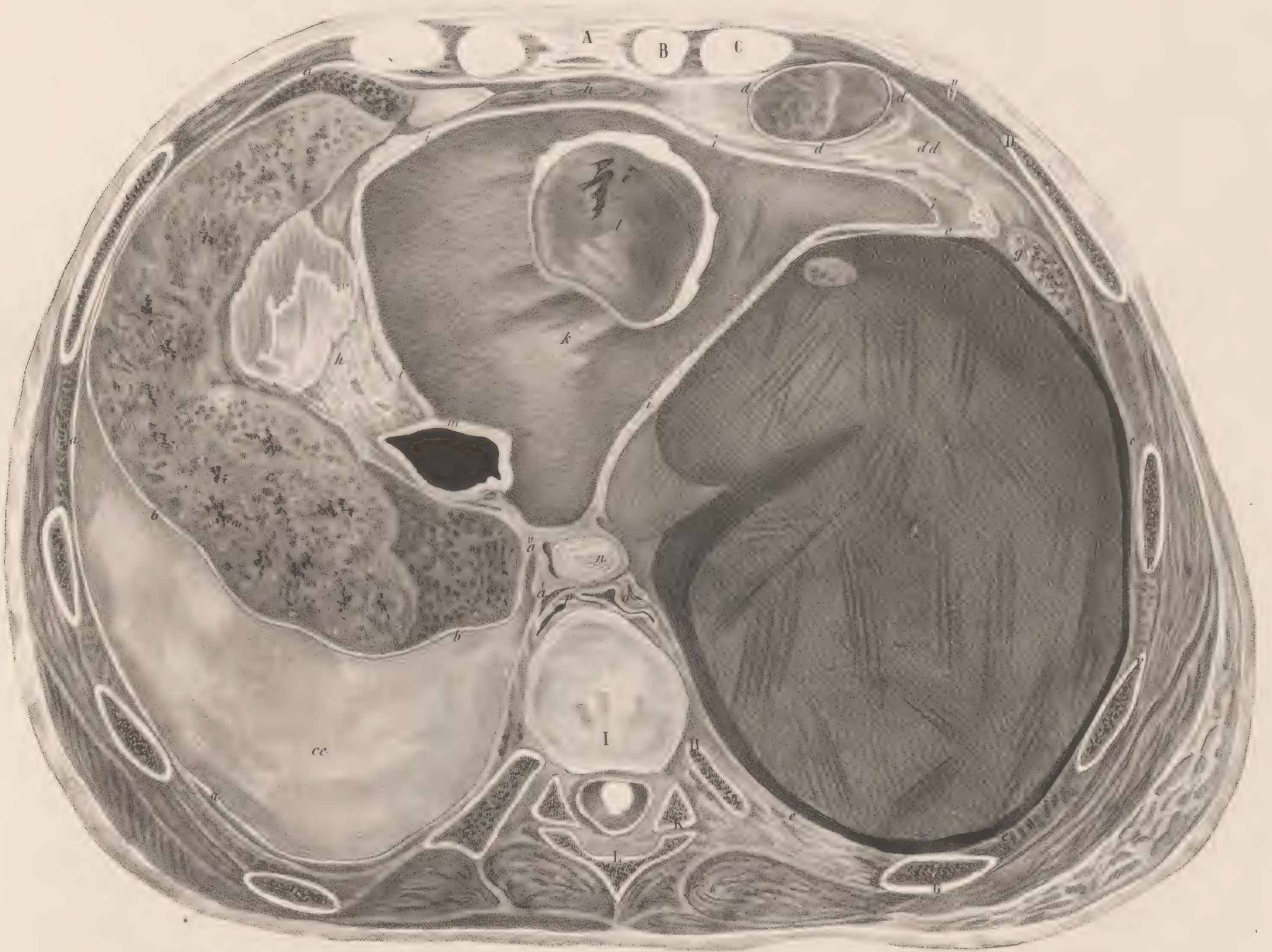

Fig. 1.



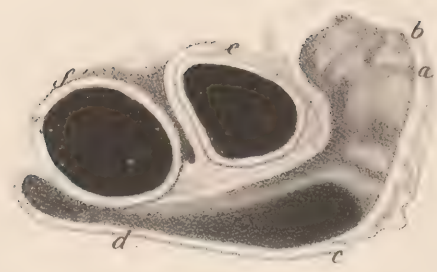

Fig. 1. a.



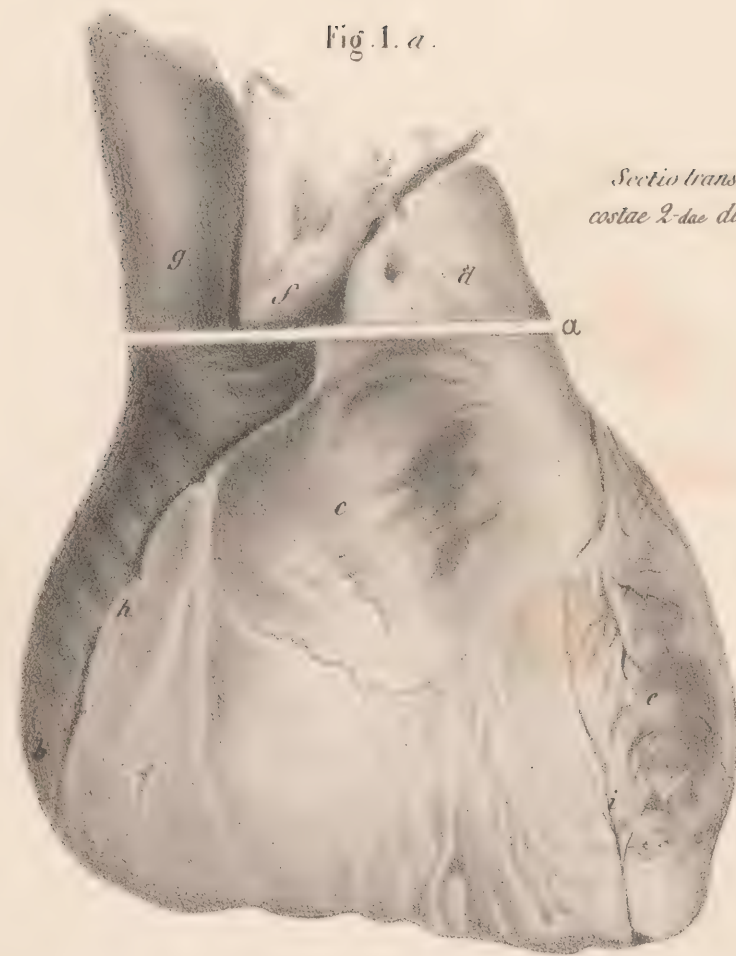

*Sectio transversa cordis per cartilagineam
costae 2-ae ducta.*

Fig. 2.

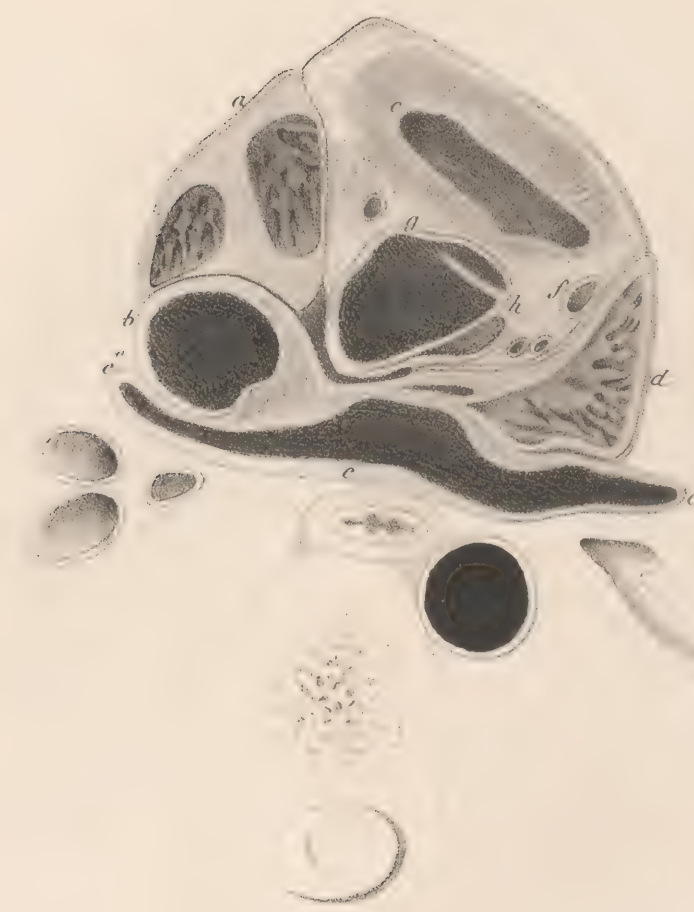

Fig. 2. a.



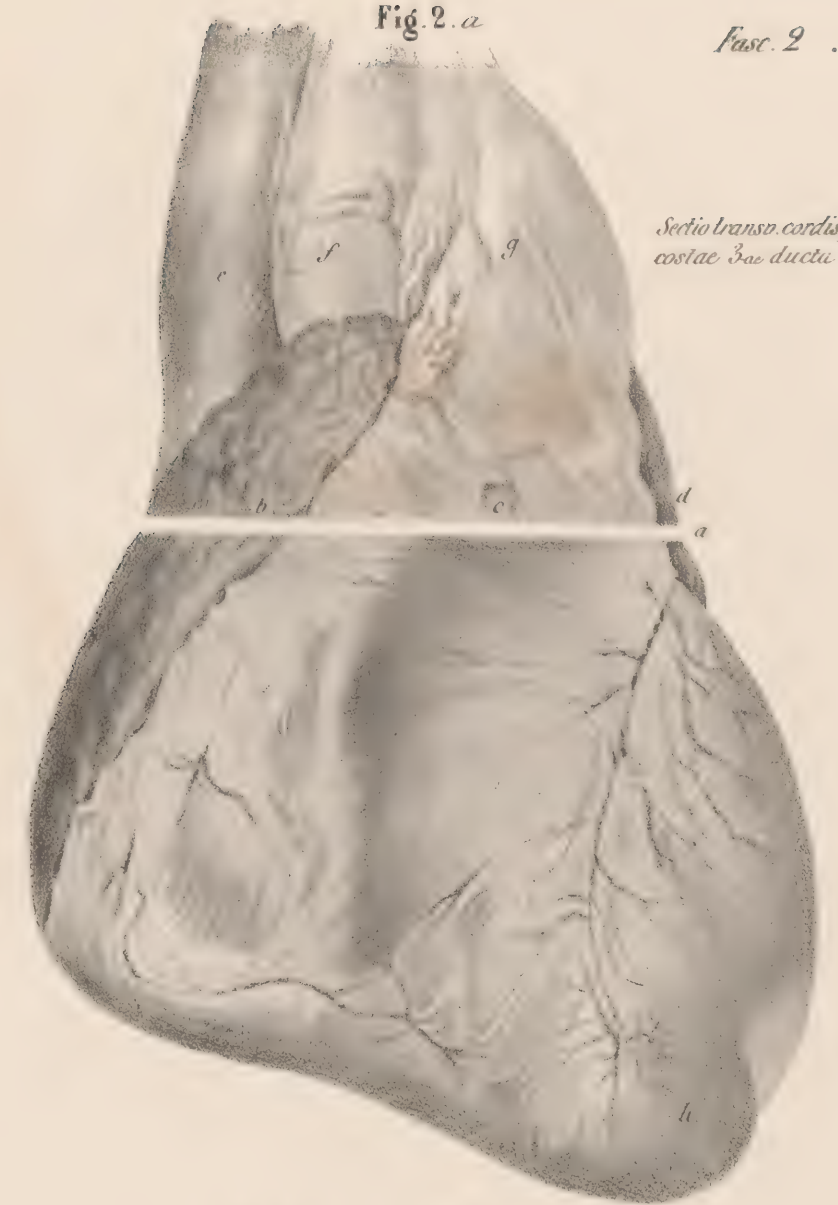

*Sectio transversa cordis per cartilagineam
costae 3-ae ducta.*

Fig. 3. a.



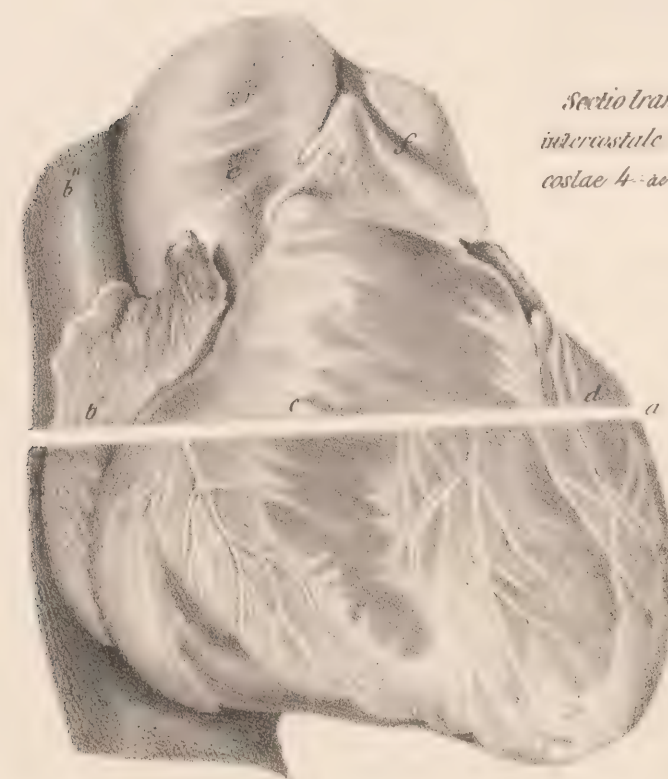

*Sectio transversa cordis per spatium
intercostale tertium et per cartilagineam
costae 4-ae ducta.*

Fig. 3.

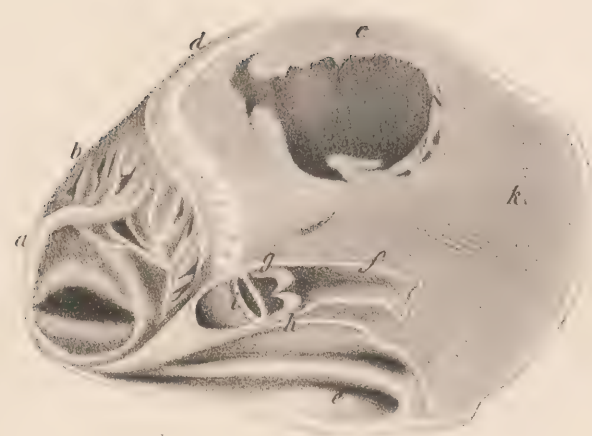

Fig. 4.

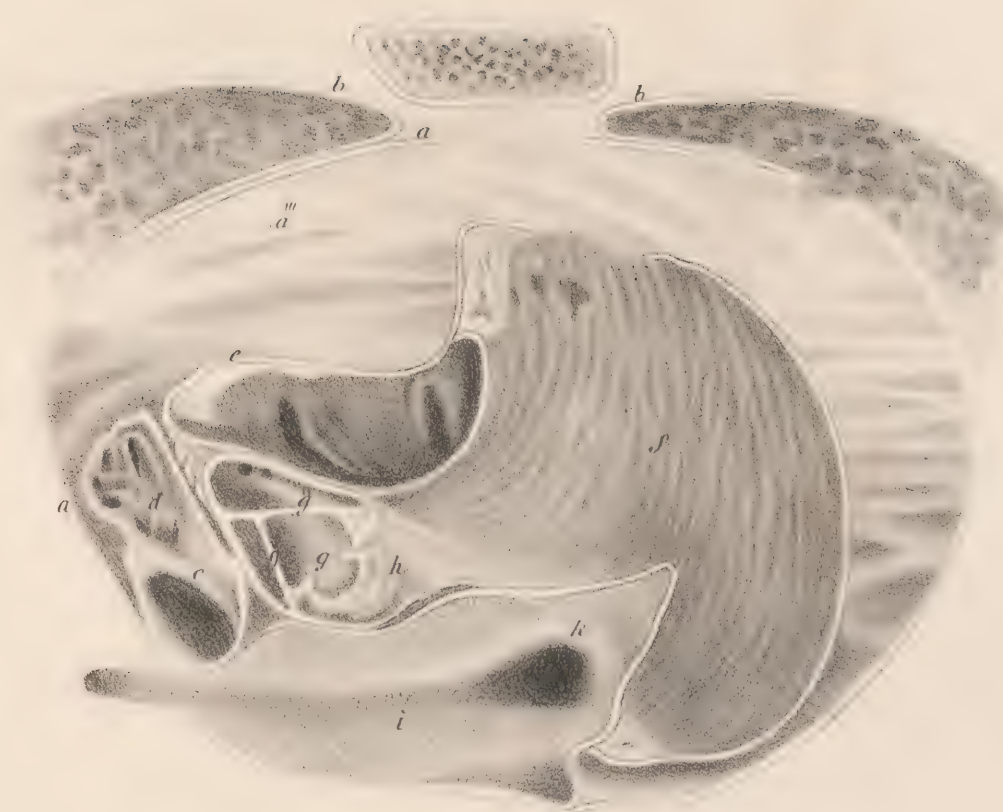

Fig. 4. a.



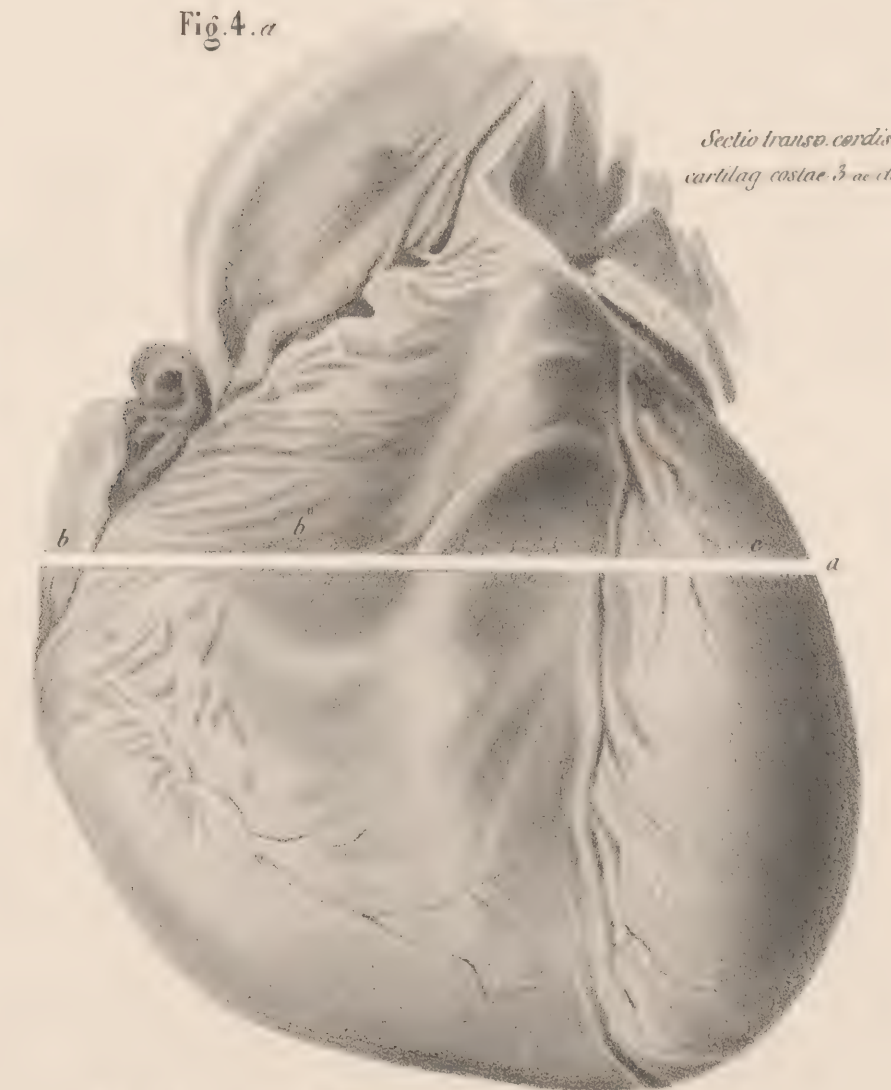

*Sectio transversa cordis per
cartilagineam costae 5-ae ducta.*

Fig. 5. a.



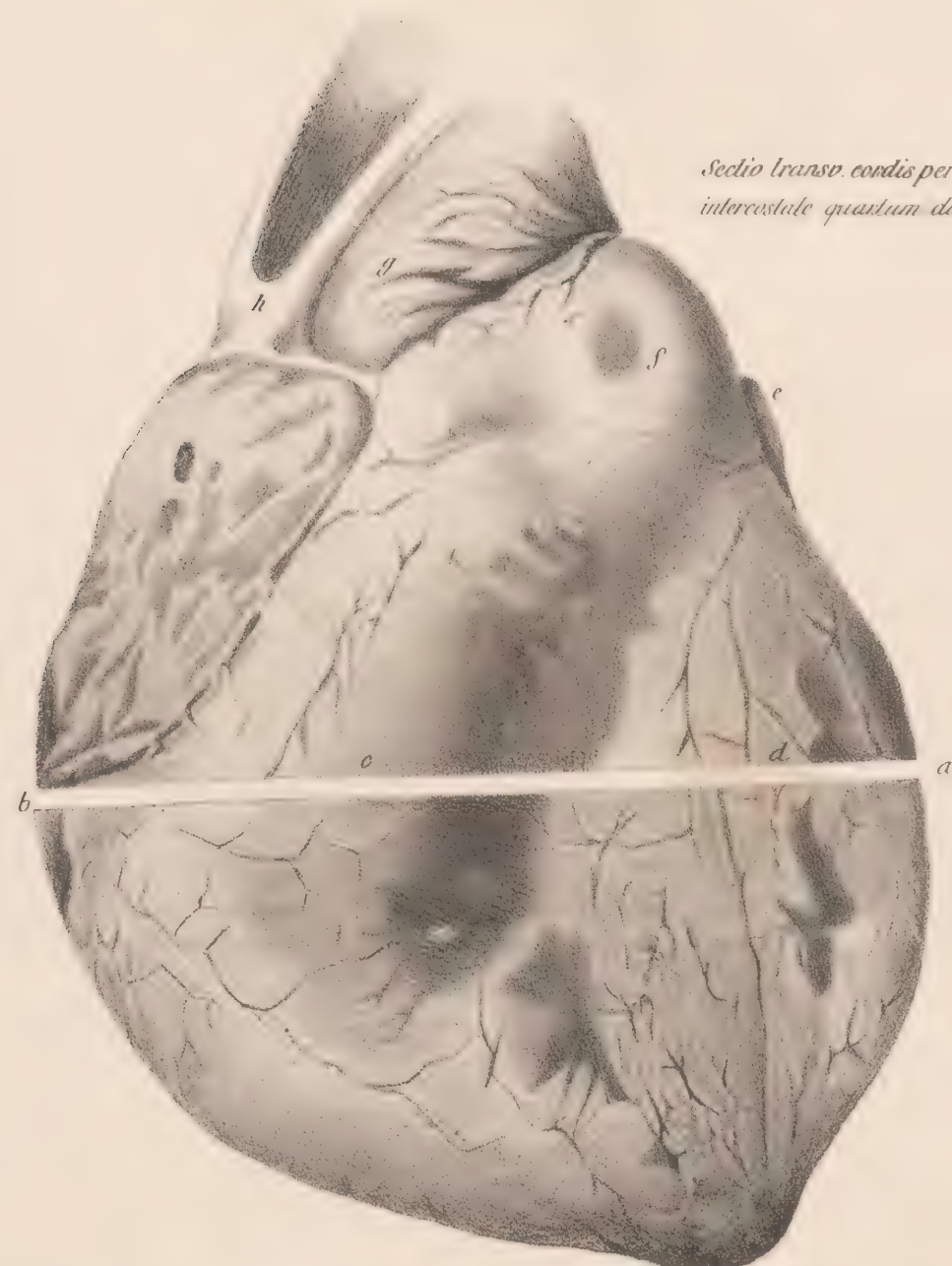

*Sectio transversa cordis per spatium
intercostale quartum ducta.*

Fig. 5.

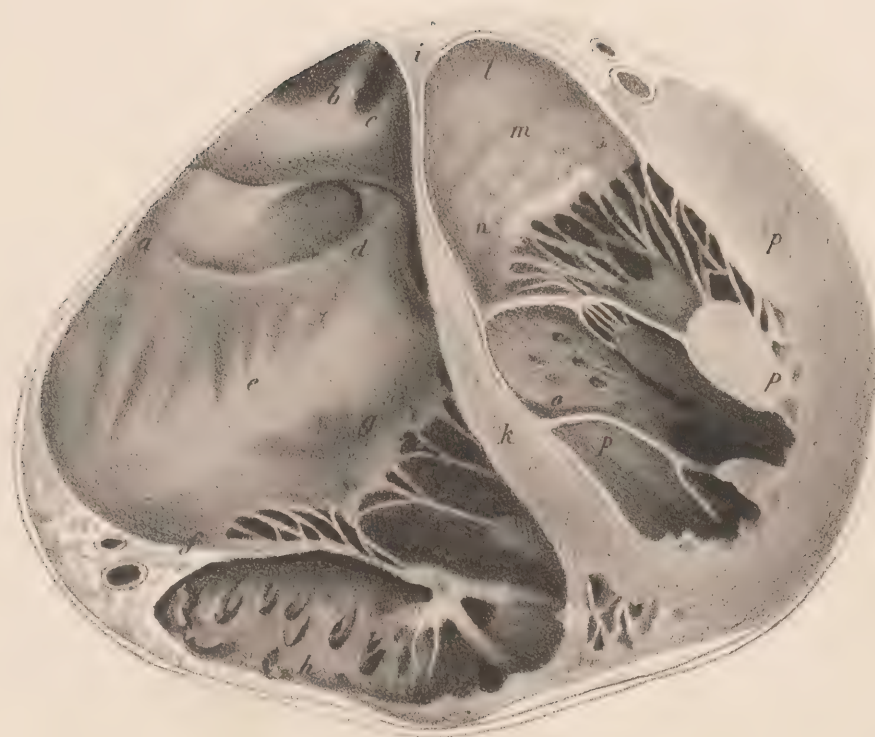

Fig. 6.

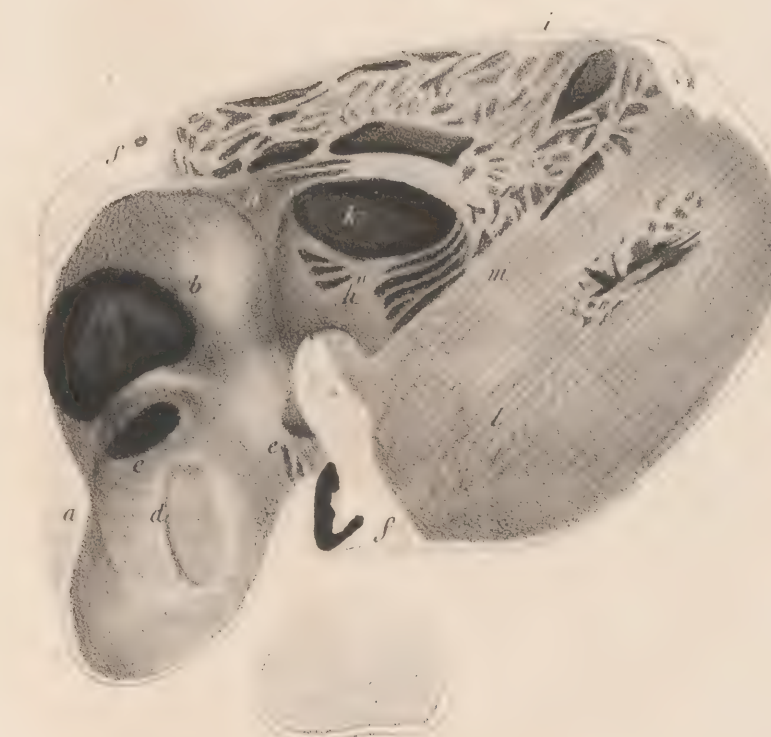

Fig. 6. a.



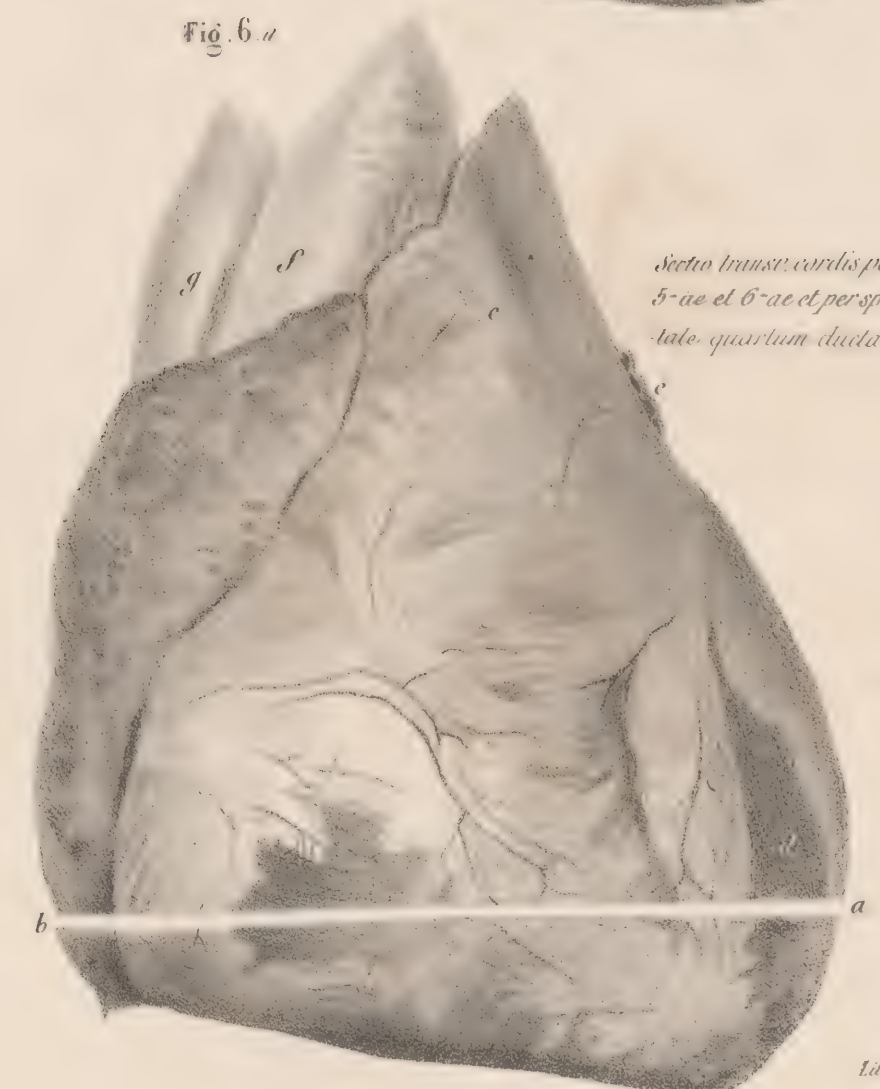

*Sectio transversa cordis per cartilagineam
costae 5-ae et 6-ae et per spatium intercos-
tale quartum ducta.*

Fig. 1.



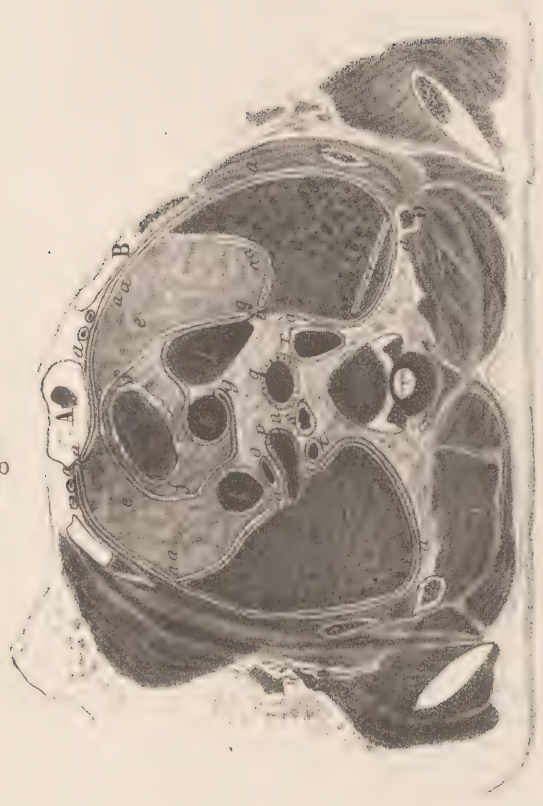

Fig. 2.

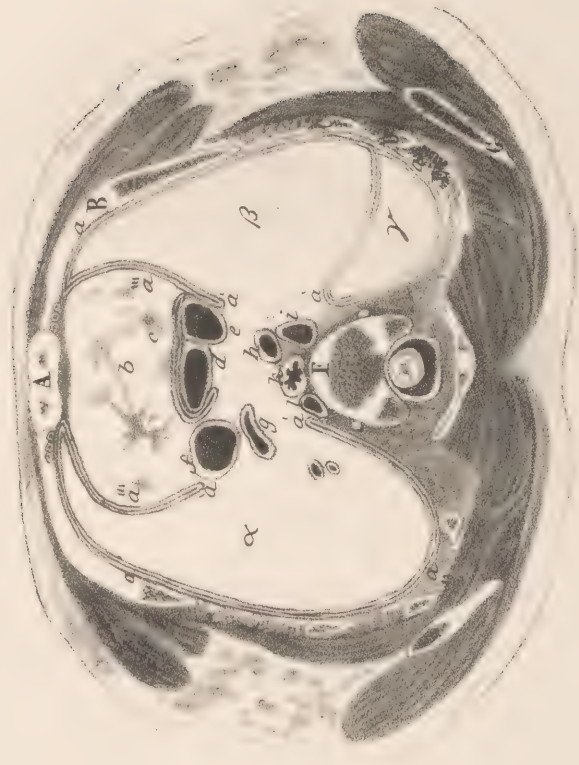

Fig. 3.



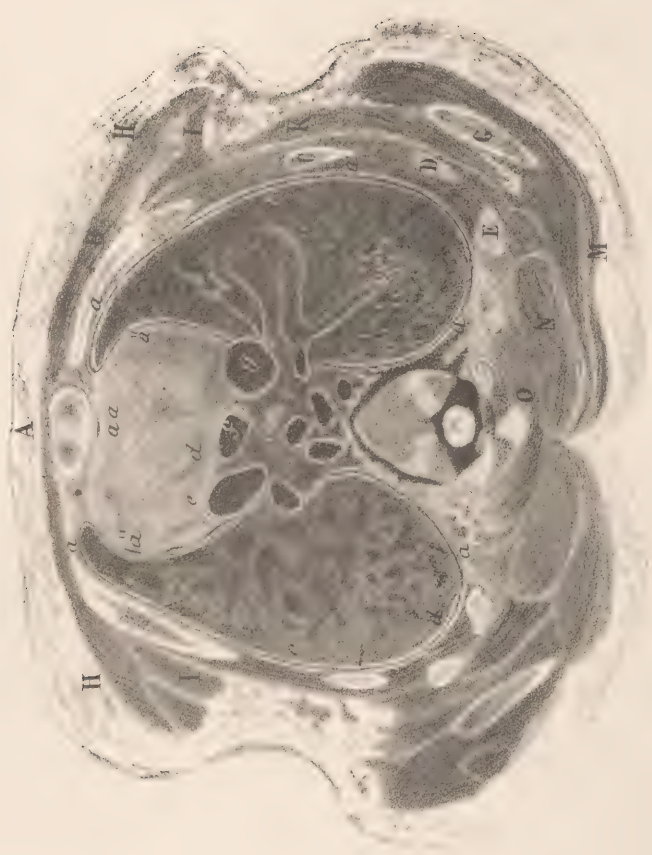

Fig. 4.

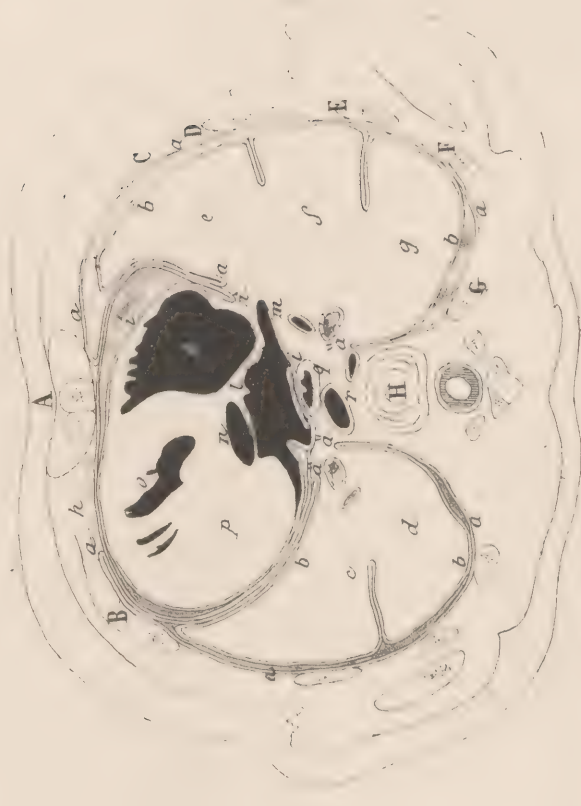

Fig. 5.

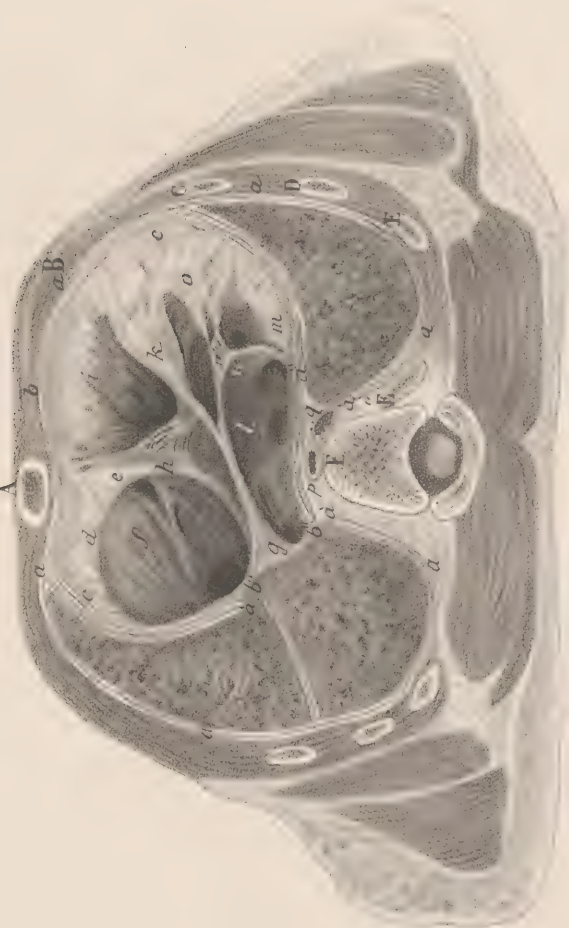

Fig. 6.



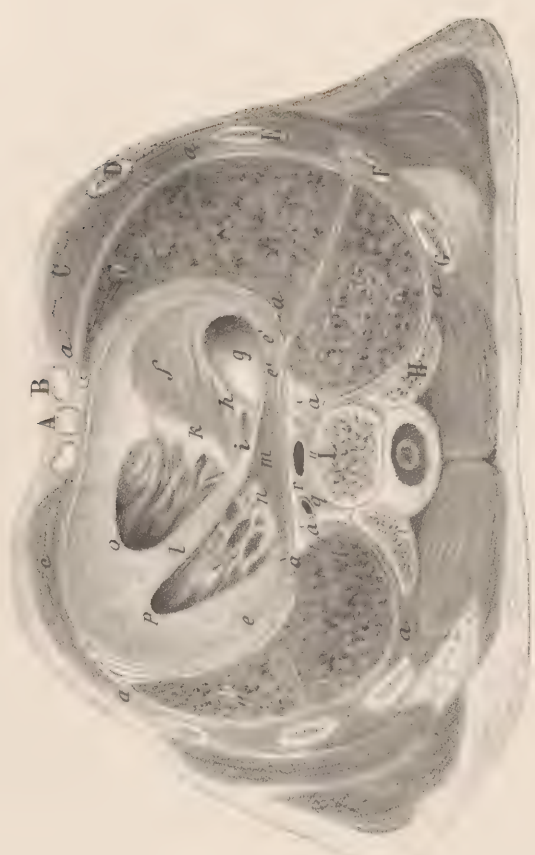

Fig. 7.

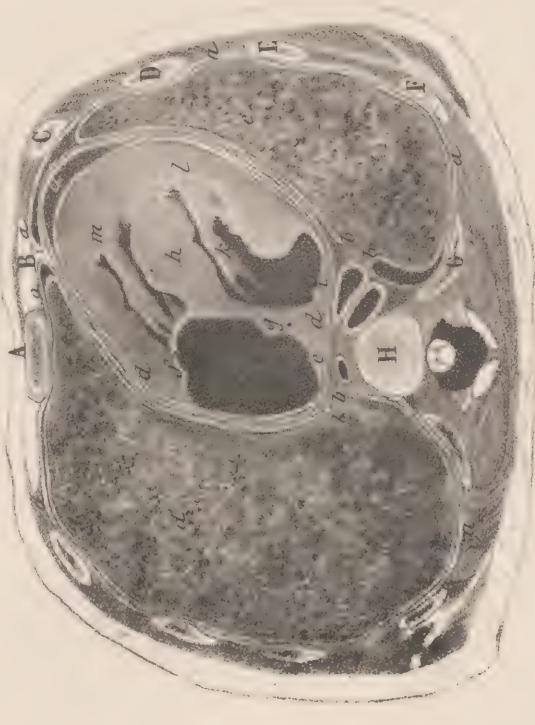

Fig. 8.



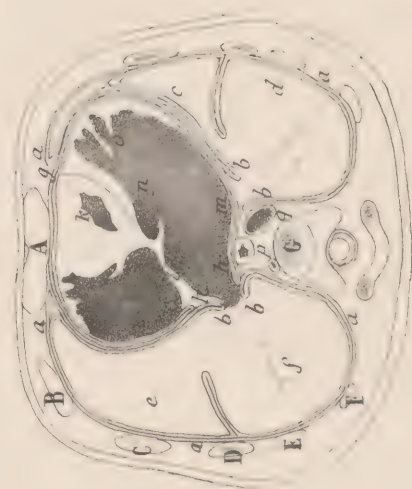

Fig. 11.



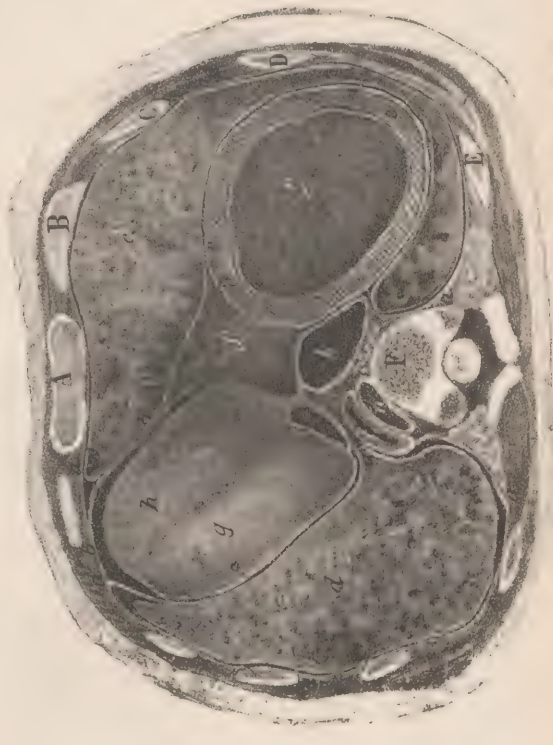

Fig. 12.

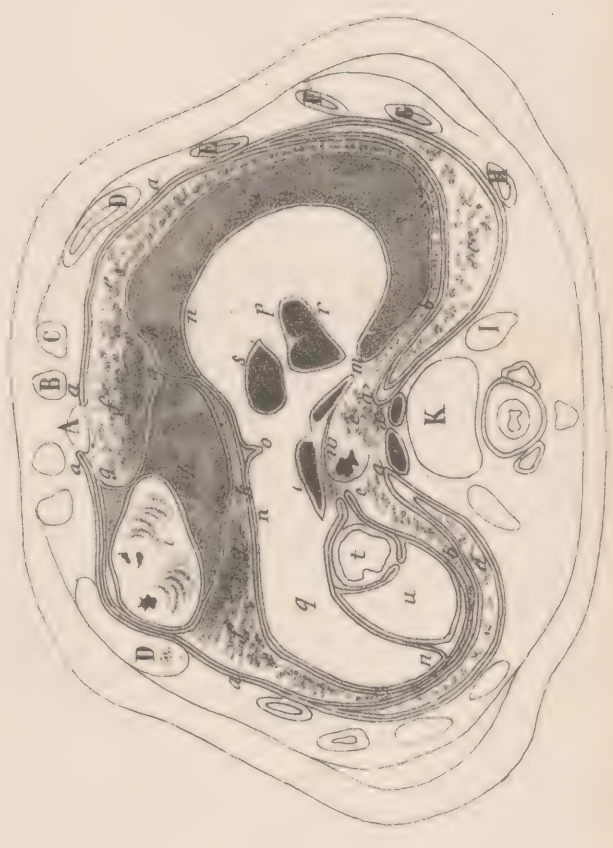

Fig. 9.

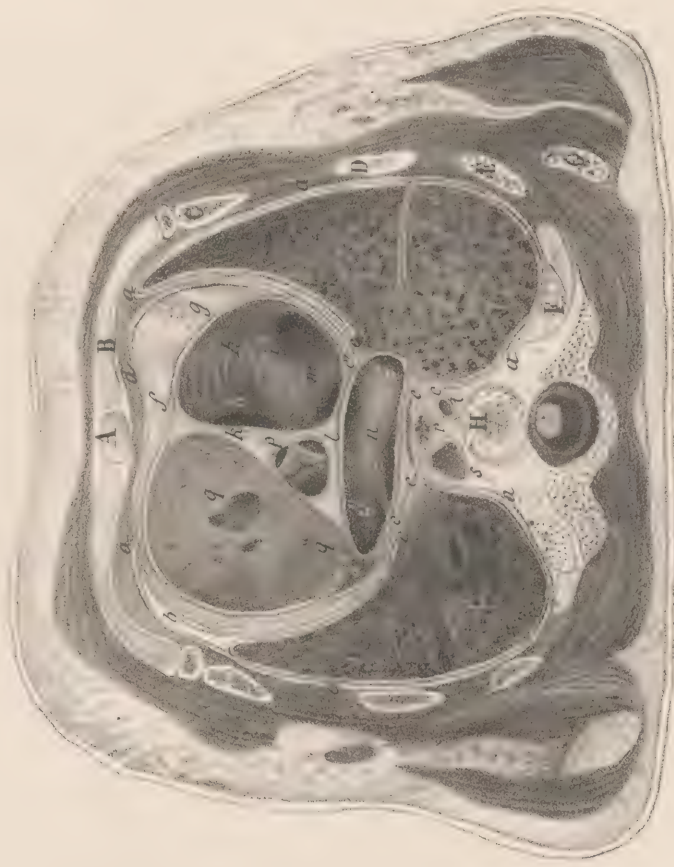

Fig. 10.



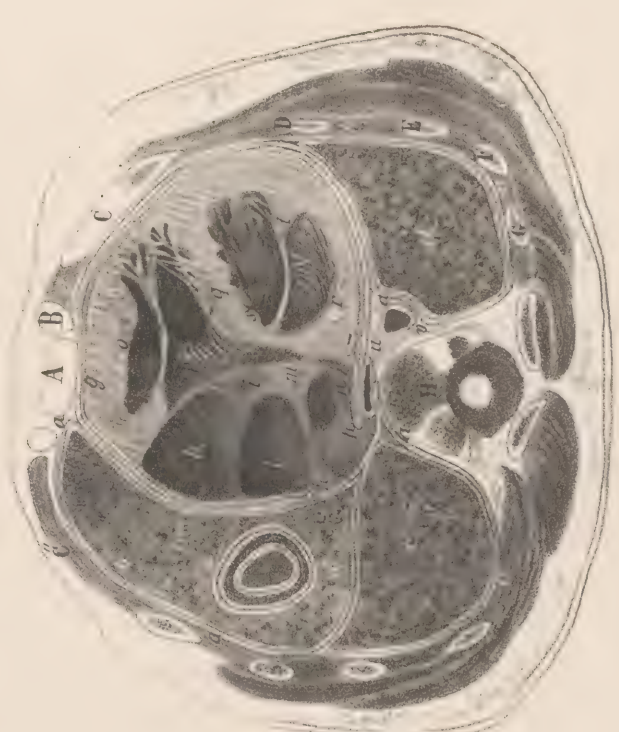

Fig. 1

Fasc. 2. TAB 22.



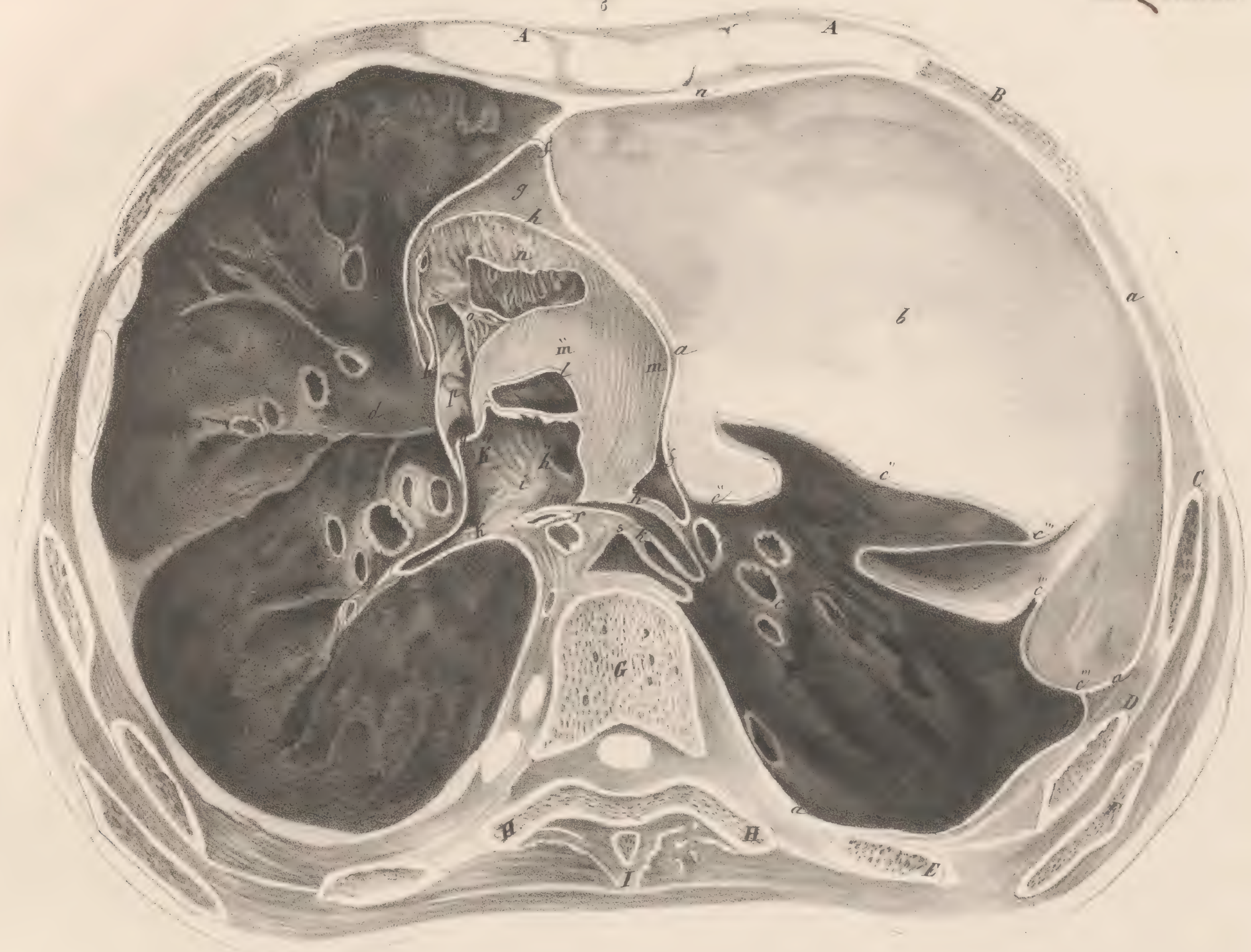

Fig. 2.



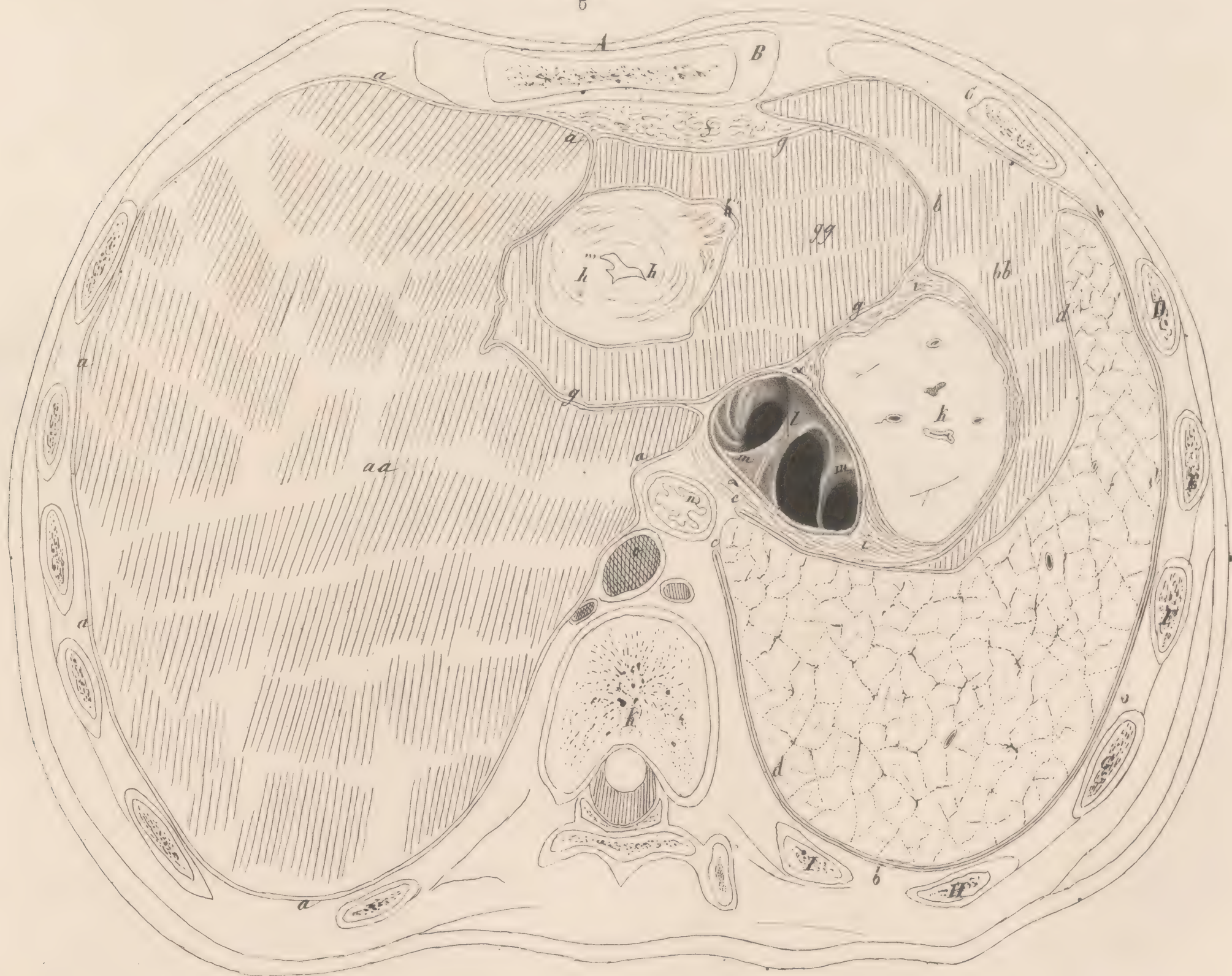

Fig. 1.



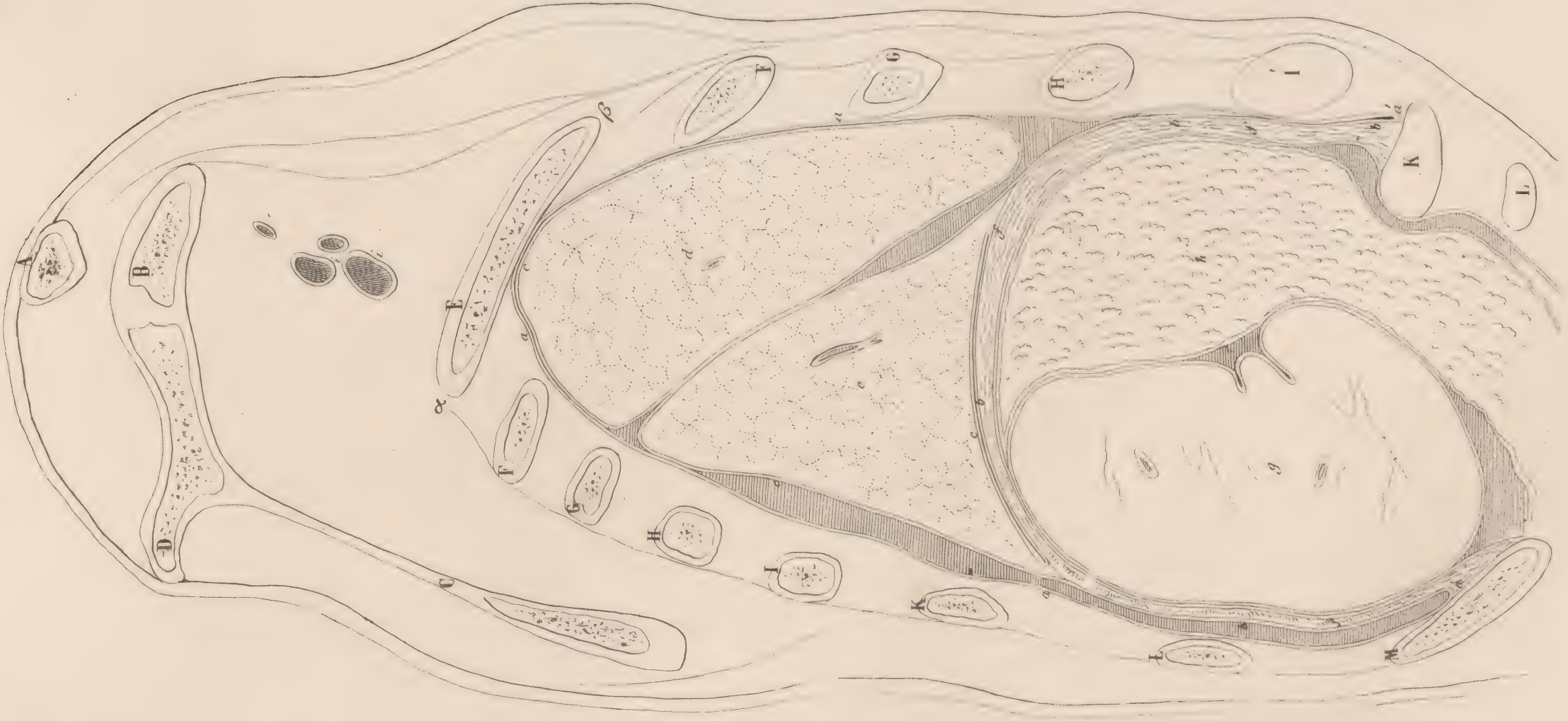

Fig. 2.

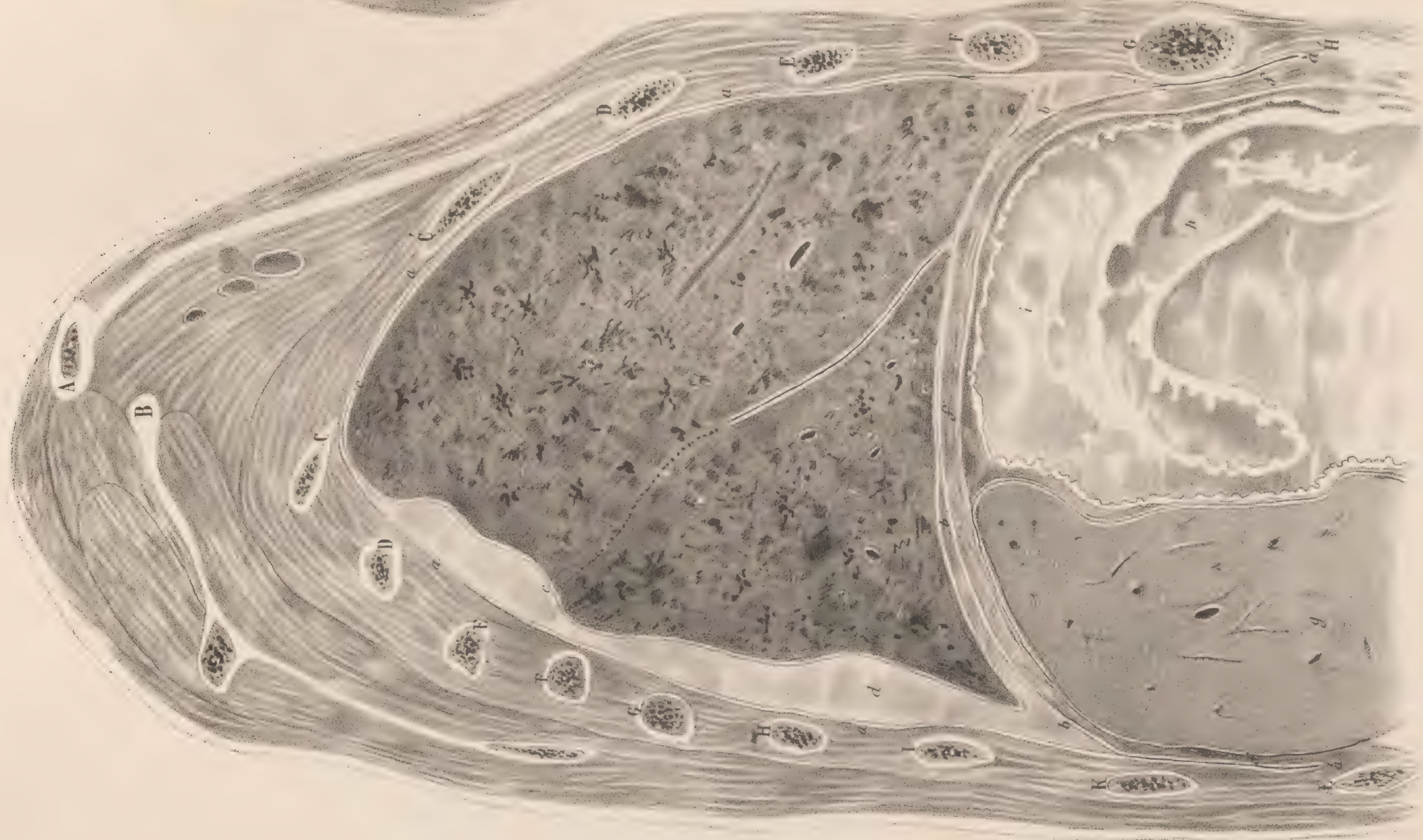

Fig. 3.

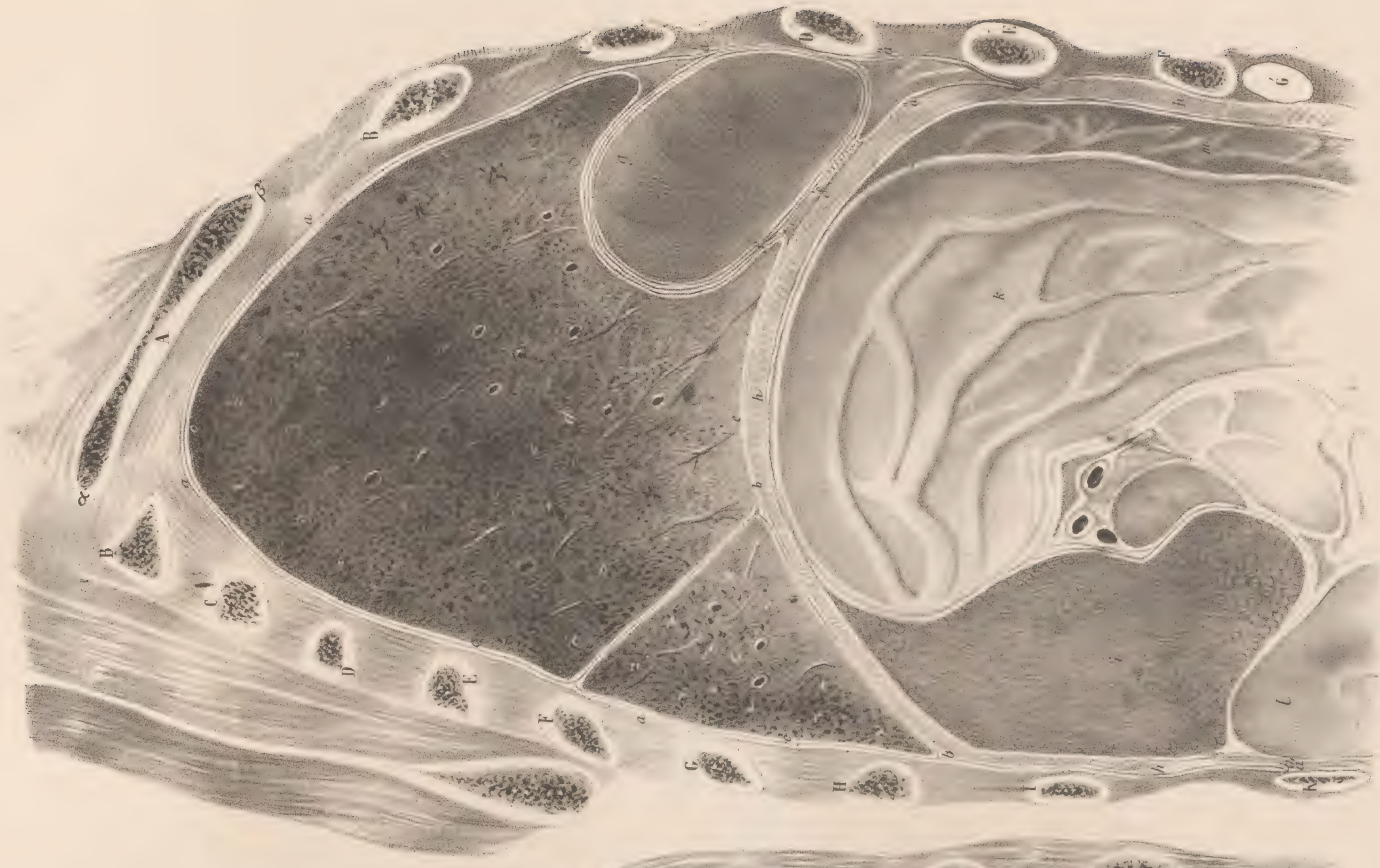

Fig. 2.

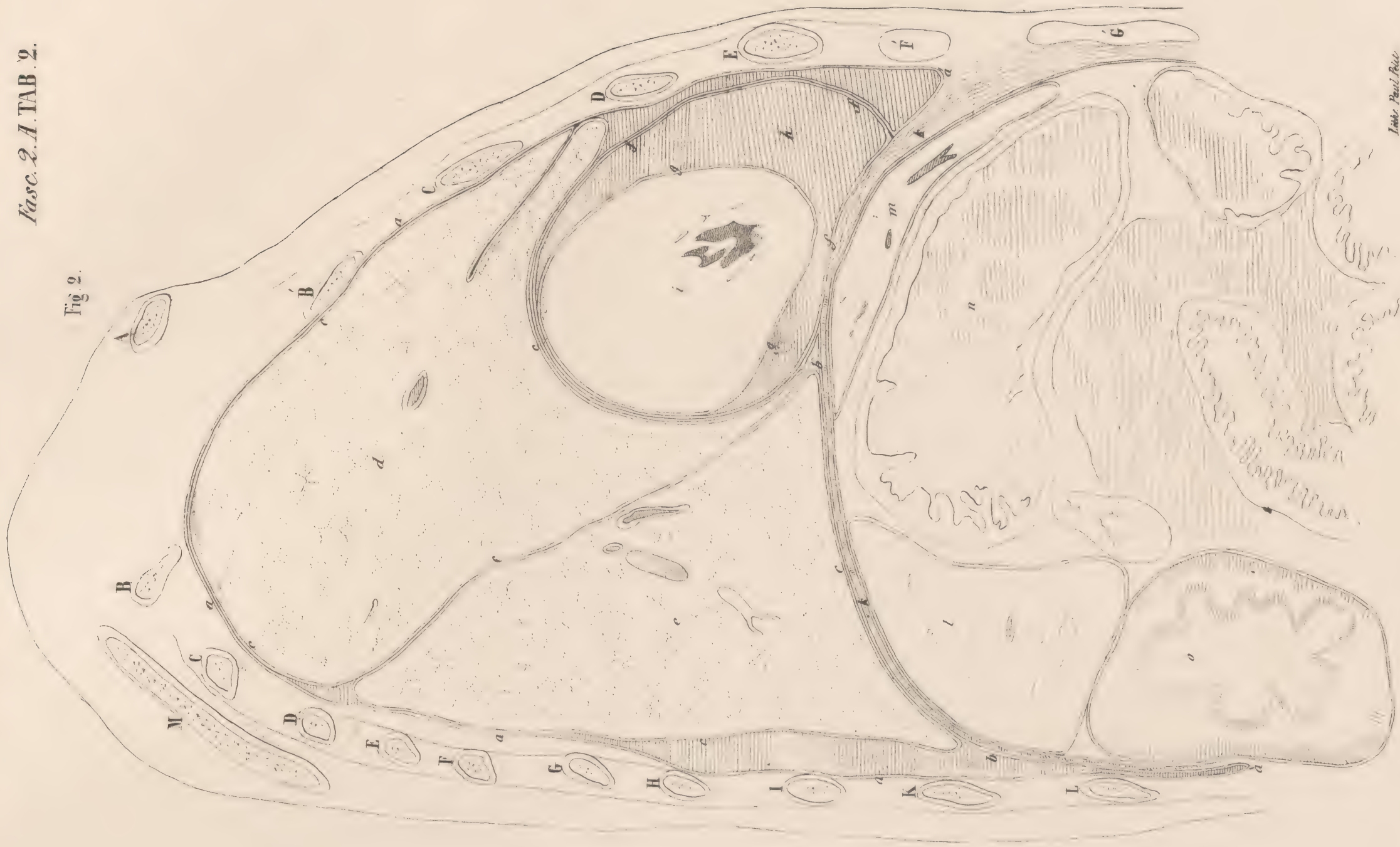

Table Paul Rice

Fig. 1.



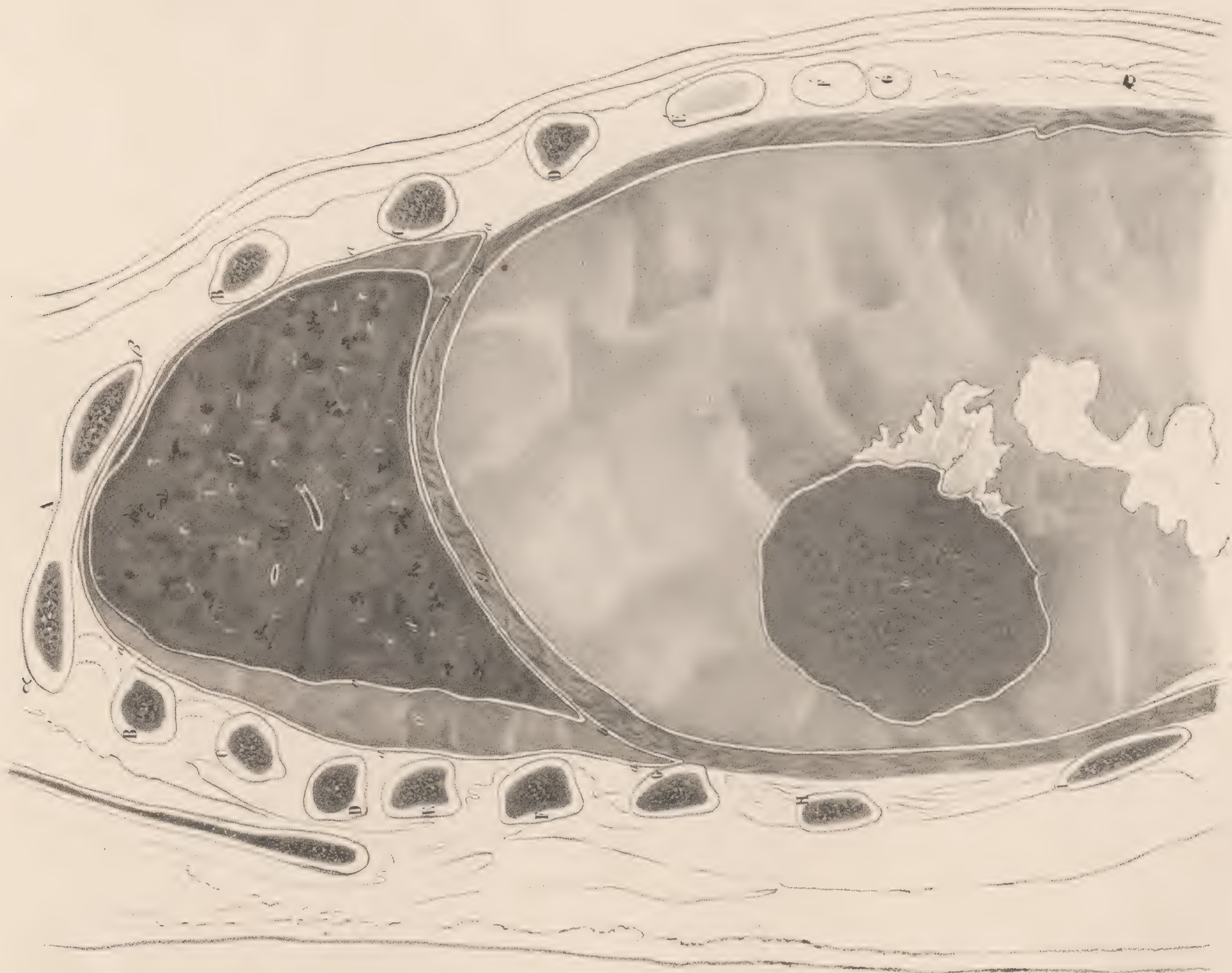

S. Mac. (1901)

Fig. 1.



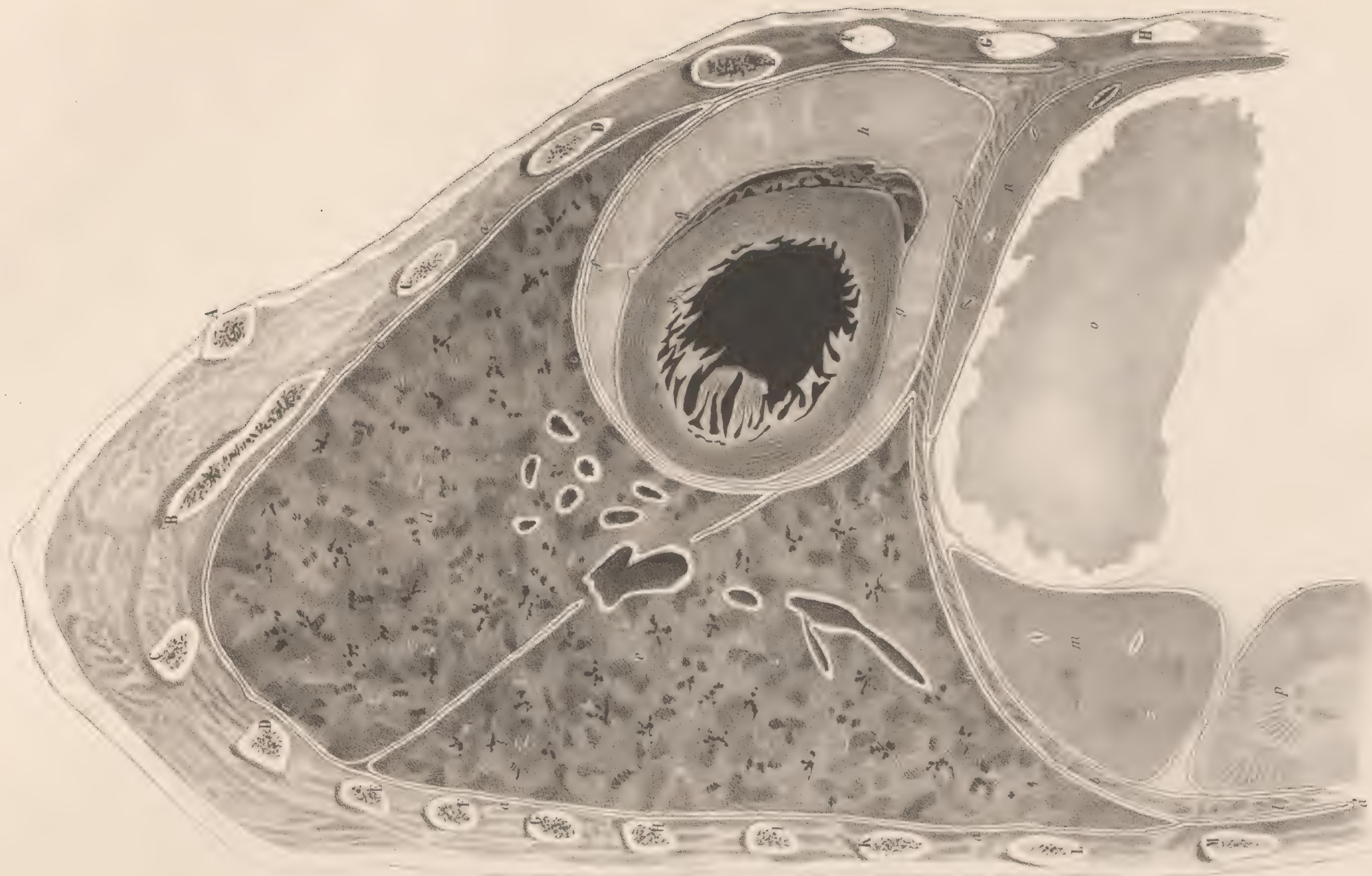

Cell. Pond Pond.

Fig. 2.



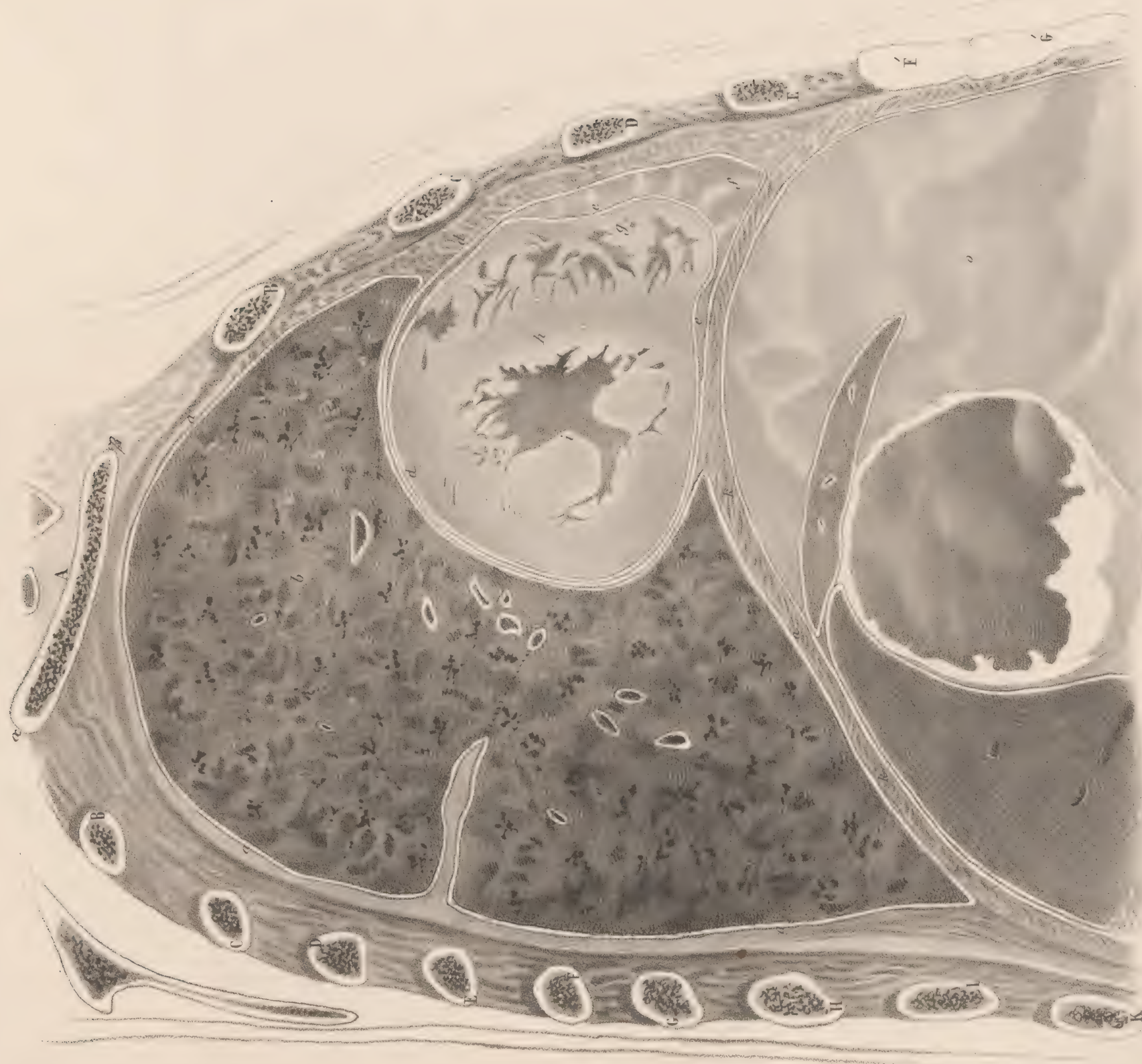

S. Martini in hyp. del.

Fig. 1.



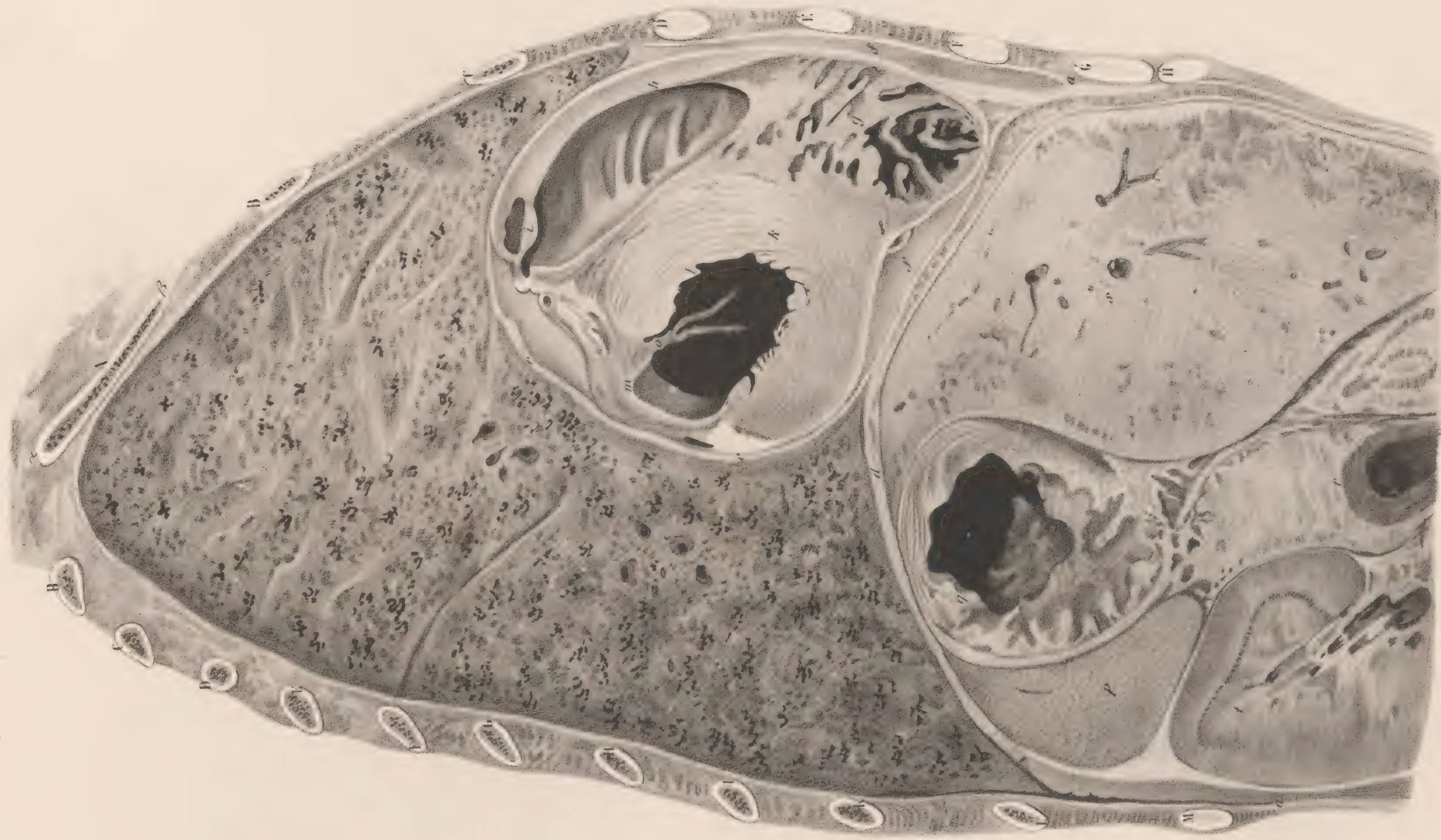

S. Mordueff in lap. ed.

Fig. 2.



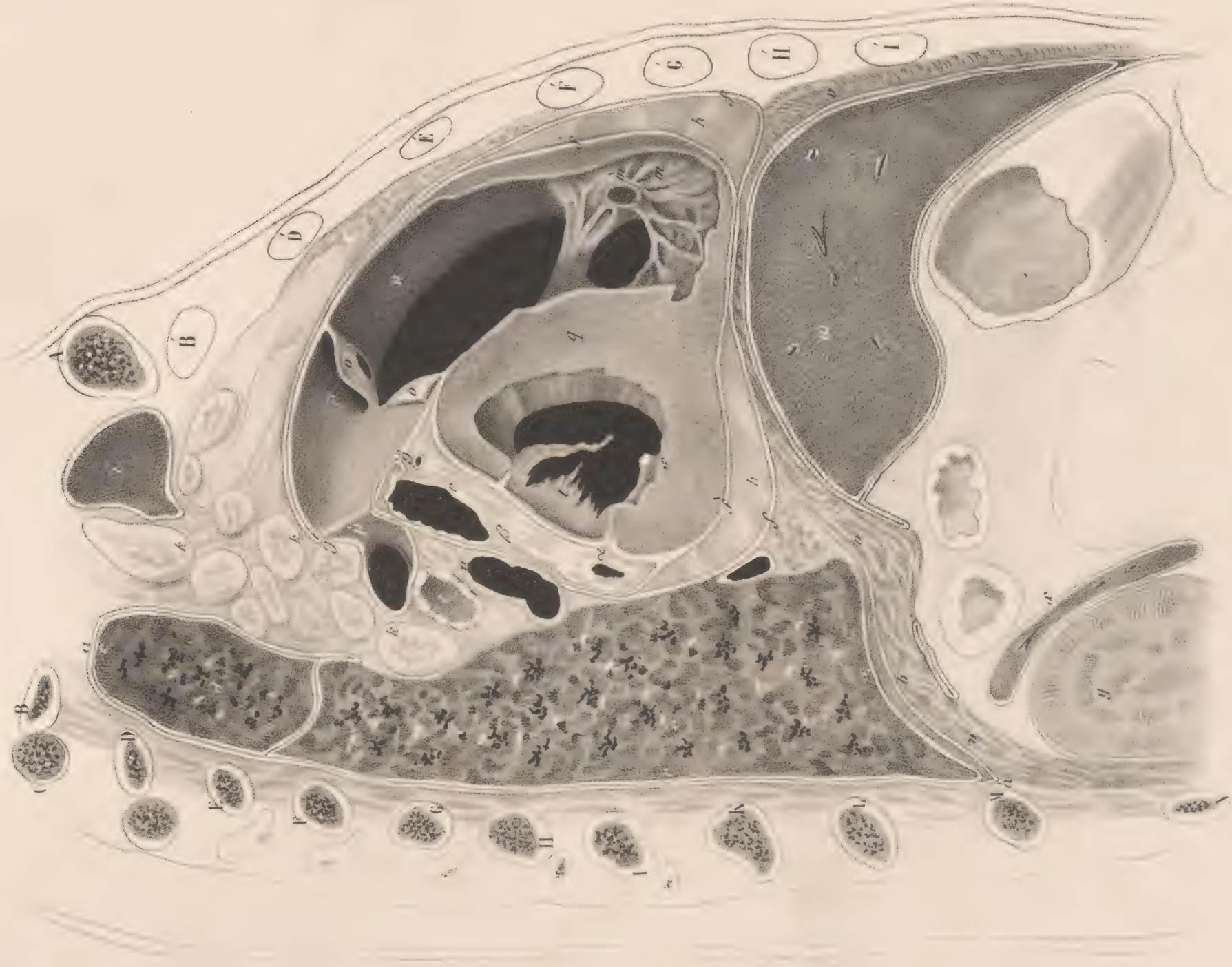

11th. Paul Bell.

Fig. 2.



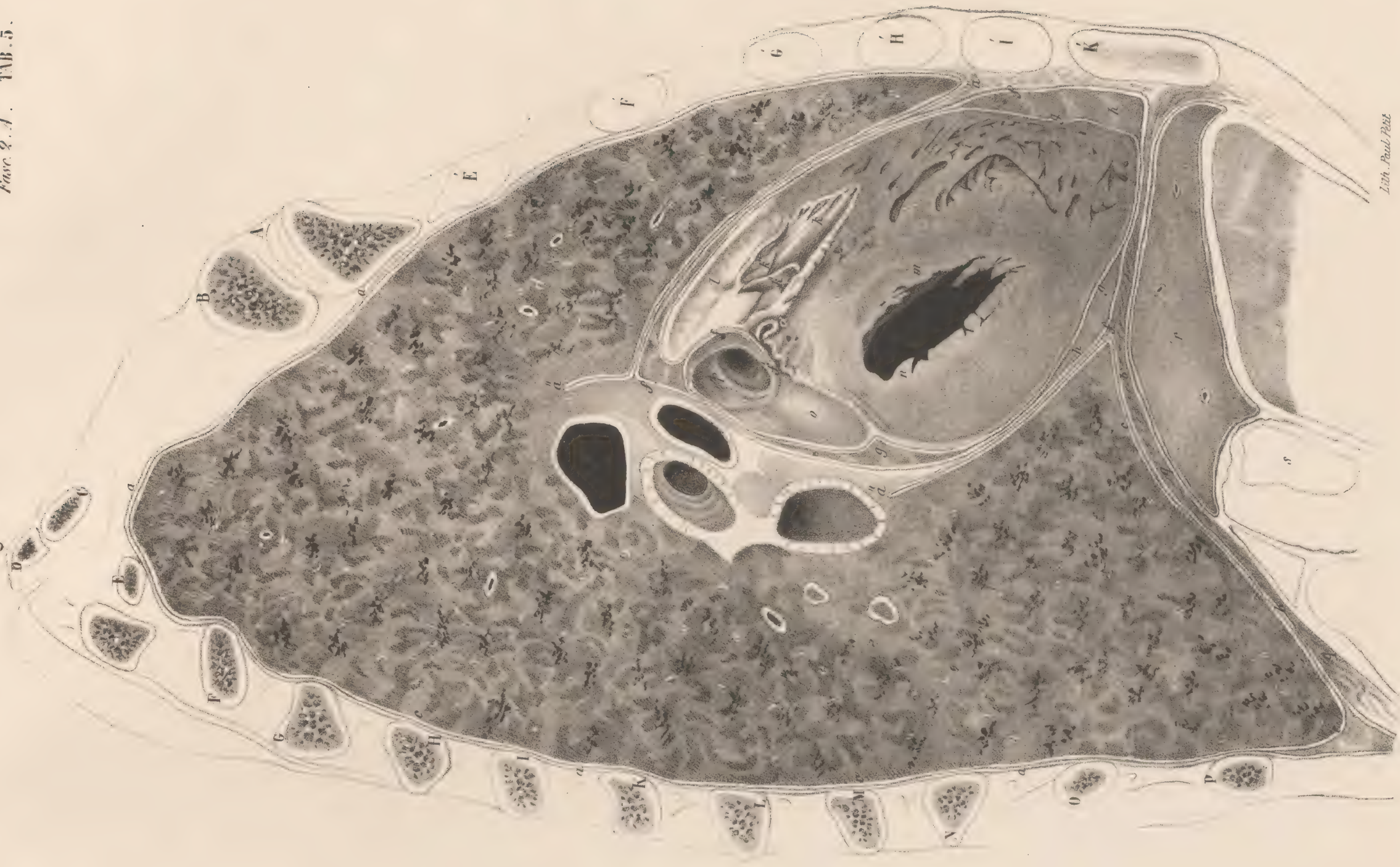

Lith. Paul. 1882

Fig. 1.



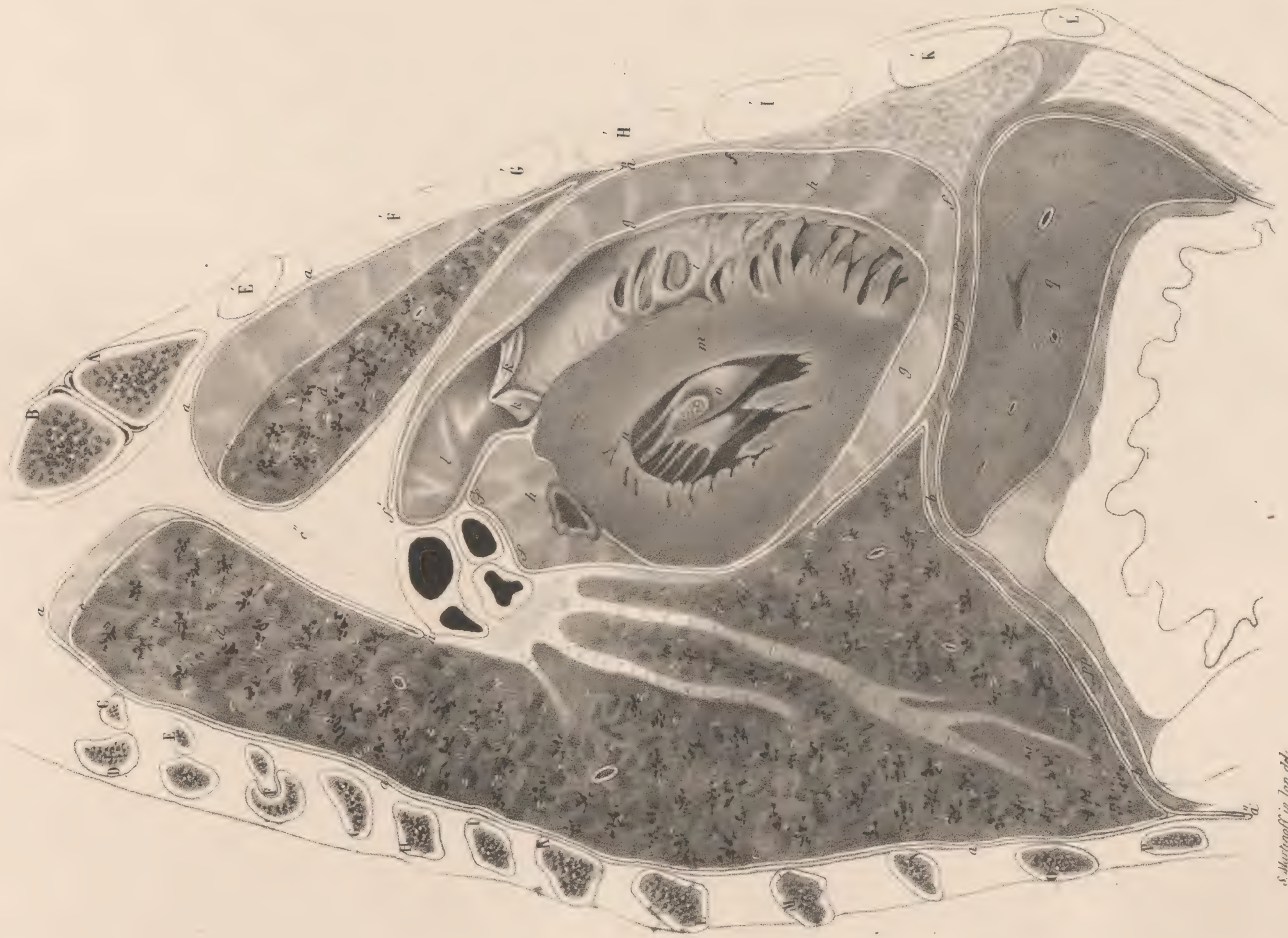

S. Murchison in lap. del.



Fig. 1.



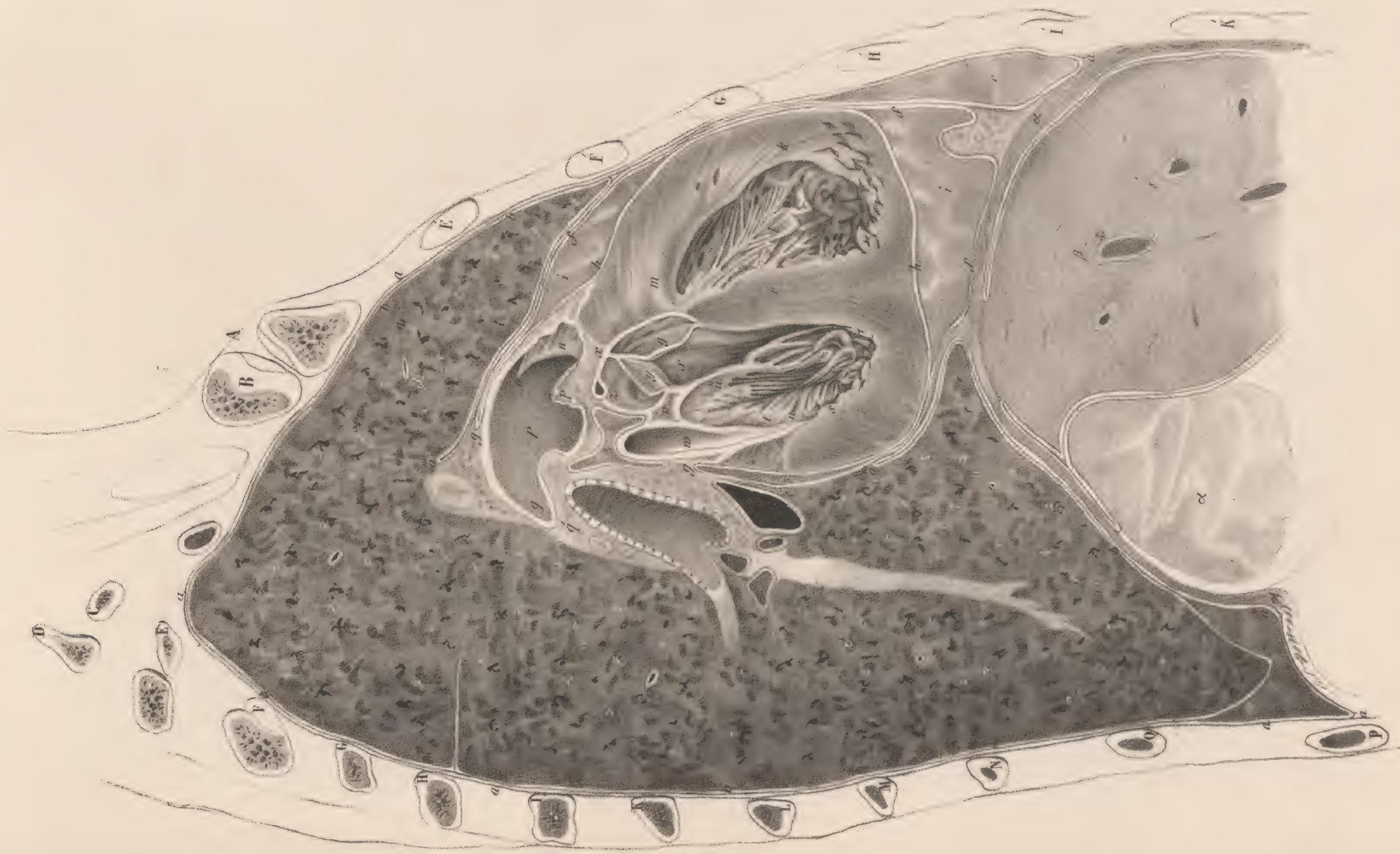

Fig.

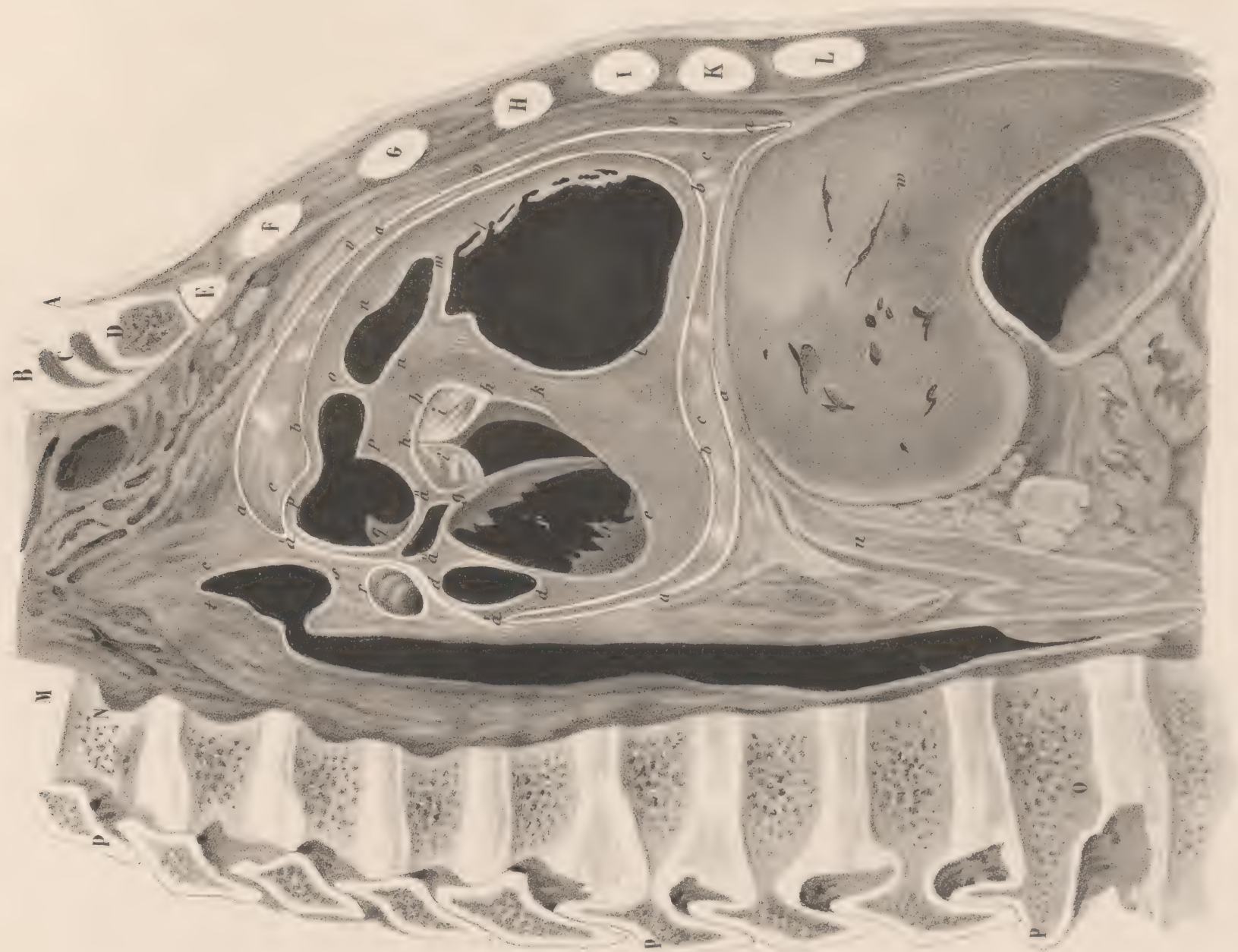

fig. 3.

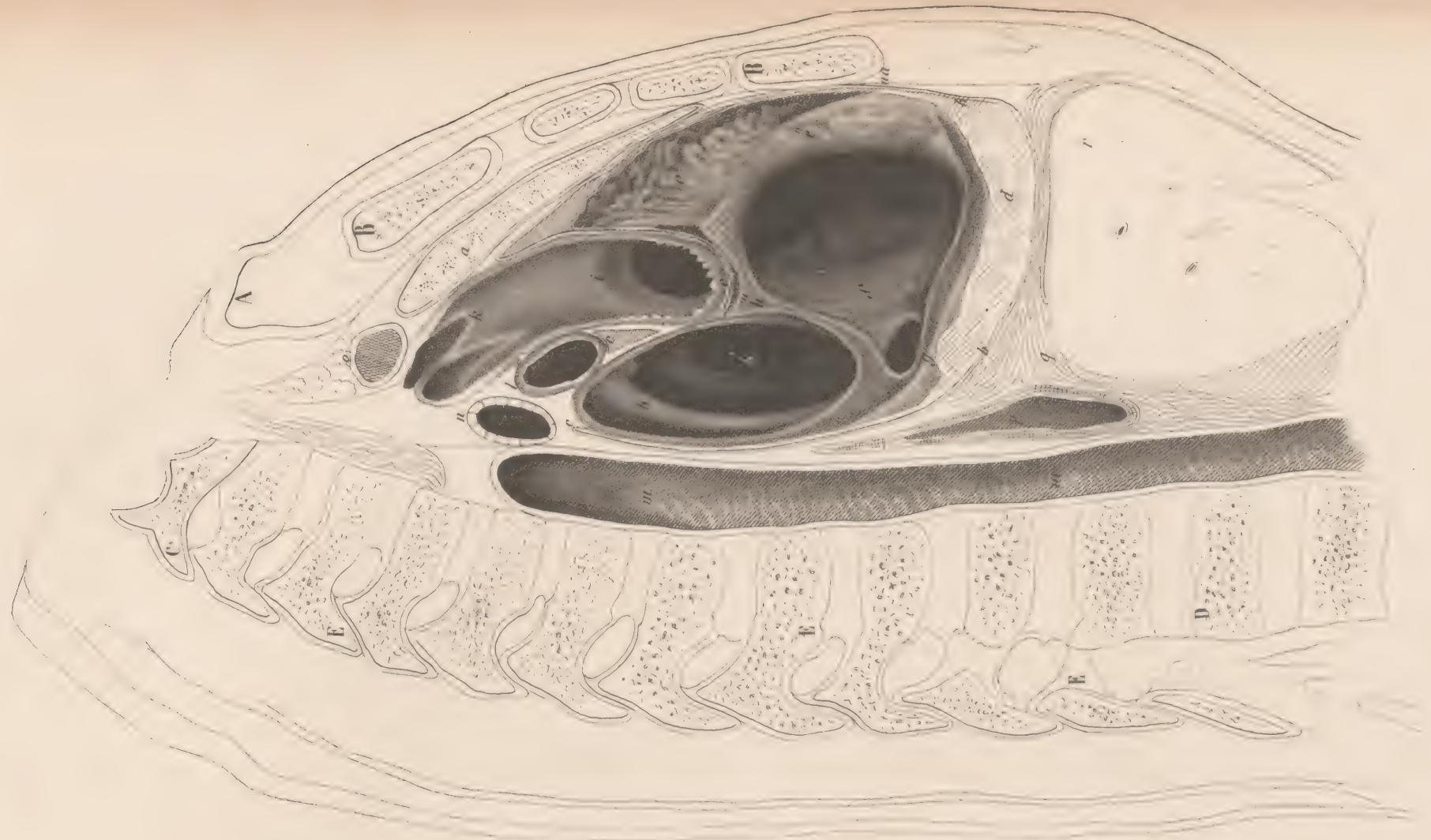

Fig. 1.

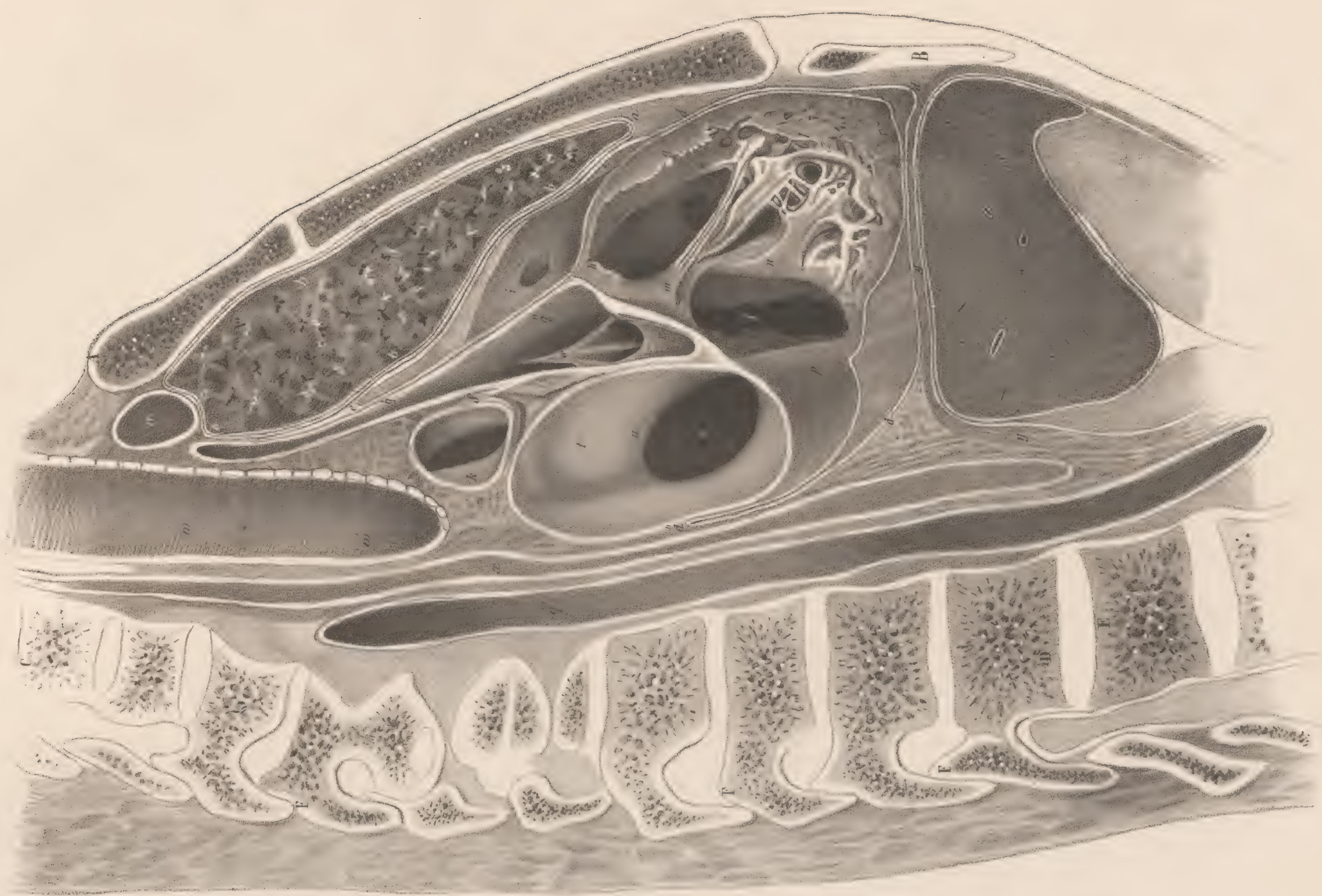

Fig. 2.

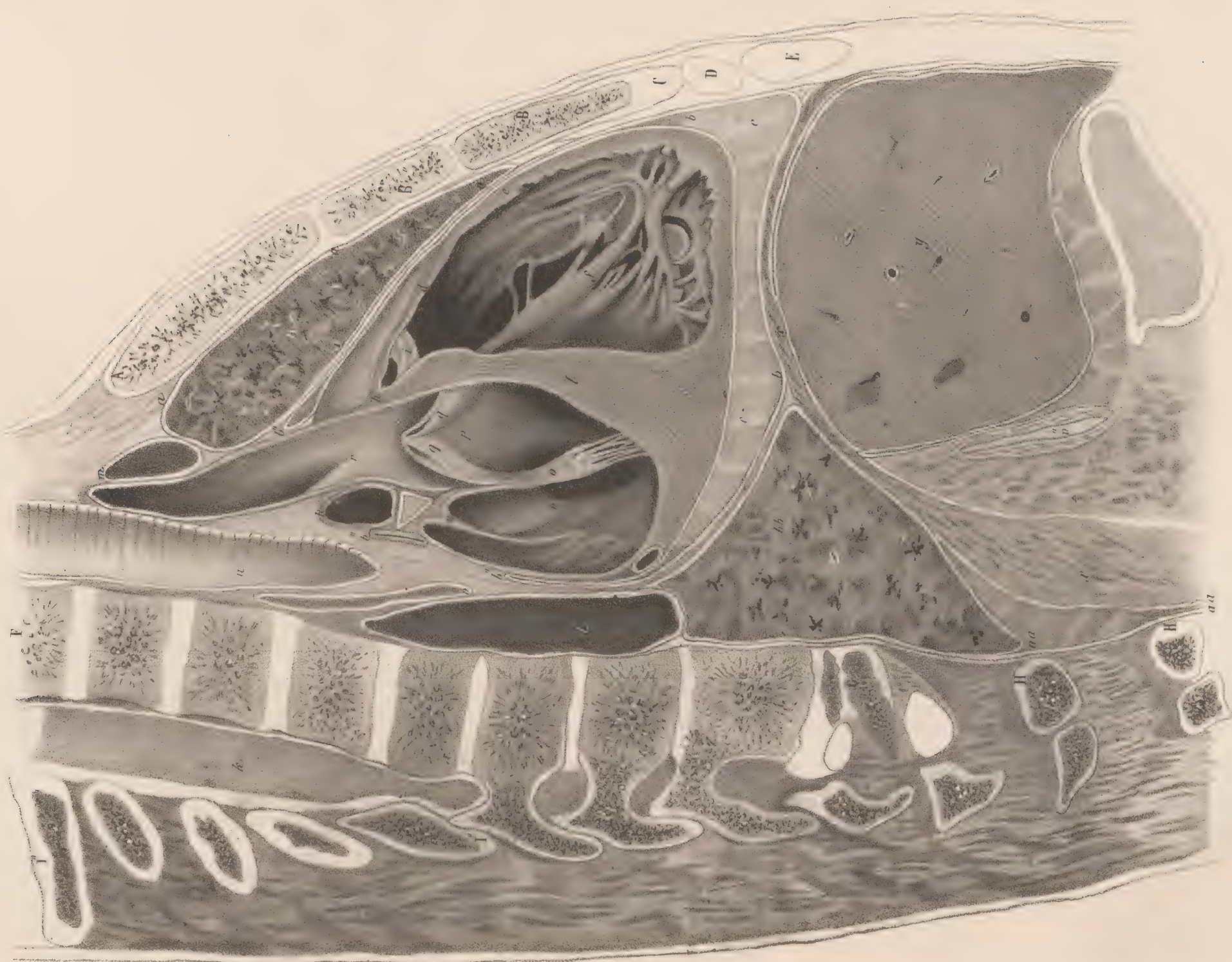

Fig. 1.



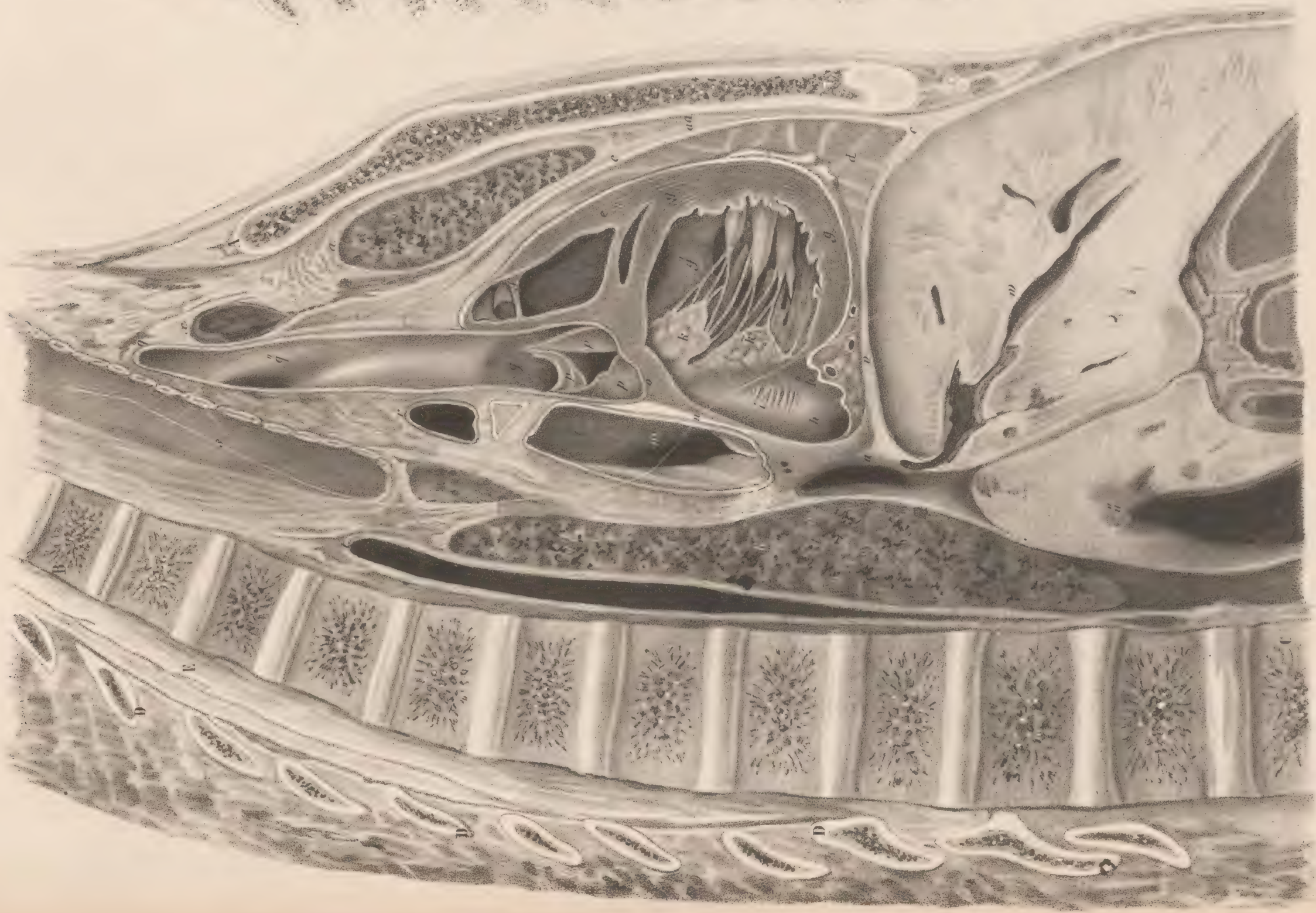

Fig. 2.



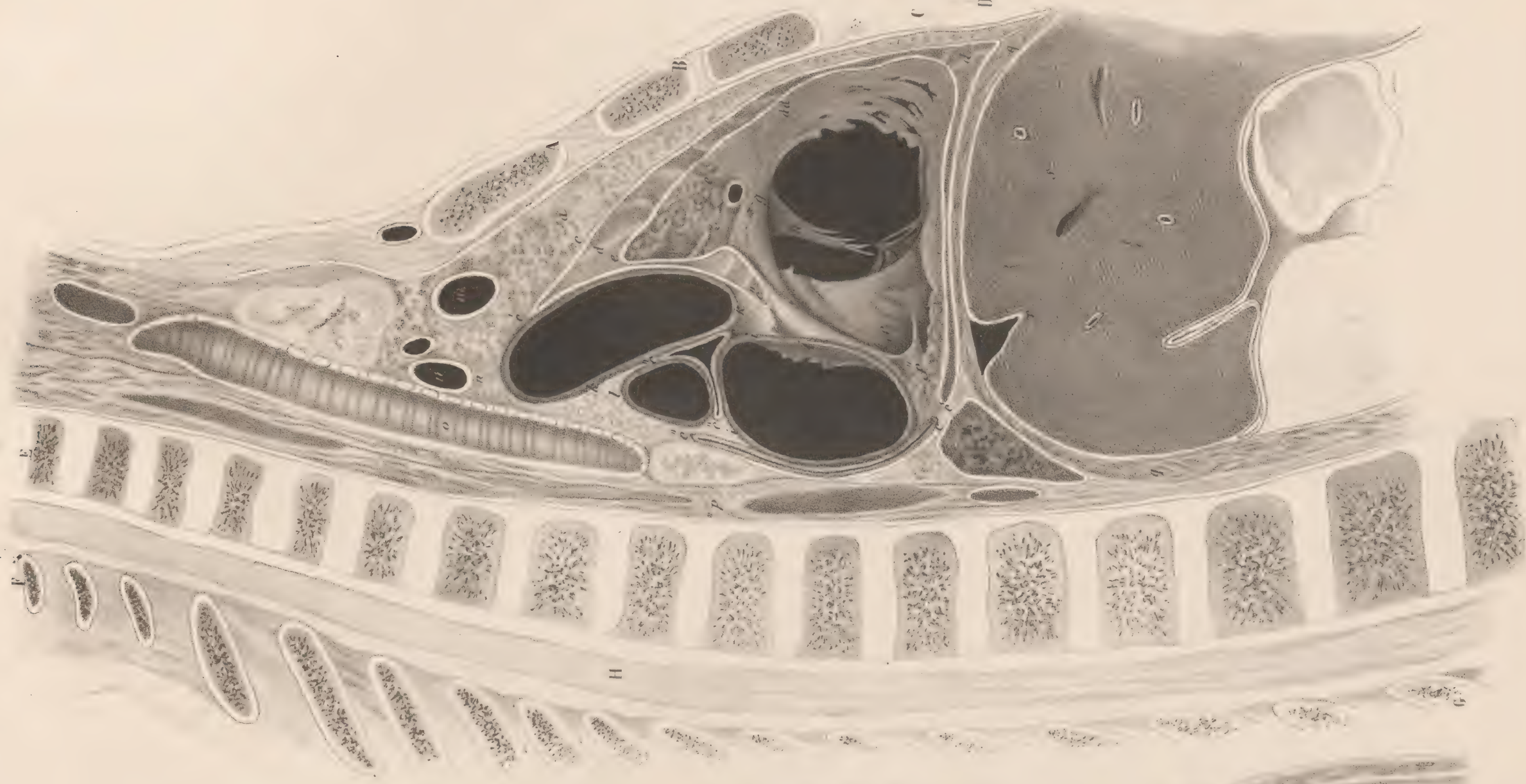

Fig. 3.

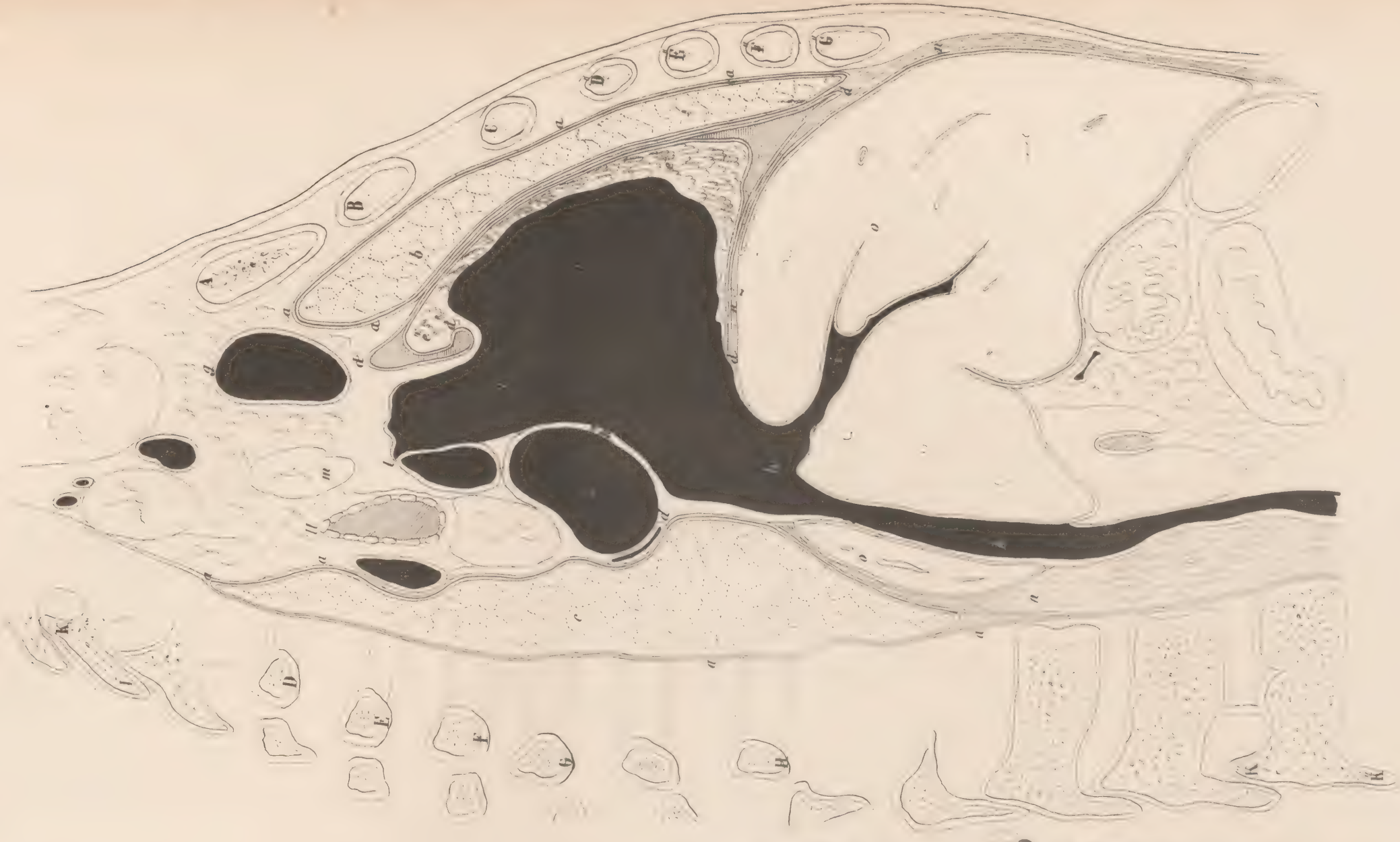

Fig. 1.

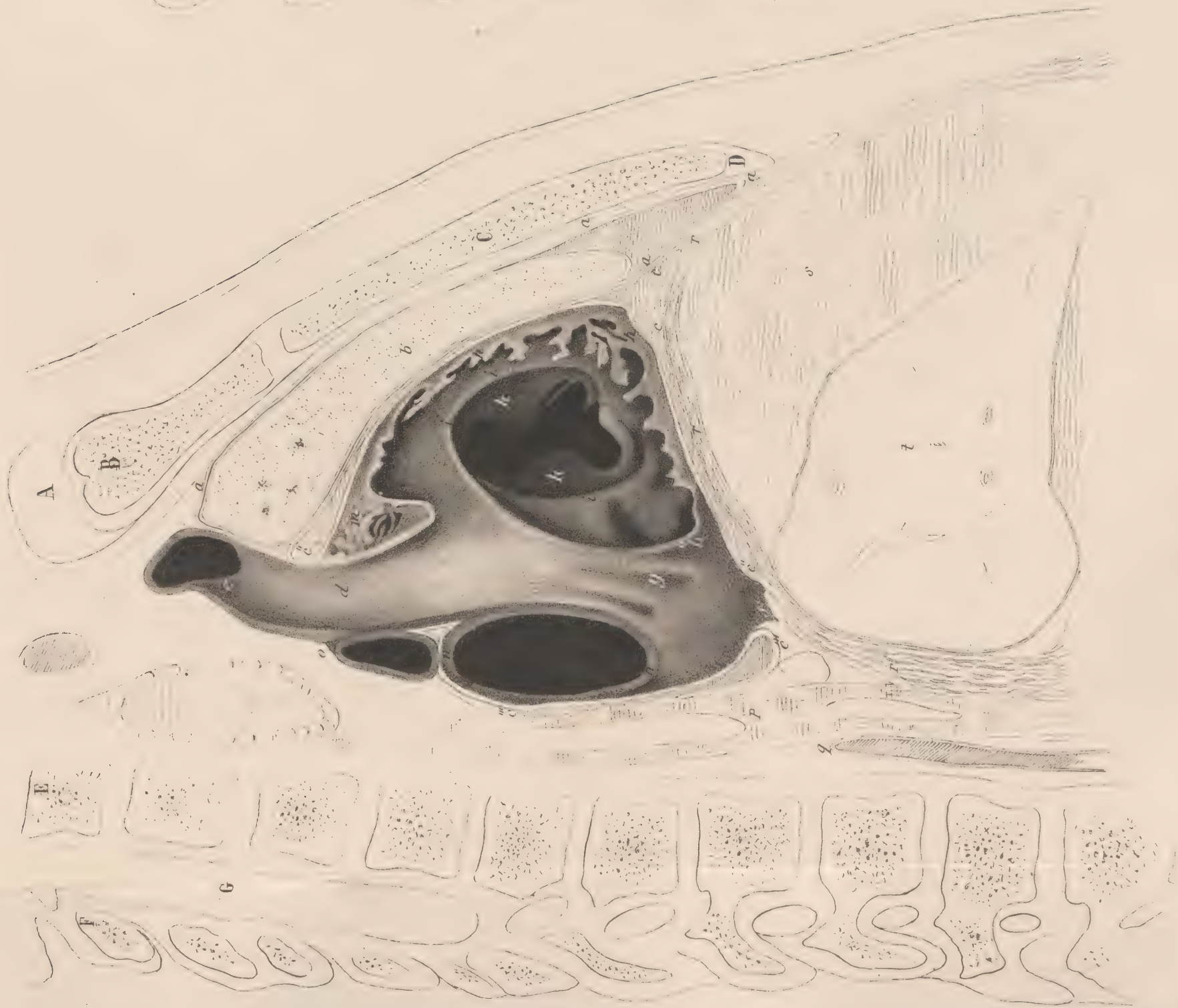

Fig. 2.



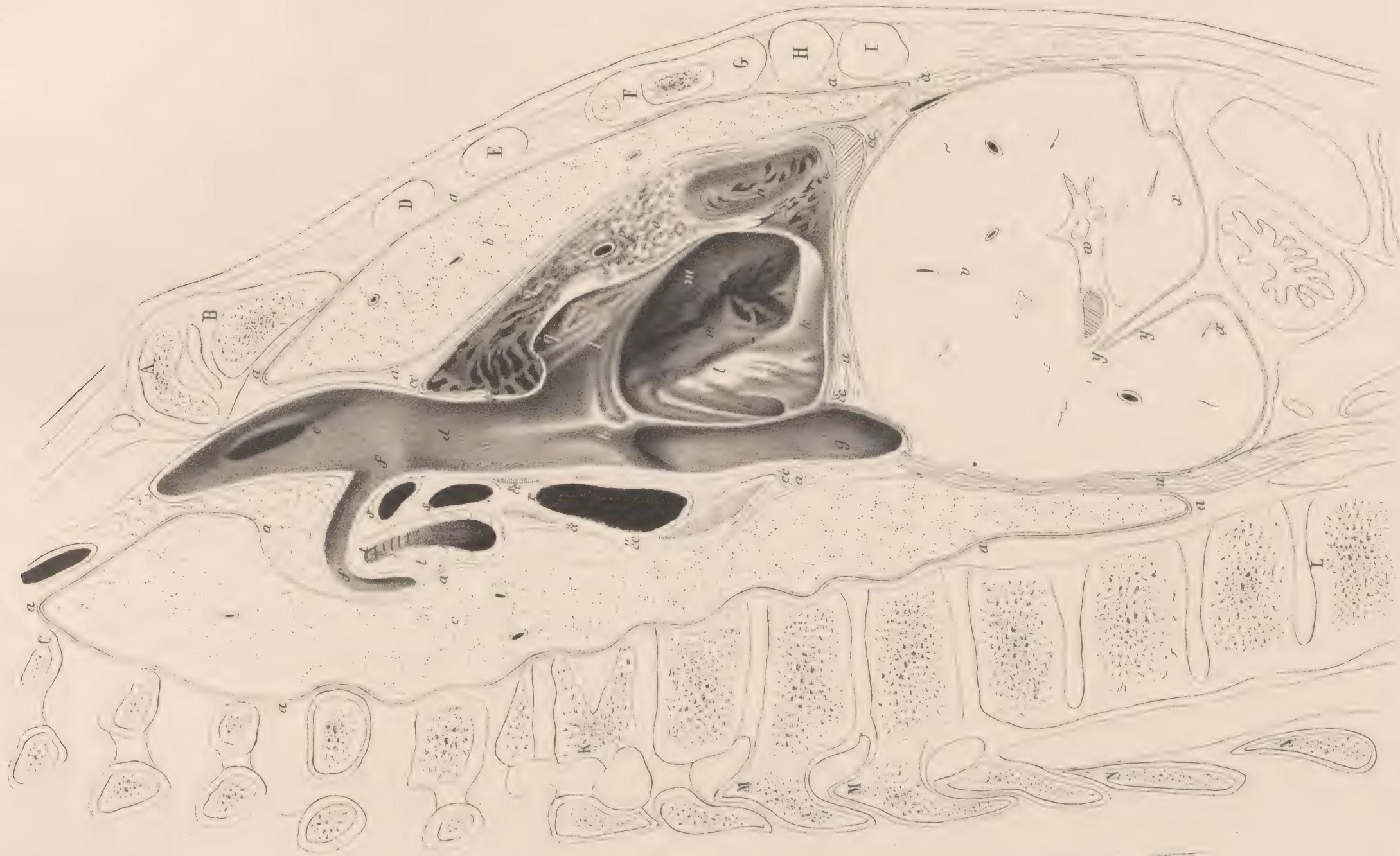

Fig. 3.

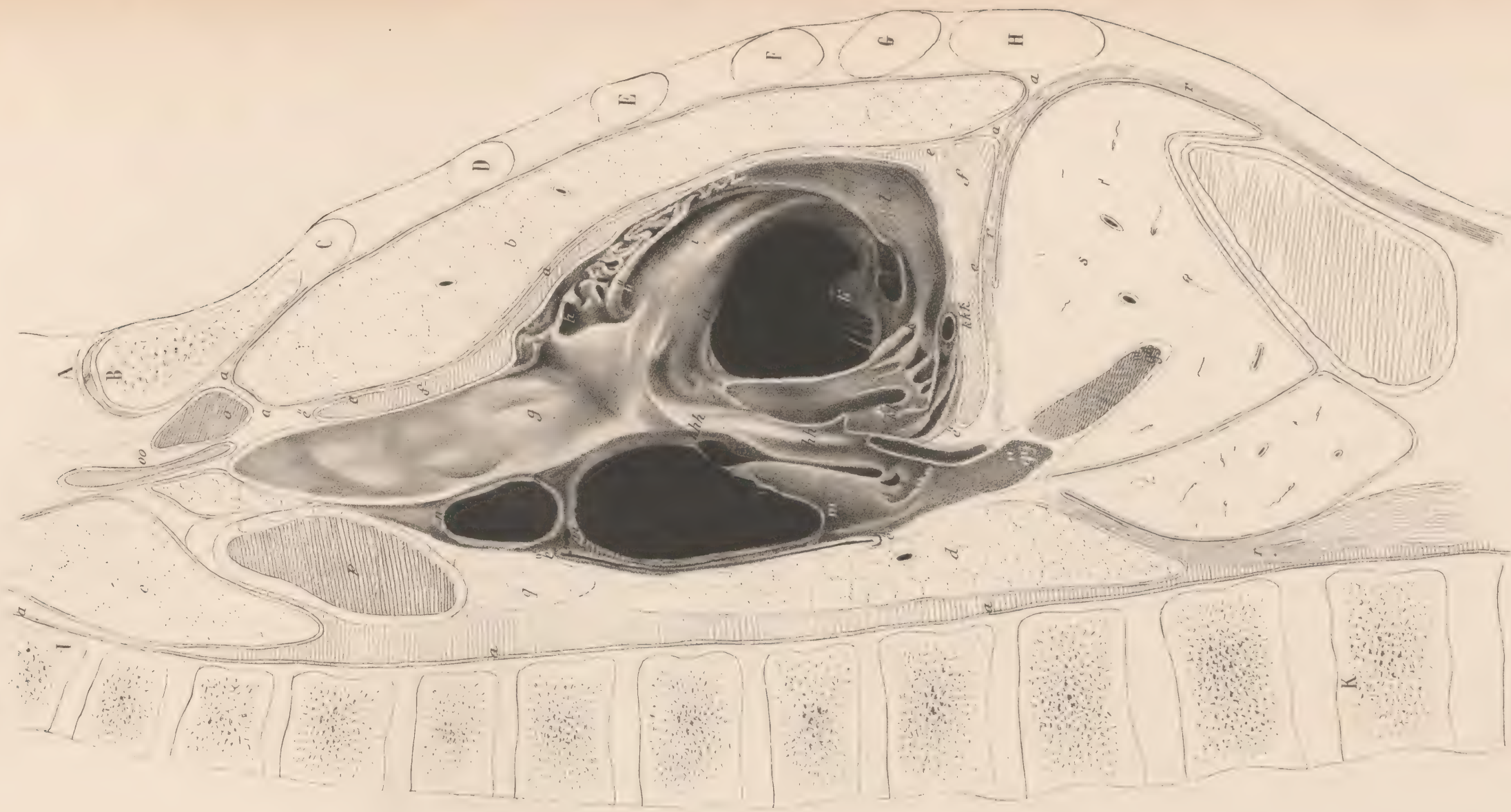

Fig. 1.

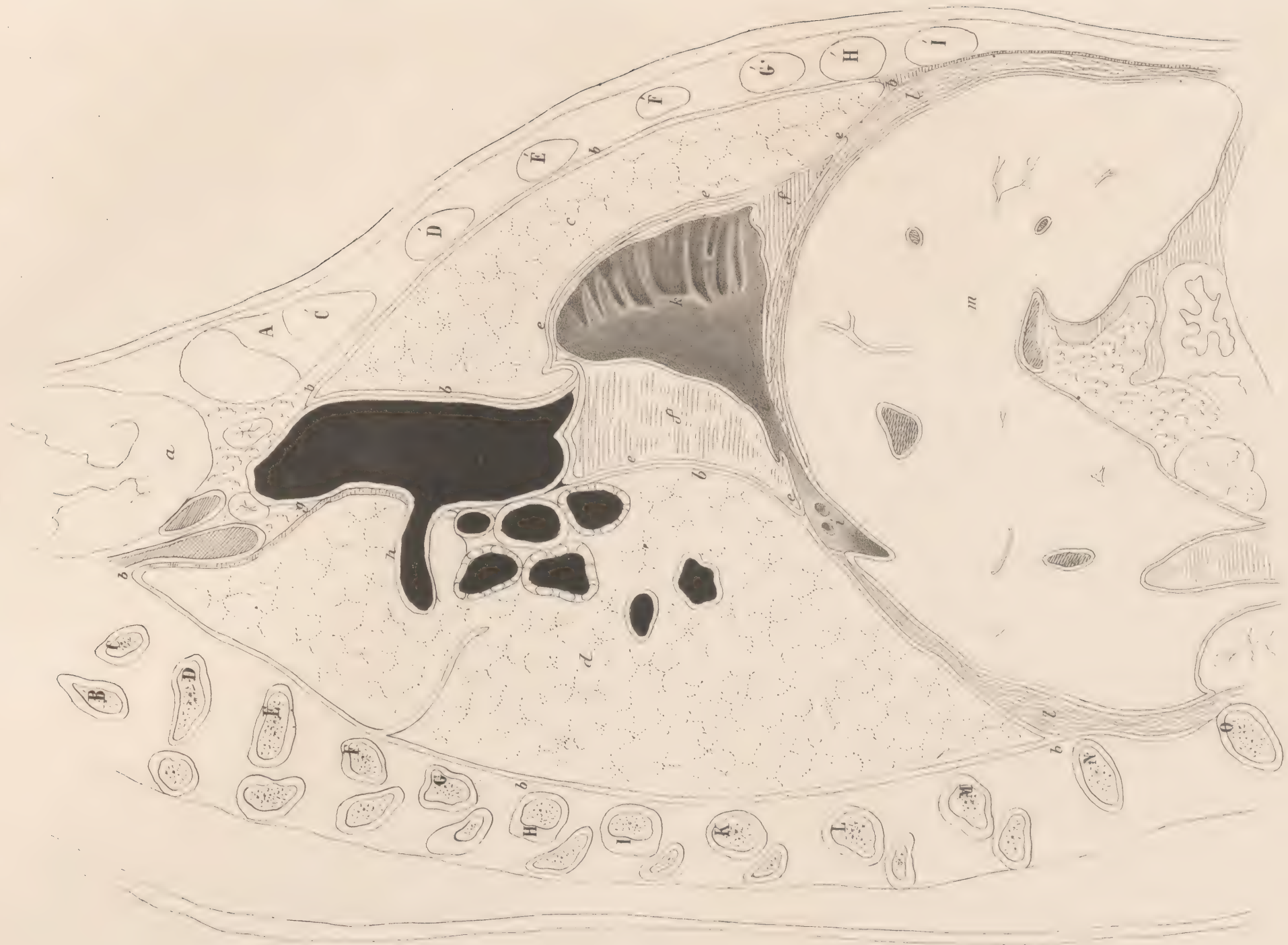

Fig. 2.



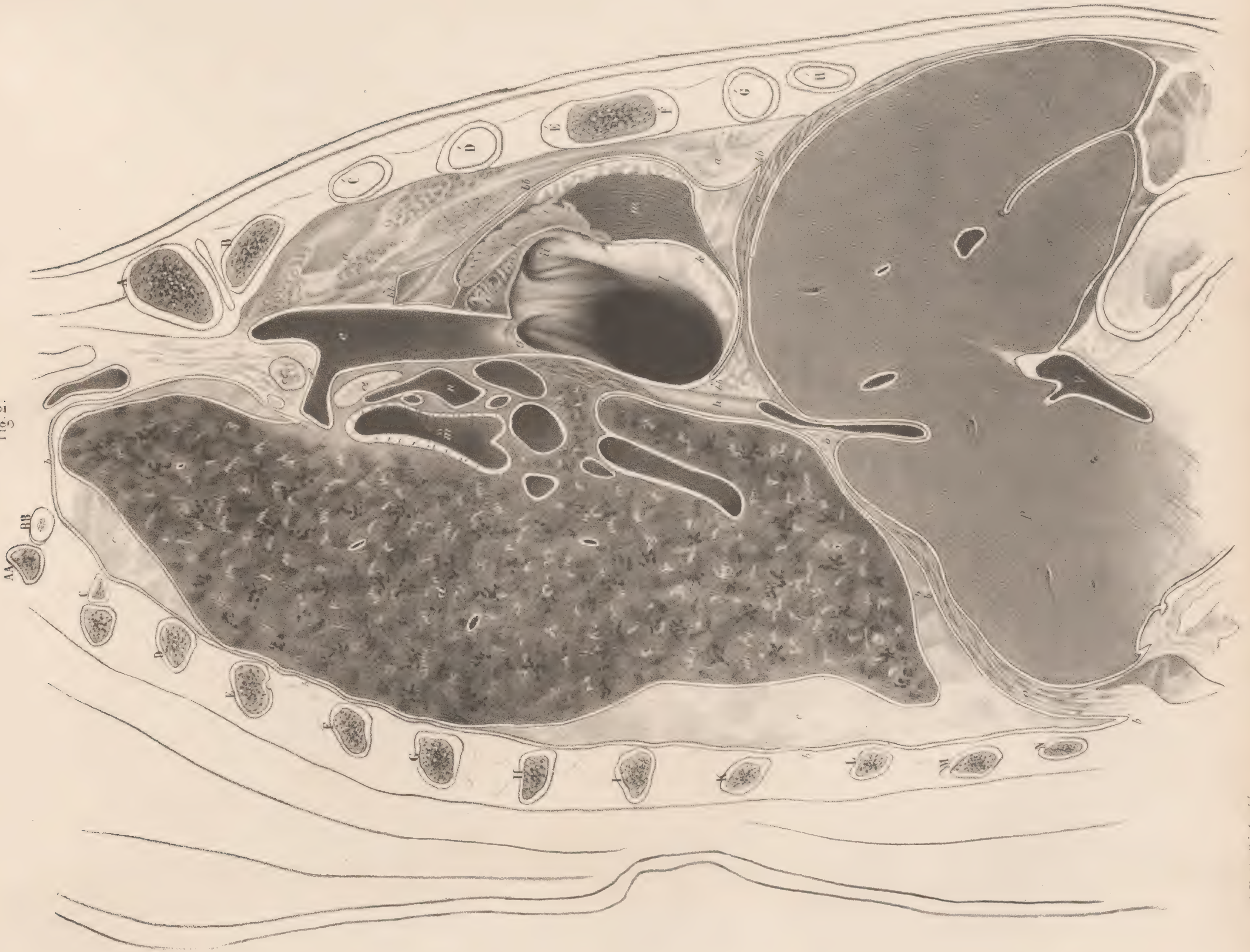

Fig. 1.



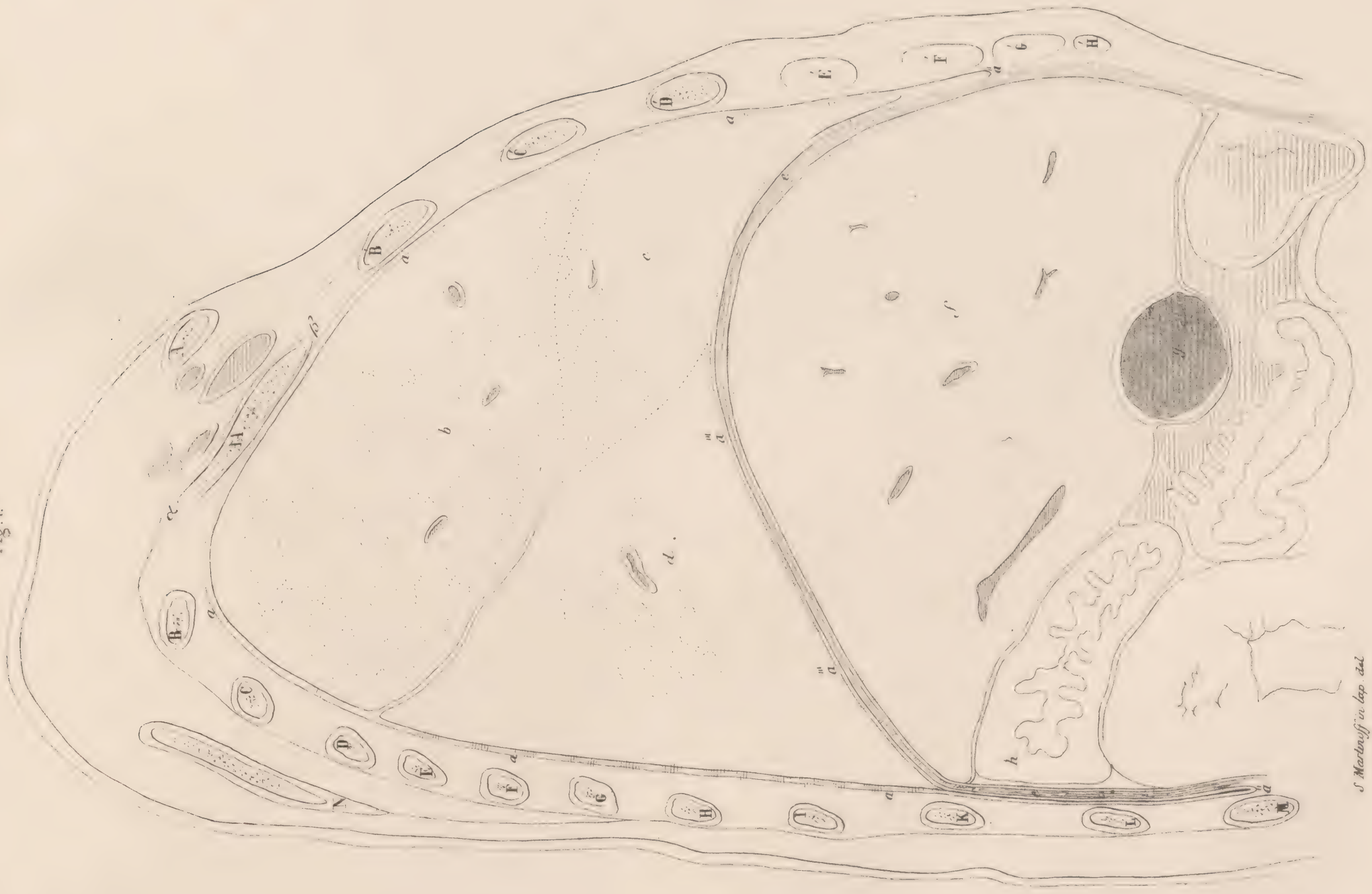

S. Mordukhai in deep. 1244.

Fig. 2.



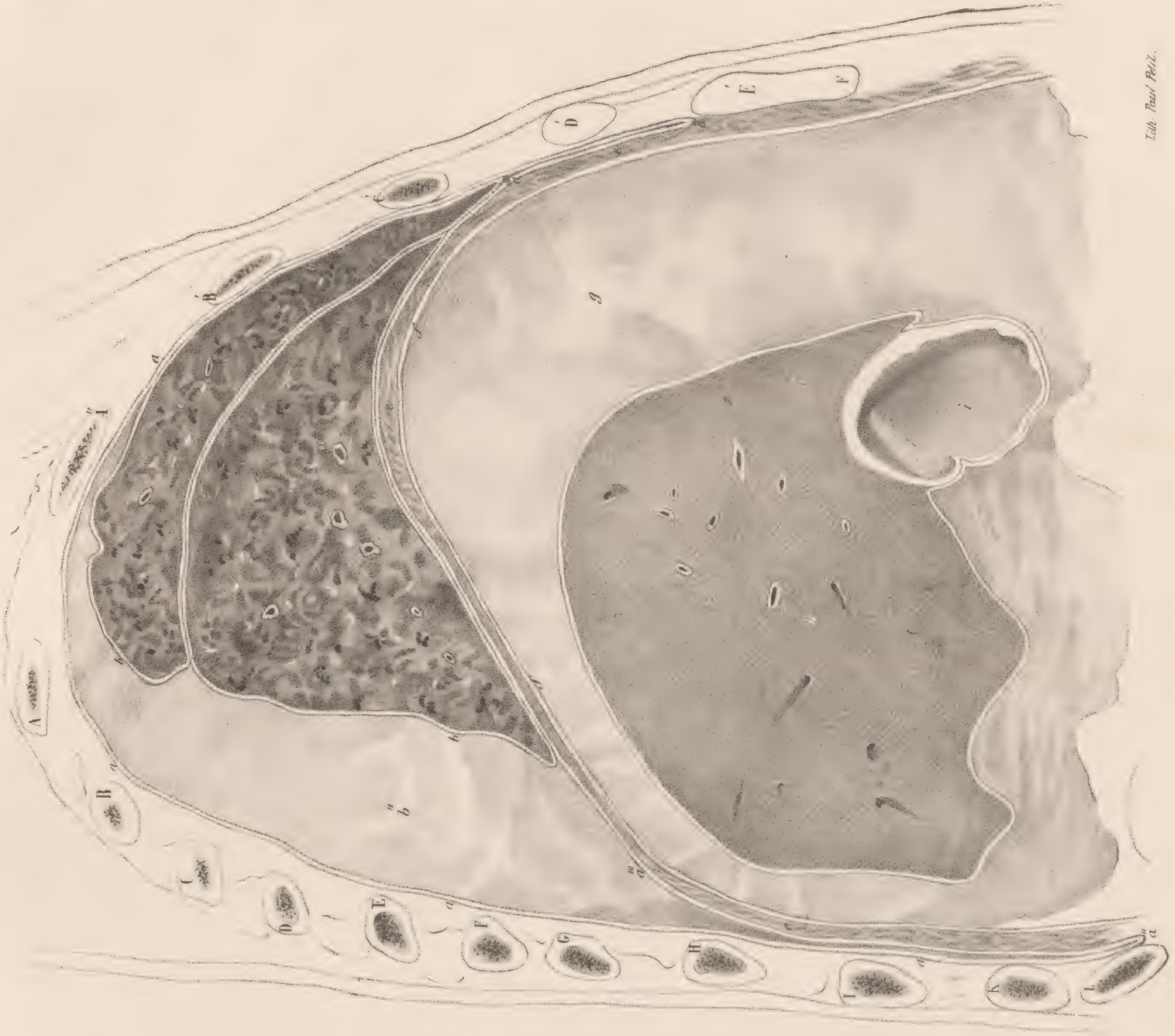

Lith. Paul. Petz.

Fig. 1.

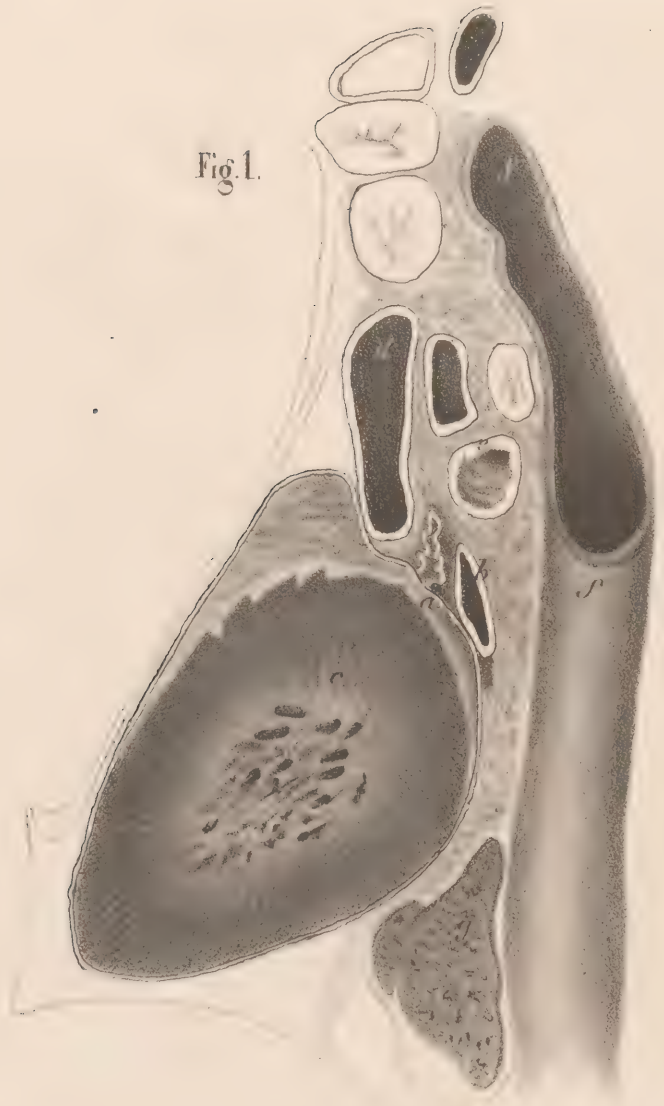

Fig. 1. A.



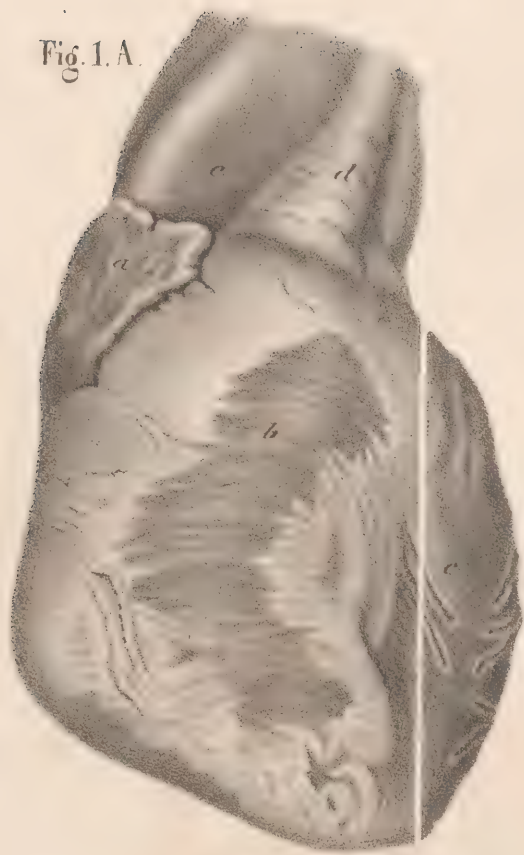

Fasc. 2 A. TAB. 12.

*Sectio cordis per juncturam cartilaginum
costarum cum margine sinistro sterni, in
longitudinem ducta.*

Fig. 2. A.



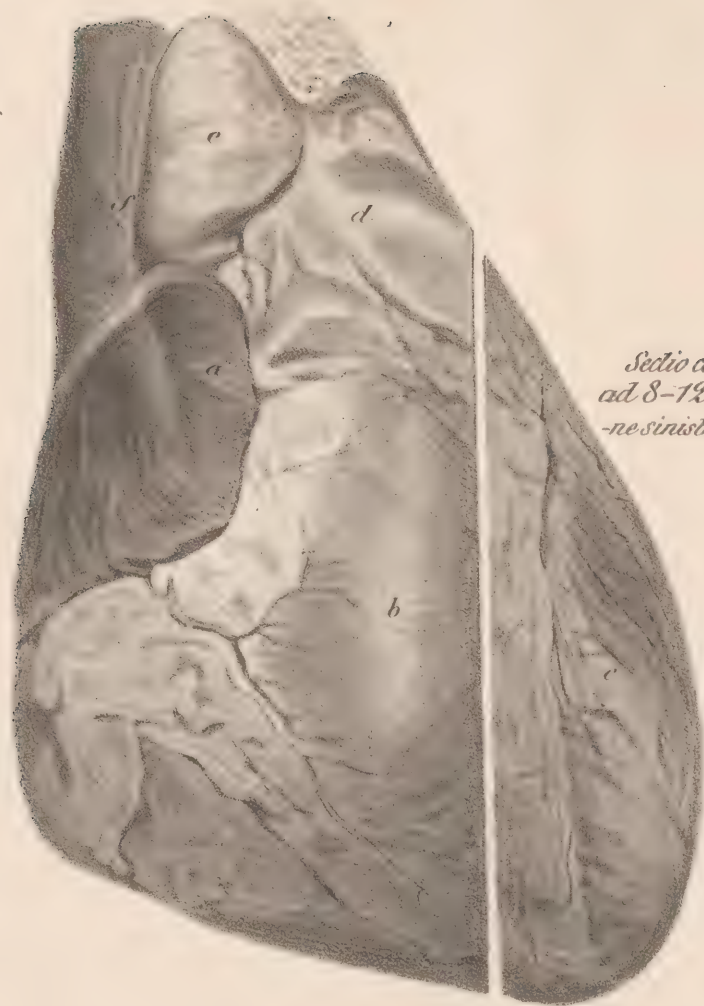

*Sectio cordis per cartilagine costarum
ad 3-12 lin. Per a junctura cum margi-
ne sinistro sterni in longitudinem ducta.*

Fig. 2.

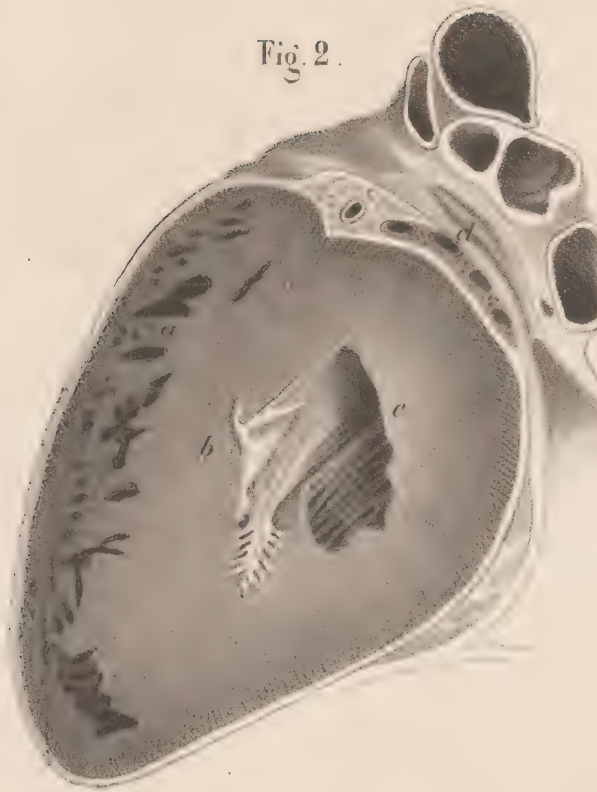

Fig. 4.



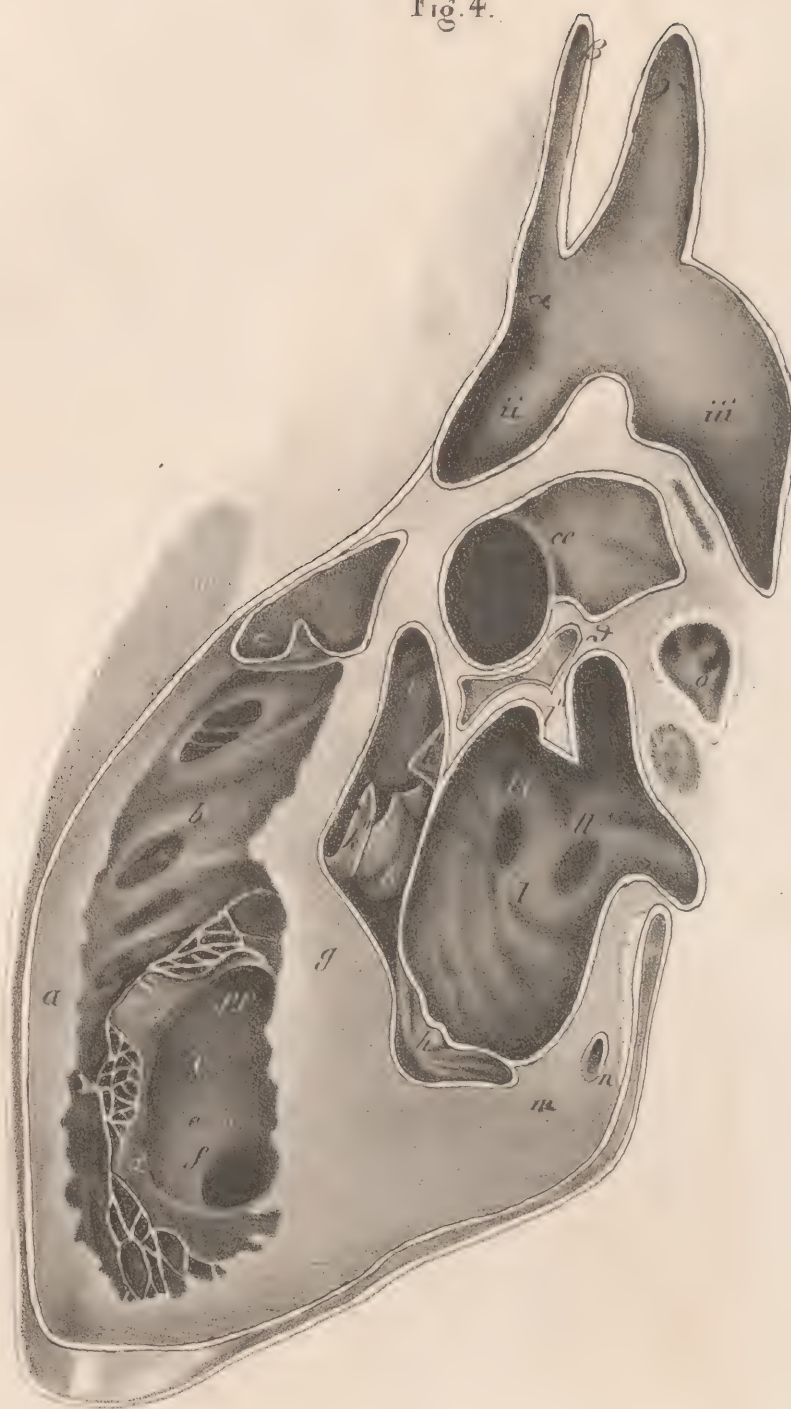

Fasc. 2 A. TAB. 12.

Fig. 4. A.



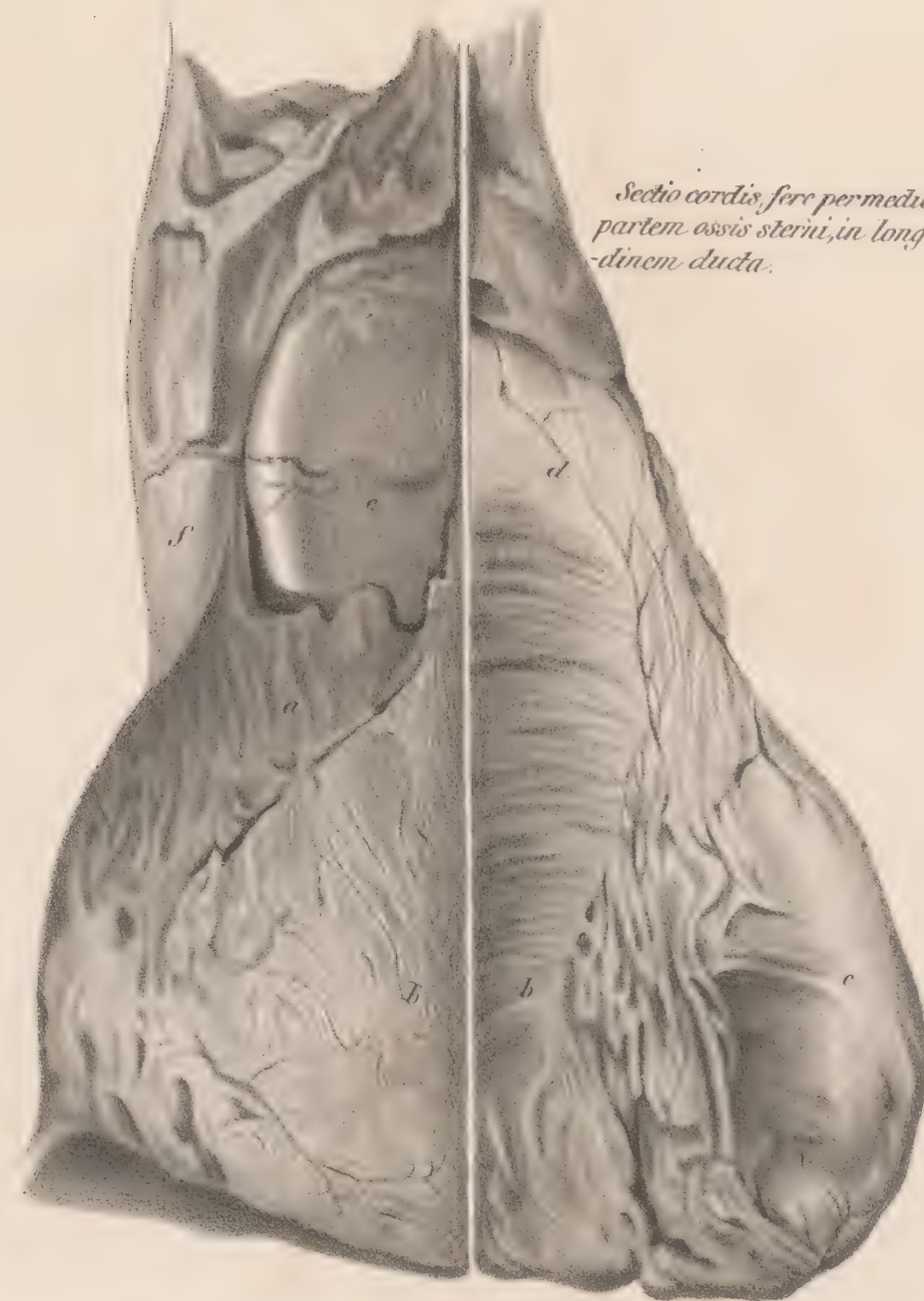

*Sectio cordis per mediam
partem ossis sterni, in longitu-
dinem ducta.*

Fig. 5. A.

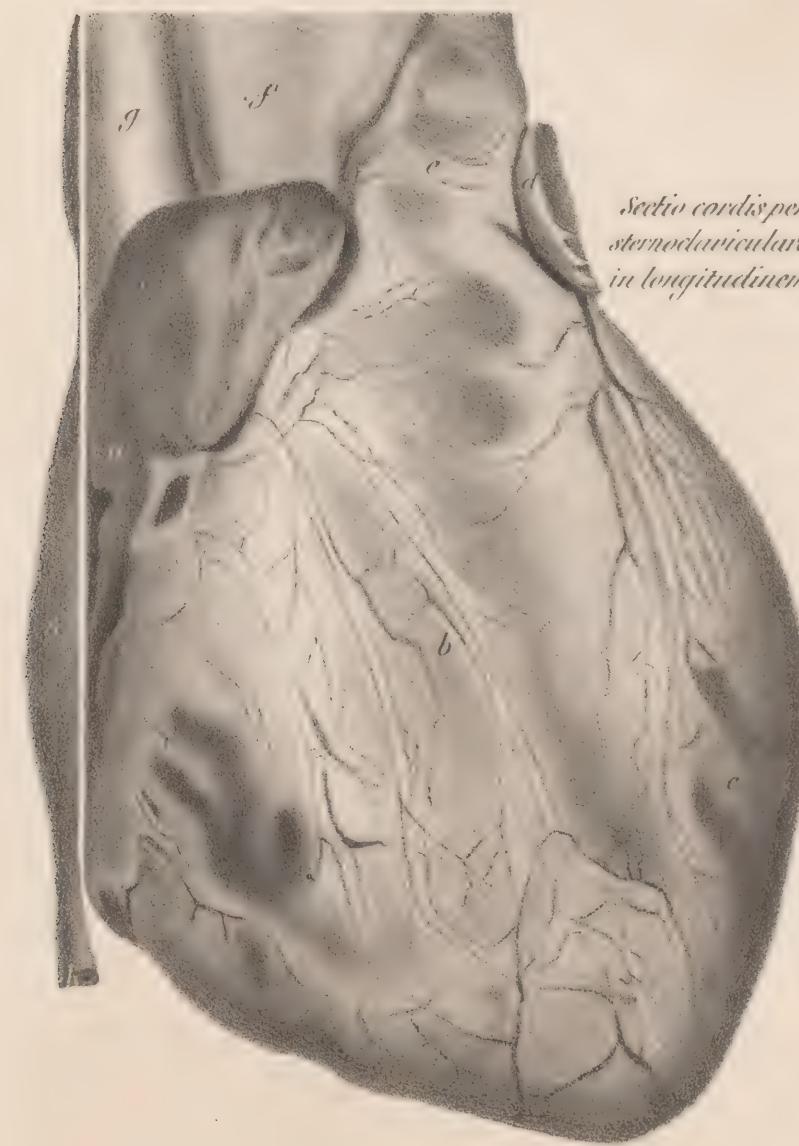

*Sectio cordis per articulum
sternoclavicularem dextrum
in longitudinem ducta.*

Fig. 5.

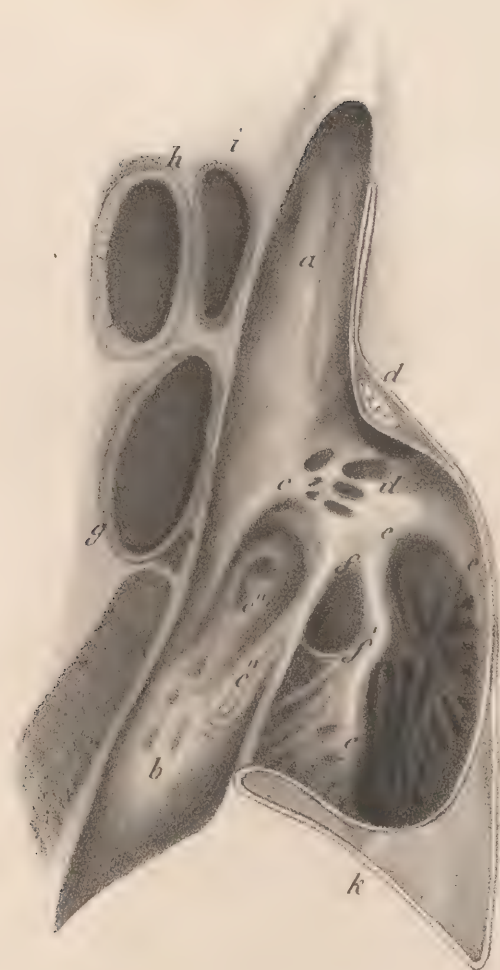

Fig. 5. A.



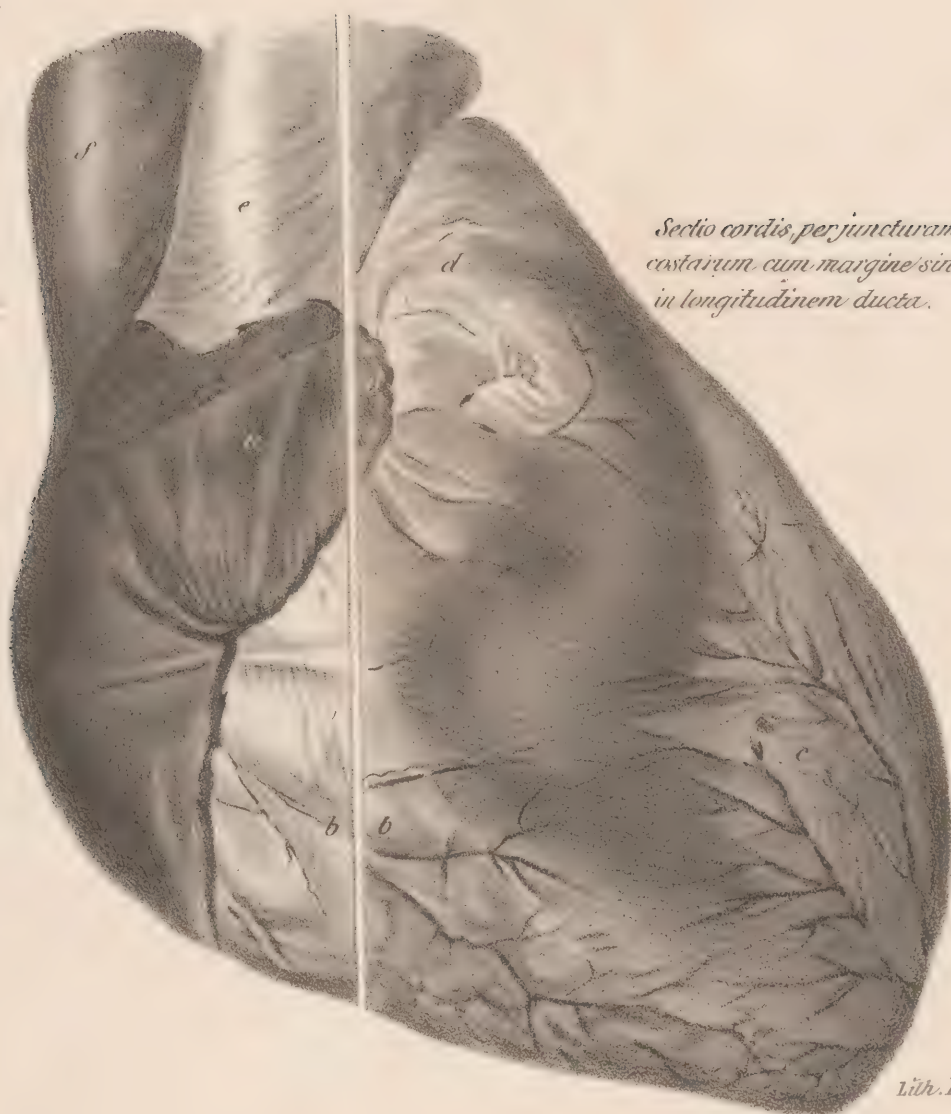

*Sectio cordis per juncturam cartilagium
costarum cum margine sinistro sterni
in longitudinem ducta.*

Fig. 5.



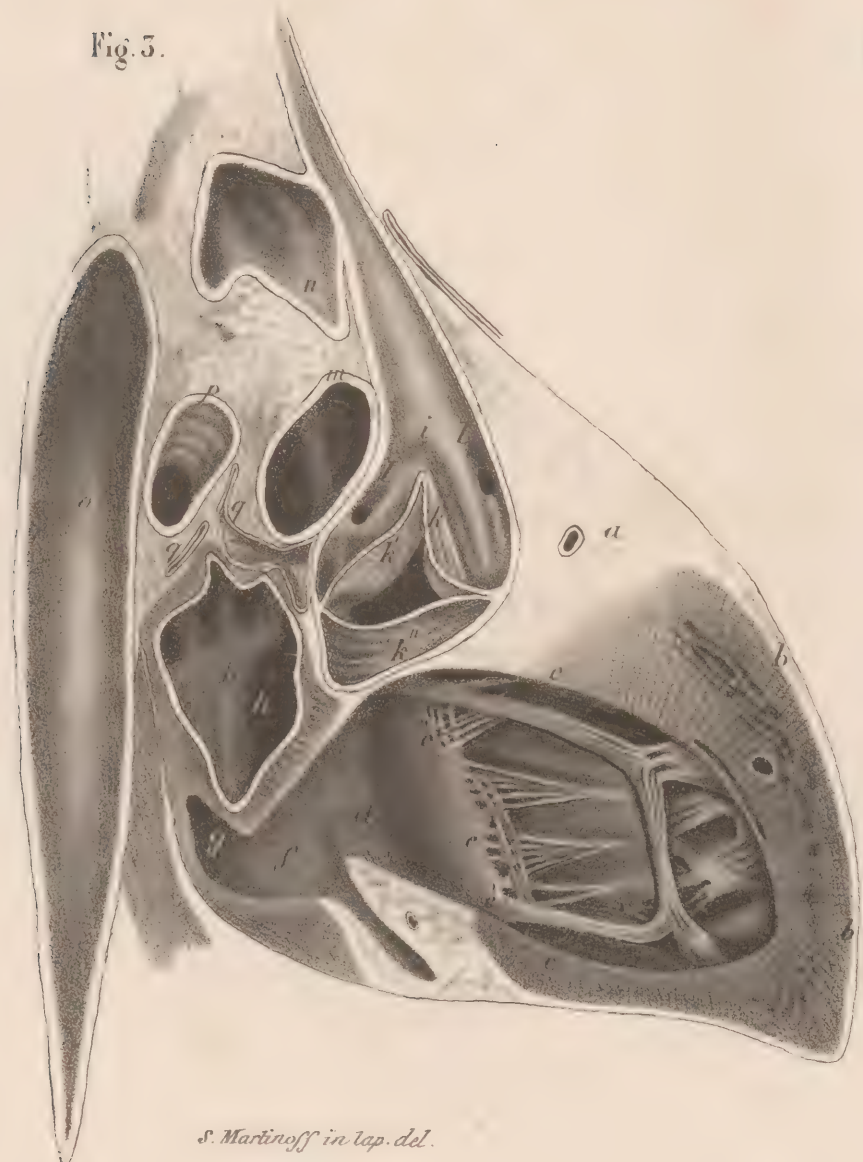

S. Martynoff in top. del.

Lith. Paul Reiz.

S. Martynoff in top. del.

Lith. Paul Reiz.

Fig. 1.



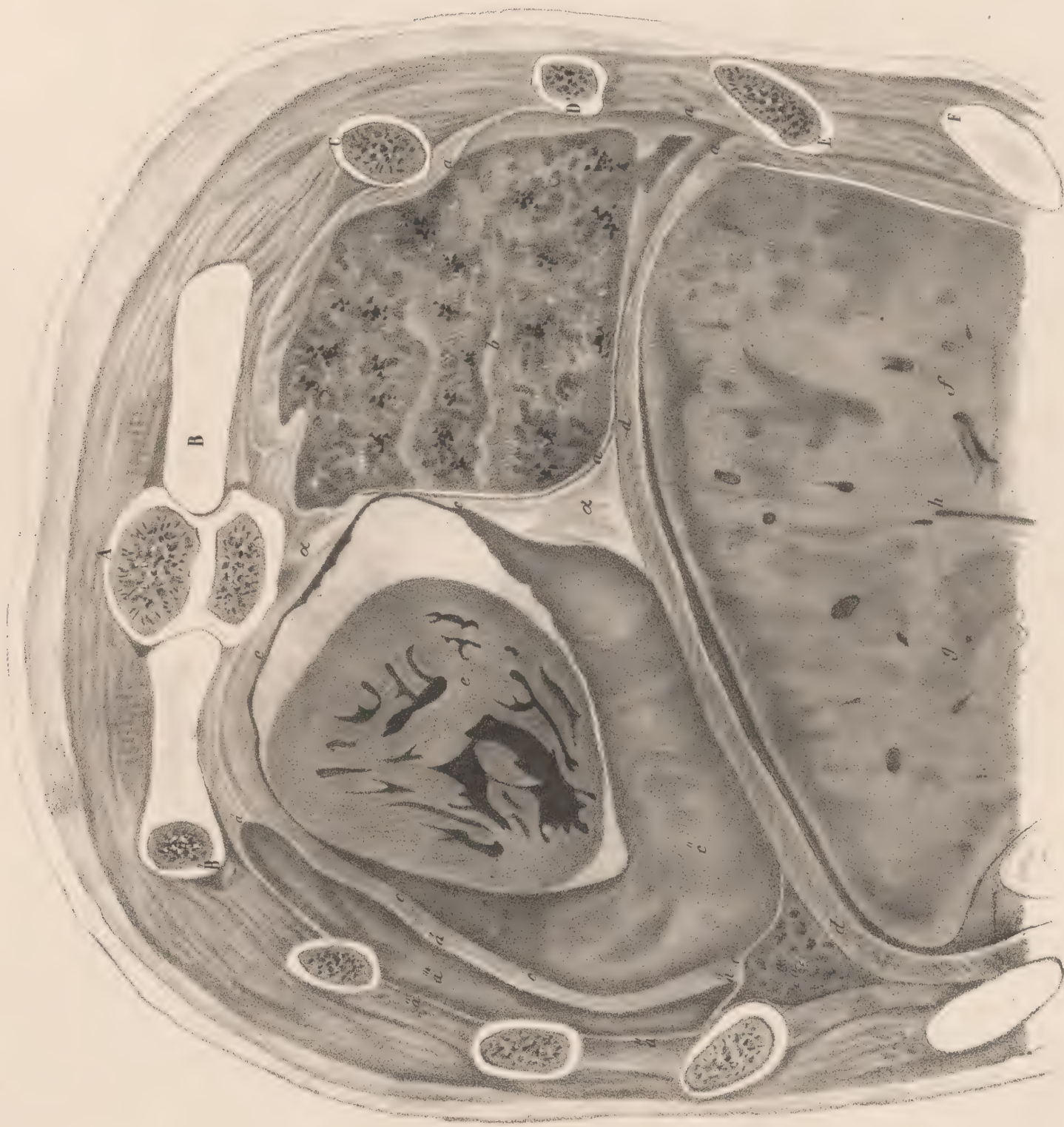

S. Martini in *lap. del.*

Fig. 2.



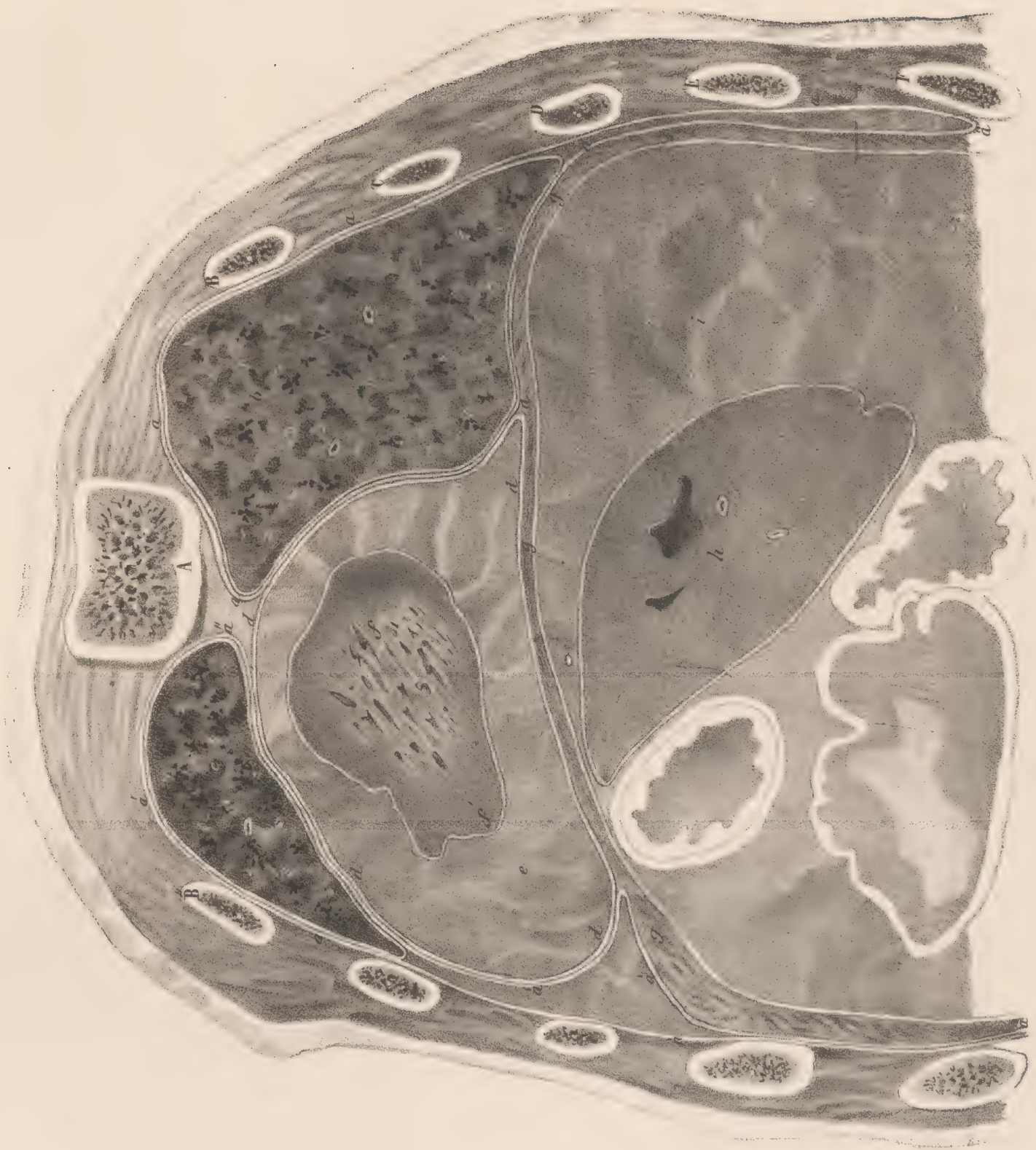

Lith. Paul Reub.

Fig. 2

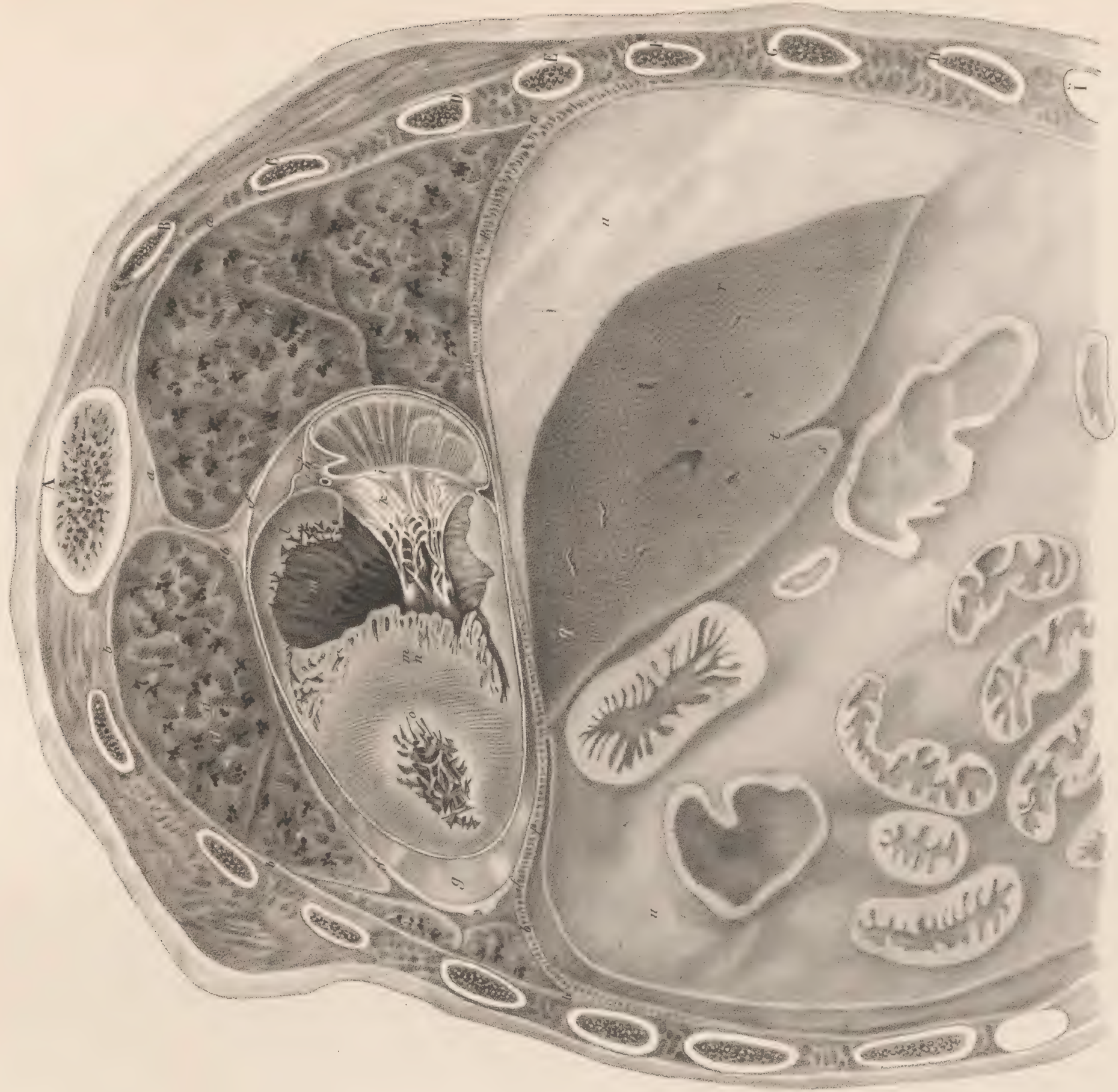

Fig. 1.

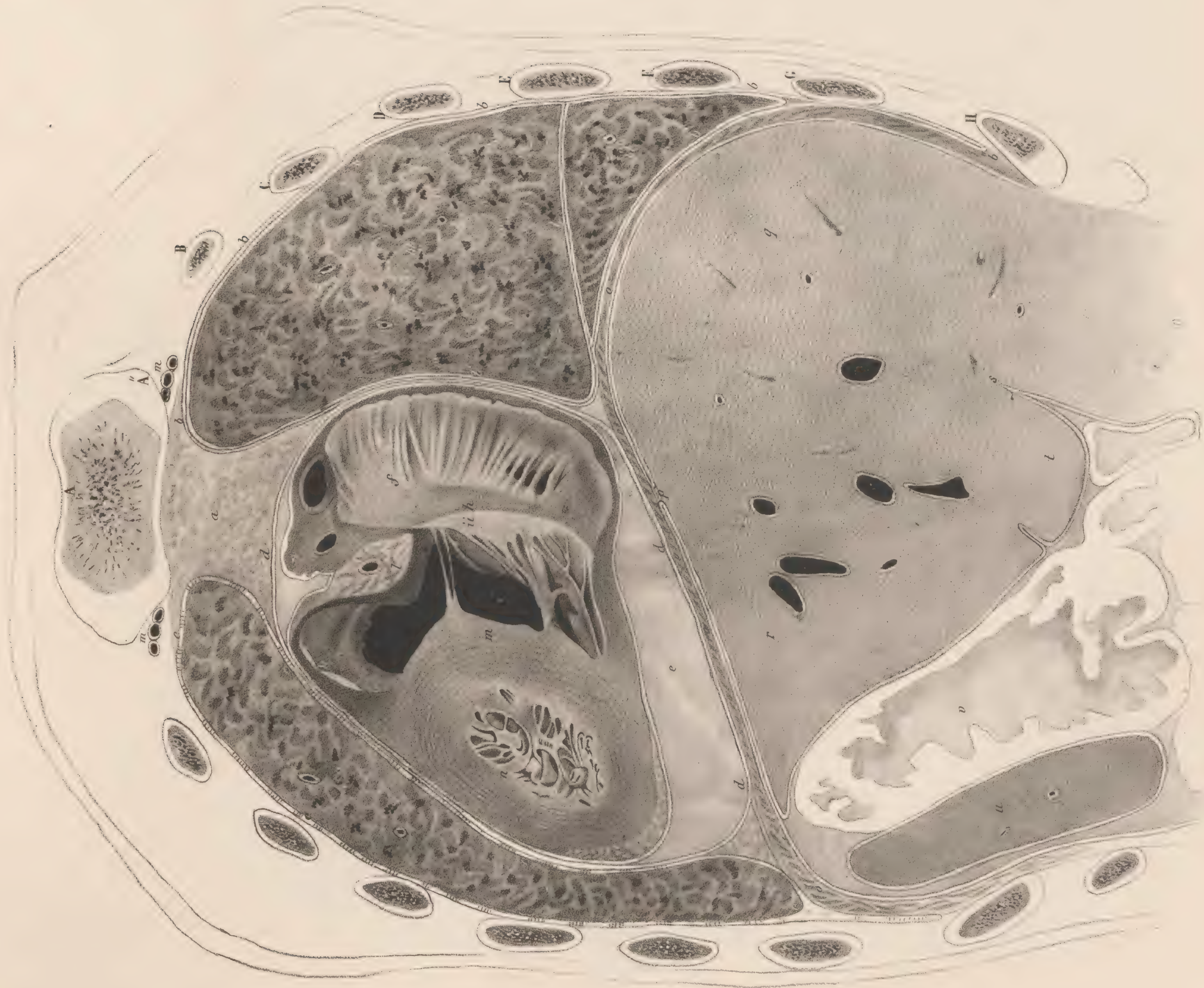

Fig. 1.



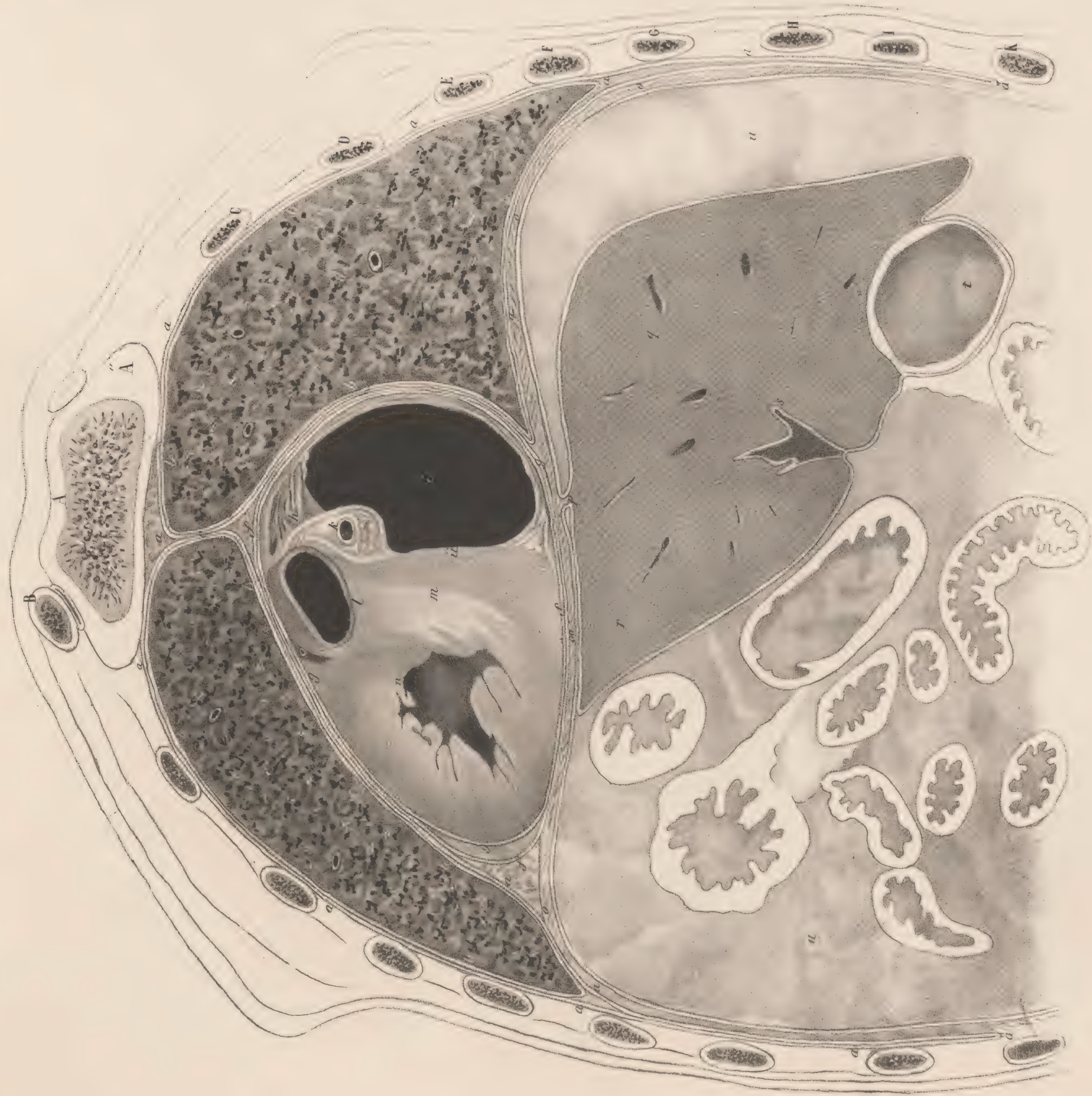

Fig. 2.

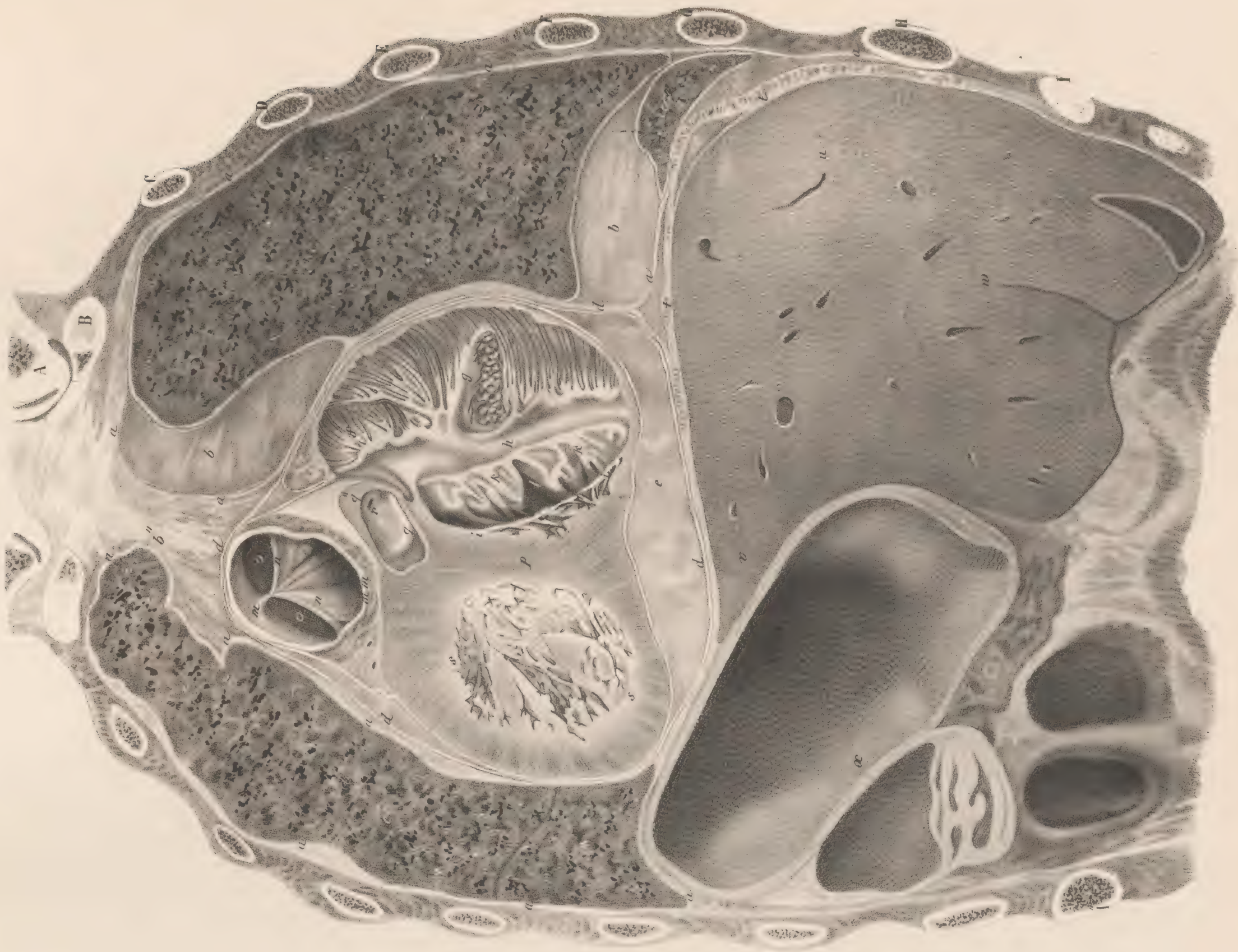

Fig. 1.



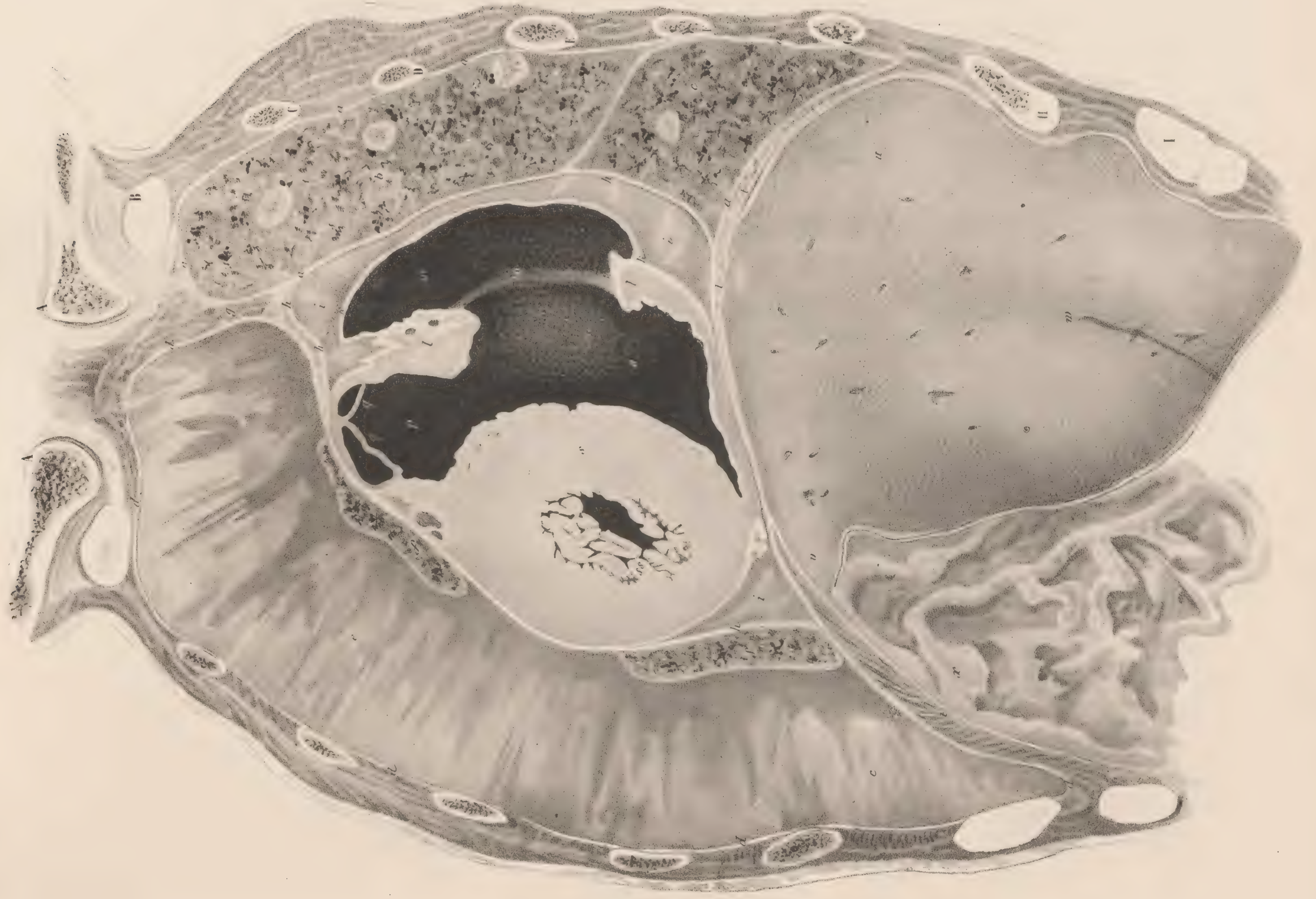

S. Mordvinoff in kop. del.

Fig. 2.



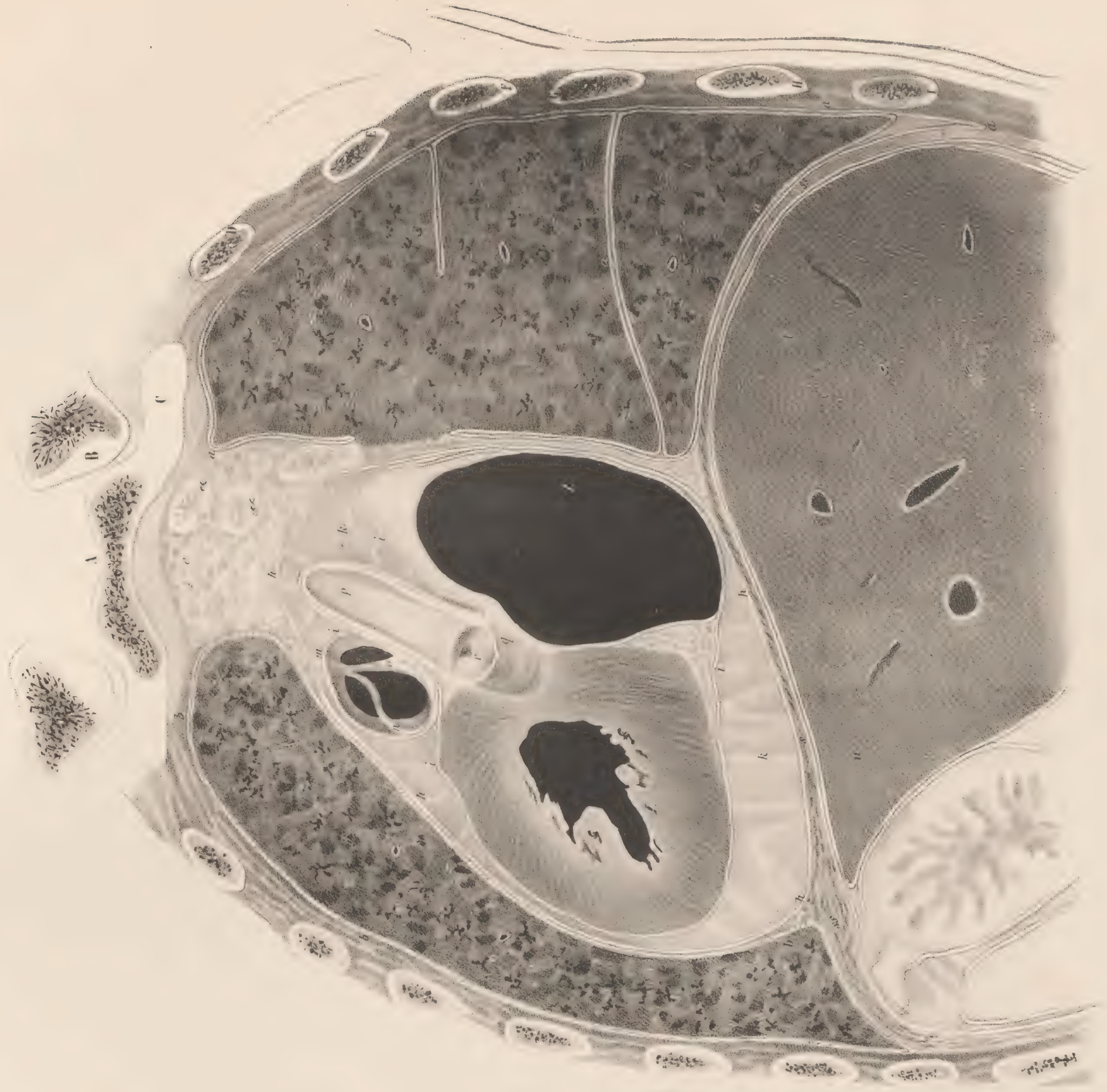

Lith. Paul Pütz.

Fig 1.

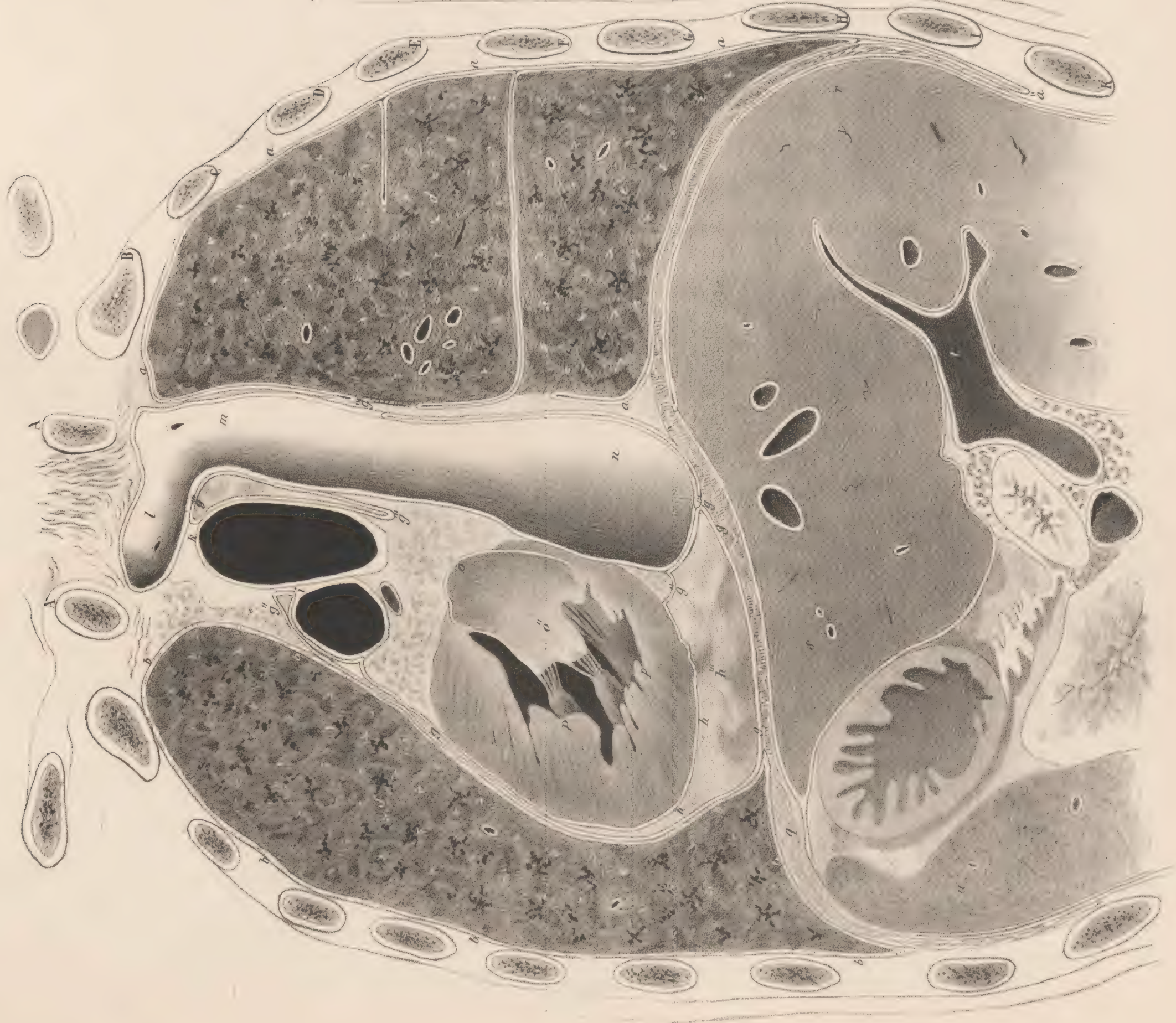

Fig. 2.



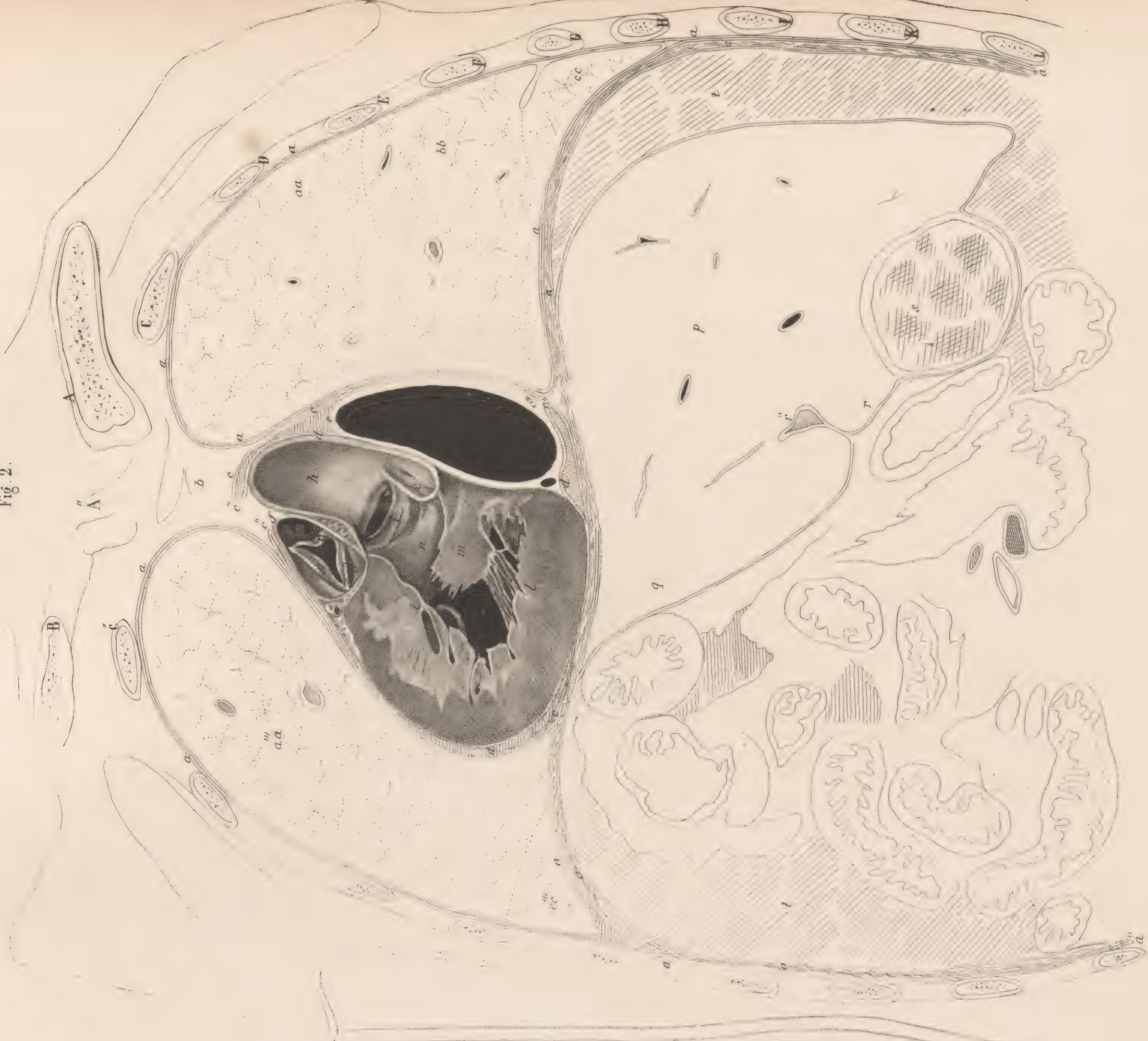

Fig. 1.



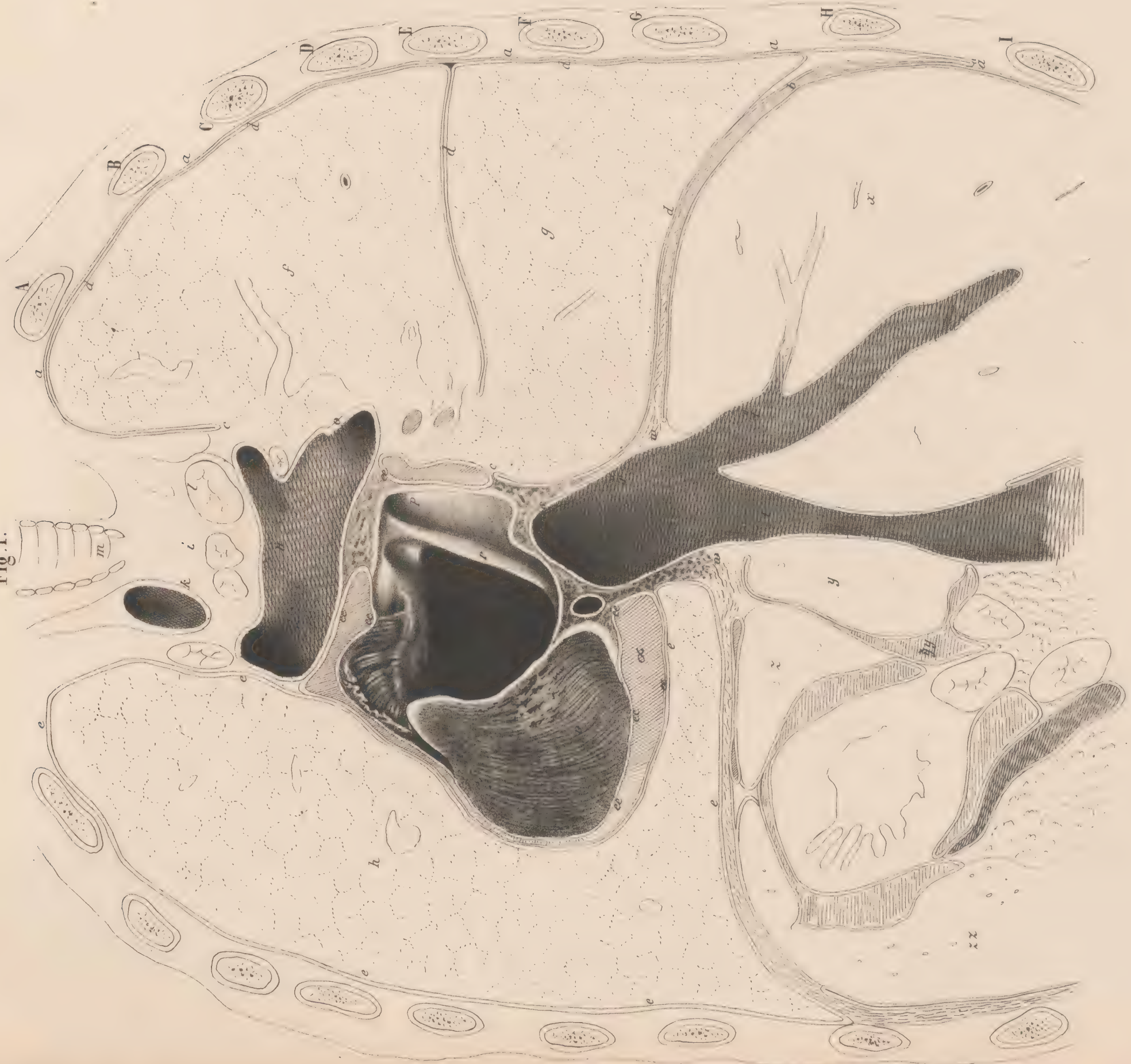

Fig. 2.



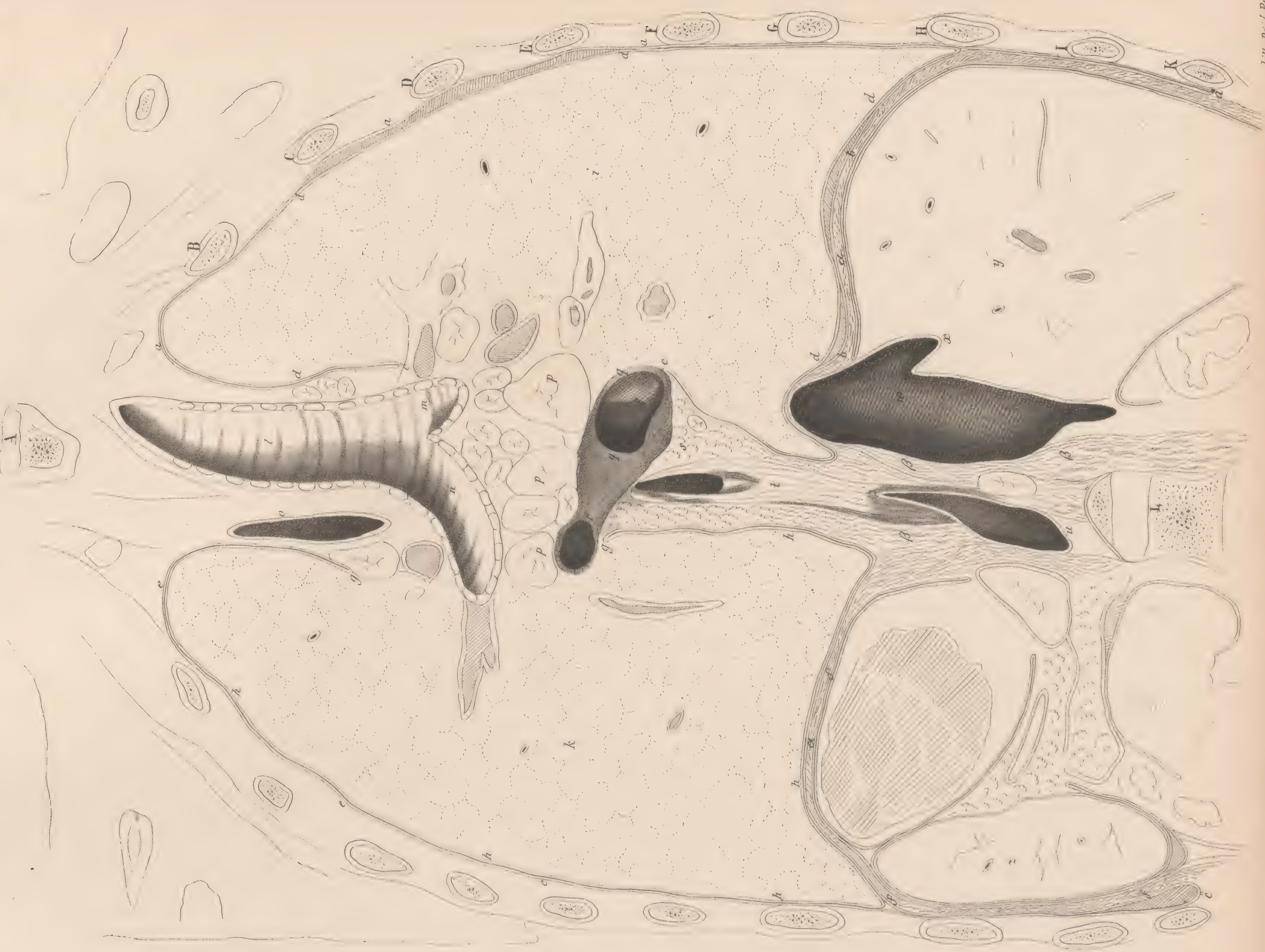

Fig. 2.

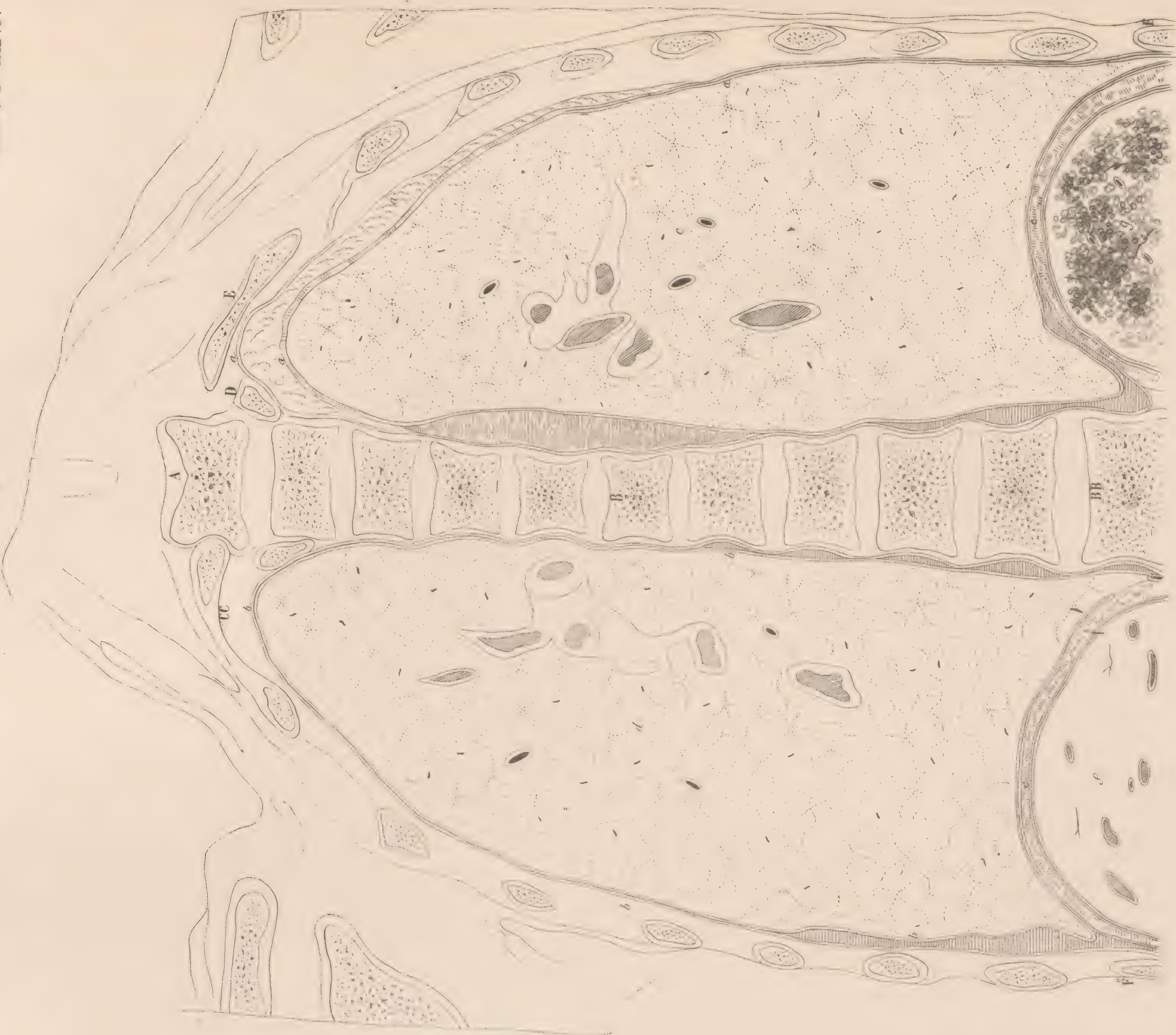

Fig. 1.



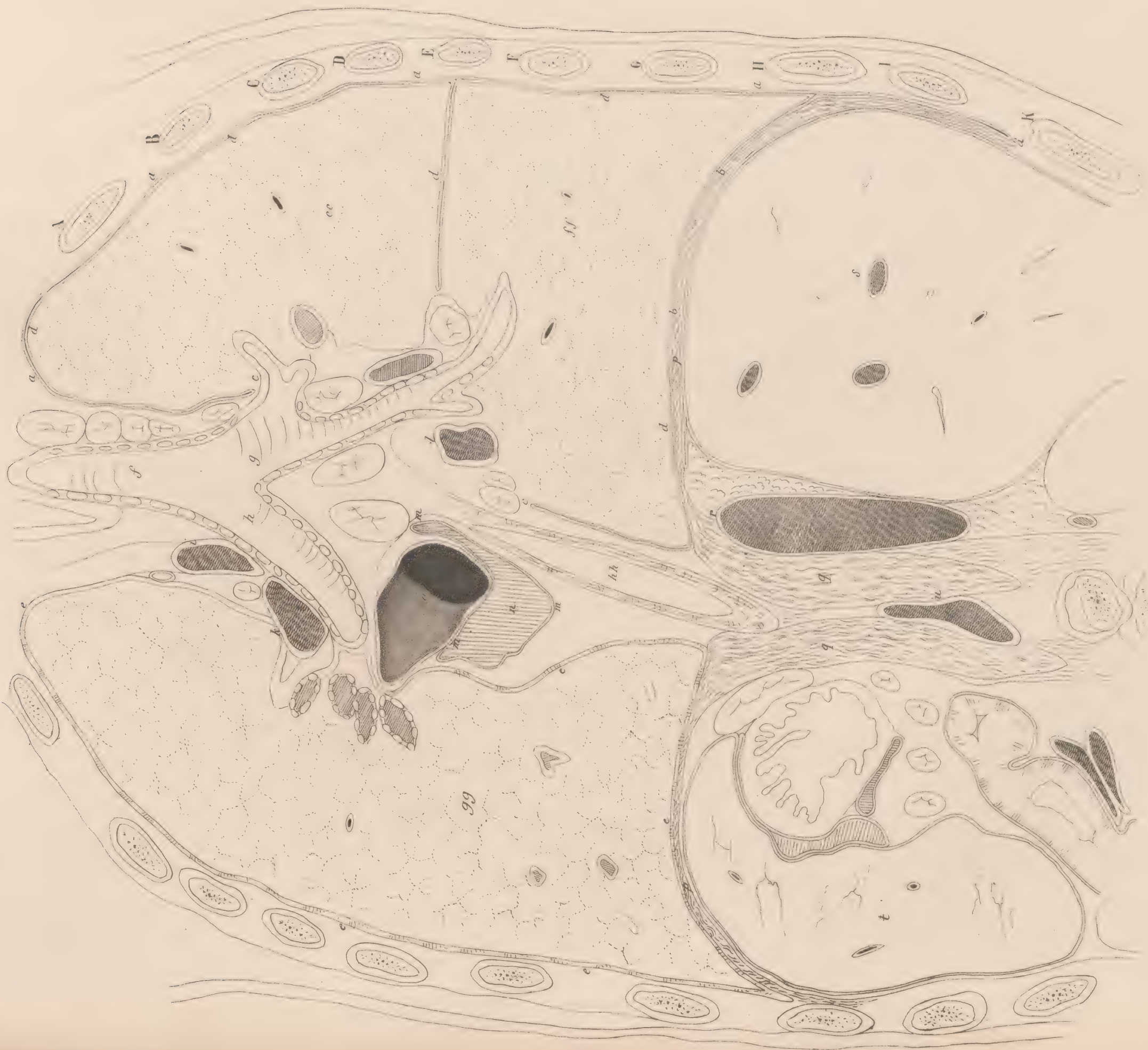

NATIONAL LIBRARY OF MEDICINE



NLM 02328998 2